Revista da Sociedade Brasileira de Medicina Tropical

Journal of the Brazilian Society of Tropical Medicine Vol.:57 | (e00914-2024) | 2024

doi https://doi.org/10.1590/0037-8682-0116-2023

Images in Infectious Diseases

A life-threatening complication of hydatid cyst: tension pneumothorax

Yener Aydin^[1], Mesut Ozgokce^[2] and Fatma Durmaz^[2]

Ataturk University, Medical Faculty, Department of Thoracic Surgery, Erzurum, Turkey.
Van Yuzuncu Yil University, Medical Faculty, Department of Radiology, Van, Turkey.

A 12-year-old boy was brought to the emergency department with chest pain, difficulty in breathing, rapid heart rate, cyanosis, and fainting. Chest radiography revealed a tension pneumothorax (**Figure 1**). Subsequently, a chest drain was inserted to relieve this into the left lung, followed by an emergency surgery. The surgeons performed left thoracotomy, cystotomy, and capitonnage of a large ruptured hydatid cyst in the upper lobe of the left lung. The patient was discharged without complications on the postoperative tenth day.

Hydatid cyst disease is a benign clinical condition that is easy to diagnose and treat in endemic areas¹. However, pulmonary hydatid cyst rupture can lead to life-threatening complications². Unlike other causes, tension pneumothorax due to a pulmonary hydatid cyst requires surgical and antiparasitic treatment to prevent recurrence, unlike other causes³. In such cases, tension pneumothorax should be controlled, and hydatid cysts should be treated surgically as soon as possible. Pulmonary hydatid cysts should be considered as a rare cause of tension pneumothorax.

REFERENCES

- Aydin Y, Ulas AB, Ince I, Korkut E, Ogul H, Eren S, et al. Large Case Series Analysis of Cystic Echinococcosis. Indian J Surg. 2021;83(Suppl 4):S897-S906. Available from: https://doi.org/10.1007/s12262-021-03061-0.
- Aydin Y, Ulas AB, Ahmed AG, Eroglu A. Pulmonary Hydatid Cyst in Children and Adults: Diagnosis and Management. Eurasian J Med. 2022;54(Suppl1):133-40.
- 3. Rezaei R, Sadidi H, Taqanaki PB. Tension pneumothorax caused by the ruptured hydatid cyst of the lung. Clin Case Rep. 2023;11(7):e07542.

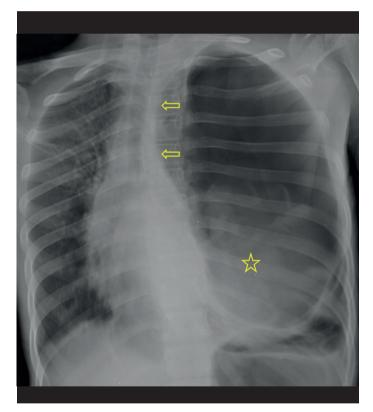

FIGURE 1: Chest radiograph showing a tension pneumothorax on the left, mediastinal shift to the right (arrows), and a ruptured hydatid cyst (asterisk).

Tr. Yener Aydin. e-mail: dryeneraydin@hotmail.com

Authors' contribution: YA: Conception and design of the study, Acquisition of data, Drafting the article, Final approval of the version to be submitted; MO: Conception and design of the study, Analysis and interpretation of data; FD: Conception and design of the study, Analysis and interpretation of data.

Conflict of Interest: The authors declare that there is no conflict of interest.

Financial Support: The authors declare that the article content was composed in the absence of any commercial or financial relationships that could be construed as a potential conflict of interest. The authors declared no conflicts of interest with respect to the authorship and/or publication of this article.

Received 5 April 2024 - Accepted 12 April 2024



www.scielo.br/rsbmt I www.rsbmt.org.br

