## Acute parkinsonism and bilateral basal ganglia lesions

Parkinsonismo agudo e lesão bilateral nos núcleos da base

Rodrigo Alencar e SILVA<sup>1</sup>, Thadeu Alexandre Paulino DE SOUSA<sup>2</sup>, Clécio GODEIRO-JUNIOR<sup>1</sup>

A 58-year-old man with arterial hypertension and poorly controlled type 2 diabetes using glyburide/metformin presented a history of sudden slurred speech and gait disturbance eight days before clinical evaluation. Neurological examination disclosed dysarthria, postural instability and bradykinesia. Laboratory investigations demonstrated low glucose (24 mg/dL), elevated urea nitrogen (168 mg/dL) and creatinine (8 mg/dL) levels. Cranial computerized tomography revealed lentiform "fork sign" (Figures 1A and 1C).

Acute bilateral basal ganglia lesions syndrome is a rare complication of uremia, occurring typically in diabetic patients and characterized by acute parkinsonism and/or involuntary movements<sup>1</sup>. The pathogenesis is unclear and potential causes include metabolic acidosis<sup>1,2,3</sup>, uremic toxins<sup>1,3</sup>, hemodynamic changes (hypotension/heart failure)<sup>3</sup> and diabetes<sup>1</sup>. In the case reported, hypoglycemia may be implicated as a triggering factor. The patient's symptoms improved after hemodialysis.

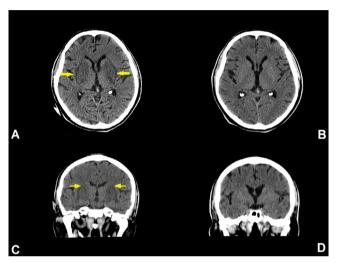

Figure 1. Axial and coronal cranial computerized tomography (A/C) — decreased density in bilateral lentiform nuclei surrounded by a more hypodense rim delineating them — fork-like structure. Cranial computerized tomography (B/D) — regression of lentiform nucleus lesions after three months.

## References

- Juryńczyk M, Rożniecki J, Zaleski K, Selmaj K. Hypoglicemia as a trigger for the syndrome of acute bilateral basal ganglia lesion in uremia. J Neurol Sci. 2010 Oct; 297(1-2):74-5. https://doi. org/10.1016/j.jns.2010.07.016
- Fabiani G, Teive HA, Munhoz RP. Lentiform fork sign and fluctuating, reversible parkinsonism in a patient with uremic encephalopathy.
- Mov Disord 2013 Jul; 28(8):1053. https://doi.org/10.1002/
- Moreira RF, Barsottini OG, Pedroso JL. Lentiform "fork sign" and parkinsonism after acute myocardial infarction and cardiac failure. Mov Disord Clin Pract 2017 Feb; 4(4):646. https://doi.org/10.1002/ mdc3.12482

<sup>1</sup>Universidade Federal do Rio Grande do Norte, Hospital Universitário Onofre Lopes, Unidade de Distúrbios do Movimento, Natal RN, Brazil.

<sup>2</sup>Hospital Monsenhor Walfredo Gurgel, Natal RN, Brazil.

Rodrigo Alencar e SILVA ( https://orcid.org/0000-0002-3311-0164; Thadeu Alexandre Paulino DE SOUSA ( https://orcid.org/0000-0001-9568-3411; Clécio GODEIRO-JUNIOR ( https://orcid.org/0000-0002-4312-1633

Correspondence: Rodrigo Alencar e Silva; E-mail: alencar-rodrigo@hotmail.com

Conflict of interest: There is no conflict of interest to declare.

Author's contribution: All authors contributed equally to the intellectual development, organization and writing of the manuscript and the critical review of the content.

Received on April 5, 2020; Received in its final form on June 13, 2020; Accepted on June 16, 2020.

