



## **Images in Infectious Diseases**

# **Insidious Headache: Brain Toxoplasma Abscess**

## Alptekin Tosun<sup>[1]</sup>, Merve Nur Tasdemir<sup>[1]</sup> and Emrah Sulun<sup>[1]</sup>

[1]. Giresun University, Faculty of Medicine, Department of Radiology, Giresun, Turkey.

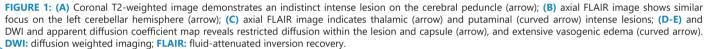

A 47-year-old man was admitted to the emergency department with headache, weight loss, and night sweats; "B symptoms" were investigated and confirmed by Western blot. Headache was considered a nonspecific symptom. On *magnetic resonance imaging (MRI)* in the thalamus, putamen, and cerebral peduncle, as well as the cerebral and cerebellar hemispheres, there were detected multiple cystic lesions. The majority of the lesions had central cystic components with thickened capsules. Restricted diffusion was noted in the lesion and capsule with extensive peripheral vasogenic edema on diffusion-weighted imaging (**Figure 1**). Magnetic resonance spectroscopy, that does not require the use of contrast material, revealed high choline and low N-acetyl aspartate metabolites coexisting with lactate and lipid peaks highlighted inflammatory conditions (**Figure 2**). The patient underwent surgical biopsy for diagnosis and therapeutic drainage.

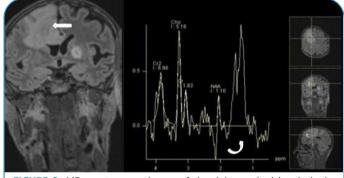

**FIGURE 2:** MR spectroscopy image of the right cerebral hemispheric lesion (arrow) exhibits increased choline/creatine and decreased NAA/creatine ratios by the existence of lipid-lactate peaks (curved arrow).

Corresponding author: Dr. Merve Nur Tasdemir. e-mail: mervetsdmr@gmail.com

Authors' contribution: In this study, all authors have contribution in conception, design, materials and data collection and literature review. MNT and ES wrote the manuscript. AT contribute supervising the course of the project. All authors' responsibility to approve the final version of the article before publication.

Conflict of Interest: The author declare that they have no conflict of interest.

Financial Support: No funding was received for this study.

Received 1 May 2022 | Accepted 5 July 2022



1

Histopathology findings are consistent with a nonspecific infection. Due to antitoxoplasma Immunoglobulin G positivity, the patient was treated with pyrimethamine 50 mg once a day and sulfadiazine 500 mg four times a day for six weeks. In the posttreatment control MRI, the size, number, and morphology of the lesions decreased, and the diagnosis was made retrospectively.

Toxoplasmosis is an opportunistic central nervous system infection<sup>1</sup>. The most common symptoms with cerebral toxoplasmosis are headaches, and fever<sup>2,3</sup>.

In our experience with this disease, insidious headaches with abnormal foci are present and presumably expound to an abscess. Although a brain abscess is not specific in the disease course, it is an important diagnostic consideration. Abnormal brain foci should be evaluated using advanced MRI techniques.

### ACKNOWLEDGMENTS

We offer our deepest thanks to the institutions that provided technical support for the development and implementation of this study.

#### REFERENCES

- 1. Harrison WT, Hulette C. Cerebral toxoplasmosis: a case report with correlation of radiographic imaging, surgical pathology, and autopsy findings. Acad Forensic Pathol. 2017;7(3):494-501.
- Vidal JE. HIV-related cerebral toxoplasmosis revisited: current concepts and controversies of an old disease. J Int Assoc Provid AIDS Care. 2019;18:2325958219867315.
- Porter SB, Sande MA. Toxoplasmose do sistema nervoso central na síndrome da imunodeficiência adquirida. N Engl J Med. 1992; 327(23):1643-1648.

