einstein Official Publication of the Instituto Israelita de Ensino e Pesquisa Albert Einstein

ISSN: 1679-4508 | e-ISSN: 2317-6385

LEARNING BY IMAGES

Mid-ventricular obstruction in a patient with hypertrophic cardiomyopathy

Kevin Rafael De Paula Morales¹, Cristhian Vicente Espinoza Romero¹, Williams Roberto Lata Guacho¹, David Alejandro Salazar Jaya¹, Eduardo Kaiser Ururahy Nunes Fonseca¹

¹ Instituto do Coração, Hospital das Clínicas, Faculdade de Medicina, Universidade de São Paulo, São Paulo, SP, Brazil.

DOI: 10.31744/einstein journal/2022Al6672

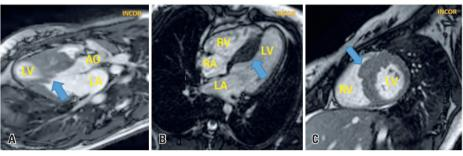

LV: left ventricle; AO: aorta; LA: left atrium; RV: right ventricle; RA: right atrium

Figure 1. Steady-state free precession sequence cardiovascular magnetic resonance in systole and diastole.

(A) Longitudinal plan of three chambers in systole, showing asymmetrical myocardial hypertrophy, with septal predominance and systolic anterior movement of the anteroseptal mitral valve muscle (arrow); (B) Coronal plan of four chambers, with septal hypertrophy (arrow); (C) Middle segment axial plan, which showed septal hypertrophy (arrow)

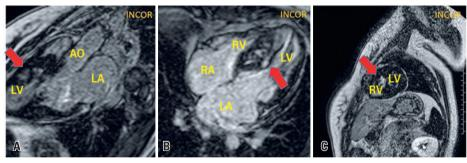

AO: aorta; LA: left atrium; LV: left ventricle; RV: right ventricle; RA: right atrium.

Figure 2. Tissue characterization by late enhancement sequence. (A) Longitudinal plan of three layers showing heterogeneous ischemic fibrosis in the middle segment of the septum (arrow); (B) Coronal plan of four chambers, showing hypertrophy and non-transmural fibrosis in the septum (arrow); (C) Axial plan of the middle segment, with septal myocardial fibrosis (arrow)

An 18-year-old female patient with hypertrophic cardiomyopathy previously asymptomatic, diagnosed in family screening, who presented progressive dyspnea even upon mild exertion two months before. She was submitted to cardiac magnetic resonance (Figures 1 and 2), which showed asymmetrical myocardial hypertrophy with mid-ventricular septal predominance. The most common form of obstruction of the left ventricle outflow tract in hypertrophic cardiomyopathy is subaortic obstruction,⁽¹⁾ which generally results from left ventricle outflow tract narrowing by septal hypertrophy and systolic anterior motion of the mitral valve anterior cuspid.⁽²⁾

How to cite this article:

De Paula Morales KR, Espinoza Romero CV, Lata Guacho WR, Salazar Jaya DA, Fonseca EK. Mid-ventricular obstruction in a patient with hypertrophic cardiomyopathy. einstein (São Paulo). 2022;20:eAl6672.

Corresponding author:

Kevin Rafael De Paula Morales Avenida Dr. Enéas Carvalho de Aguiar, 44 - Cerqueira César Zip code: 05403-900 – São Paulo, SP, Brazil Phone: (55 11) 99157-2533

Phone: (55 11) 99157-2533 E-mail: kevin.paula@hc.fm.usp.br

Received on:

Apr 18, 2021

Accepted on:

Aug 20, 2021

Copyright 2022

(cc) BY

This content is licensed under a Creative Commons Attribution 4.0 International License. Another more rare obstructive mechanism is that resulting from impedance to flow in the middle of the left ventricular cavity, called mid-ventricular obstruction, a distinct phenotype of hypertrophic cardiomyopathy, occurring in approximately 10% of patients.⁽³⁾ It is essentially caused by two mechanisms: the impact of the hypertrophied septum in the left ventricle free wall, generally with interposition of the hypertrophied papillary muscle,⁽³⁾ and anomalous insertion of the hypertrophied anterolateral papillary muscle directly in an anterior elongated mitral leaflet.⁽⁴⁾

The diagnosis of mid-ventricular obstruction is considered when there is a mid-ventricular gradient estimated at 30mmHg. Obliteration is caused by marked septal hypertrophy, resulting in contact with the hypercontractile left ventricle free wall, and not by systolic anterior motion of the mitral valve anterior leaflet. (5)

Patients with mid-ventricular obstruction tend to present many symptoms - dyspnea is the most common, and have increased risk of progressive heart failure and death (sudden death and arrhythmic events), according to studies in this population. (3,5,6) Moreover, the formation of apical aneurysms is more frequent in this subtype of hypertrophic cardiomyopathy. (5)

The initial treatment of this condition is usually conservative. The interventions are reserved for cases of persistent symptoms after initiating drug therapy.⁽⁷⁾

After assessing the images, discussing the case, and establishing the obstruction mechanism, she initiated on beta blocker, with appropriate initial response. It was decided to carry on drug therapy, with strict clinical follow-up, due to the risk of complications associated with the disease.

AUTHORS' INFORMATION

De Paula Morales KR: http://orcid.org/0000-0001-5849-5817 Espinoza Romero CV: http://orcid.org/0000-0003-0191-7358 Lata Guacho WR: http://orcid.org/0000-0001-6384-7725 Salazar Jaya DA: http://orcid.org/0000-0003-1426-9417 Fonseca EK: http://orcid.org/0000-0002-0233-0041

REFERENCES

- Rajiah P, Fulton NL, Bolen M. Magnetic resonance imaging of the papillary muscles of the left ventricle: normal anatomy, variants, and abnormalities. Insights Imaging. 2019;10(1):83. Review.
- Raut M, Maheshwari A, Swain B. Awareness of 'systolic anterior motion' in different conditions. Clin Med Insights Cardiol. 2018;12:1179546817751921.
- 3. Silbiger JJ. Abnormalities of the Mitral apparatus in hypertrophic cardiomyopathy: echocardiographic, pathophysiologic, and surgical insights. J Am Soc Echocardiogr. 2016;29(7):622-39. Review.
- Efthimiadis GK, Pagourelias ED, Parcharidou D, Gossios T, Kamperidis V, Theofilogiannakos EK, et al. Clinical characteristics and natural history of hypertrophic cardiomyopathy with midventricular obstruction. Circ J. 2013;77(9):2366-74.
- Minami Y, Kajimoto K, Terajima Y, Yashiro B, Okayama D, Haruki S, et al. Clinical implications of midventricular obstruction in patients with hypertrophic cardiomyopathy. J Am Coll Cardiol. 2011;57(23):2346-55.
- Shah A, Duncan K, Winson G, Chaudhry FA, Sherrid MV. Severe symptoms in mid and apical hypertrophic cardiomyopathy. Echocardiography. 2009; 26(8):922-33.
- Authors/Task Force members, Elliott PM, Anastasakis A, Borger MA, Borggrefe M, Cecchi F, Charron P, Hagege AA, Lafont A, Limongelli G, Mahrholdt H, McKenna WJ, Mogensen J, Nihoyannopoulos P, Nistri S, Pieper PG, Pieske B, Rapezzi C, Rutten FH, Tillmanns C, Watkins H. 2014 ESC Guidelines on diagnosis and management of hypertrophic cardiomyopathy: the Task Force for the Diagnosis and Management of Hypertrophic Cardiomyopathy of the European Society of Cardiology (ESC). Eur Heart J. 2014;35(39):2733-79.