## Delayed hemiparkinsonism after closed head injury

## Hemiparkinsonismo tardio após traumatismo craniano fechado

Monalisa da Silveira Dias<sup>1</sup>, Pedro Renato Brandão<sup>1,2</sup>, Talyta Grippe<sup>1,3</sup>, Cassio Jovem<sup>4,5</sup>, Marcelo Gomes<sup>6</sup>, Flávio Faria Pereira<sup>1</sup>

A 40-year-old man complained of insidiously-reduced right arm dexterity, which started three years previously. He had had a severe closed head injury 19 years before. At the examination, he presented with rigidity, akinesia, and dystonia uniquely over the right side. According to Crouzon and Justin-Besancon, the criteria for traumatic secondary parkinsonism are severe trauma, brain concussion, and a temporal relationship between the trauma and symptoms<sup>1</sup>. In this patient, presynaptic dopaminergic imaging corroborated nigrostriatal denervation induced, presumably, by a previous traumatic hemorrhage. As a result, neuroimaging (Figures 1 and 2) showed specific features that validated the diagnosis of parkinsonism secondary to a traumatic etiology<sup>2.3</sup>.

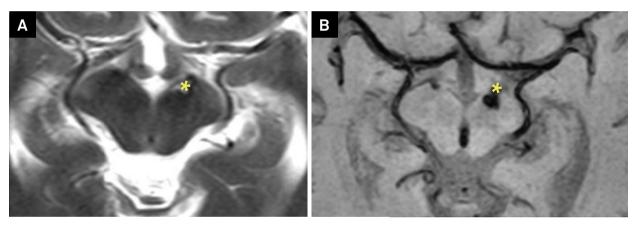

Figure 1. Magnetic resonance imaging, with T2 (A), and susceptibility weighted imaging (B), discloses, in detail, a focal lesion with hemosiderin deposits, over the left cerebral peduncle and substantia nigra.

<sup>1</sup>Hospital de Base do Distrito Federal, Unidade de Neurologia, Centro de Distúrbios do Movimento e Doença de Parkinson, Brasília DF, Brasil;

<sup>2</sup>Congresso Nacional, Câmara dos Deputados, Departamento Médico, Brasília DF, Brasil;

<sup>3</sup>Universidade de Brasília, Faculdade de Medicina, Programa de Pós Graduação, Brasília DF, Brasil;

<sup>4</sup>Clínica Villa Rica, Brasília DF, Brasil;

<sup>5</sup>Hospital de Base do Distrito Federal, Departamento de Radiologia, Brasília DF, Brasil;

<sup>6</sup>Núcleos Medicina Nuclear, Brasília DF, Brasil.

**Correspondence:** Talyta Cortez Grippe; Faculdade de Medicina da Universidade de Brasília; Campus Universitário Darcy Ribeiro, Asa Norte; 70904-970 Brasília DF, Brasíl; E-mail: talytagrippe@gmail.com

Conflict of interest: There is no conflict of interest to declare.

Received 18 November 2016; Received in final form 29 August 2017; Accepted 05 September 2017.

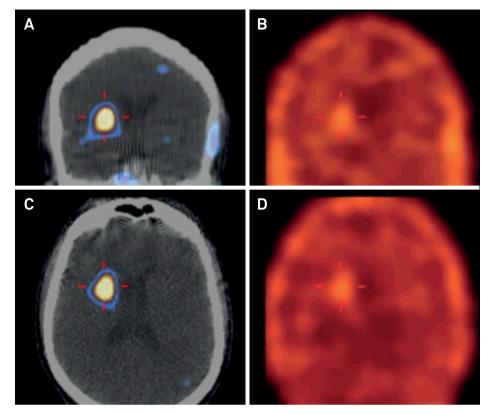

**Figure 2.** Scintigraphic imaging with single photon emission computed tomography shows normal <sup>99m</sup>Tc-TRODAT uptake in the right striatum, and absence of the radionuclide concentration on the left side.

3.

## References

- Crouzon O, Justin-Besancon L-E. Post-traumatic parkinsonism. Presse Med. 1929;37:1325-7. https://doi.org/10.1016/j.lpm.2017.01.018
- Loher TJ, Krauss JK. Dystonia associated with pontomesencephalic lesions. Mov Disord. 2009;24(2):157-67. https://doi.org/10.1002/mds.22196
- Krauss JK, Jankovic J. Head injury and posttraumatic movement disorders. Neurosurgery. 2002;50(5):927-39. https://doi.org/10.1097/00006123-200205000-00003