

IgG4-related hypertrophic pachymeningitis with cerebral venous thrombosis

Paquimeningite hipertrófica relacionada à IgG4 associada a trombose venosa cerebral

Arthur da Veiga Kalil Coelho¹⁰ Alexia Carneiro de Almeida¹⁰ Sonia Maria Cesar de Azevedo Silva Moura Magalhães Gomes^{1,20} Antonio José da Rocha³⁰ Herval Ribeiro Soares Neto^{1,40}

¹Hospital do Servidor Público Estadual de São Paulo, Departamento de Neurologia, São Paulo SP, Brazil.

²Universidade Federal de São Paulo, Escola Paulista de Medicina, Departamento de Neurologia, São Paulo SP, Brazil.

³Santa Casa de São Paulo, Faculdade de Ciências Médicas, Departamento de Radiologia, São Paulo SP, Brazil.

⁴Hospital Israelita Albert Einstein, Departamento de Neurologia, São Paulo SP, Brazil.

Arg. Neuropsiguiatr. 2024;82(1):s00431772600.

A 58-year-old female patient presented with a 4-year history of right-sided headache with tinnitus. She had been hospitalized previously due to dysfunction of multiple cranial nerves, such as diplopia, right hemiface hypoesthesia, right peripheral facial palsy, right hearing loss, dysphonia, and dysphagia, followed by venous thrombosis of the right sigmoid sinus (**Figure 1**), which was treated with warfarin. The cerebrospinal fluid yielded 90 leukocytes/mm³ (92% of lymphocytes) and 158 mg/dL of proteins. A magnetic resonance imaging (MRI) scan revealed tentorium-temporo-parietal hypertrophic pachymeningitis (Figure 2). A meningeal biopsy demonstrated dense lymphoplasmacytic infiltrate and storiform fibrosis (Figure 3), two of the three histopathological criteria.^{1,2} Therefore, the diagnosis was made, and rituximab^{3,4} was initiated, with a very important response in terms of symptoms and imaging exams (►Figure 4).

Figure 1 Venous magnetic resonance angiography showing venous thrombosis at the right side.

received February 23, 2023 received in its final form April 06, 2023 accepted April 19, 2023

DOI https://doi.org/ 10.1055/s-0043-1772600. ISSN 0004-282X.

© 2024. The Author(s).

This is an open access article published by Thieme under the terms of the Creative Commons Attribution 4.0 International License, permitting copying and reproduction so long as the original work is given appropriate credit (https://creativecommons.org/licenses/bv/4.0/).

Thieme Revinter Publicações Ltda., Rua do Matoso 170, Rio de Janeiro, RJ, CEP 20270-135, Brazil

Address for correspondence Arthur da Veiga Kalil Coelho (email: arthurvkc@gmail.com)

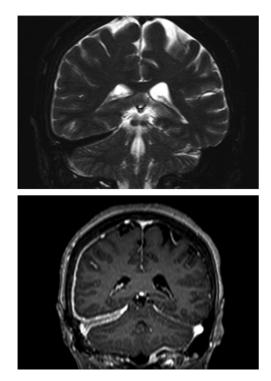

Figure 2 T2 (upper) and postcontrast T1 (bottom) weighted magnetic resonance imaging (MRI) scans, showing dural thickening on coronal view before treatment.

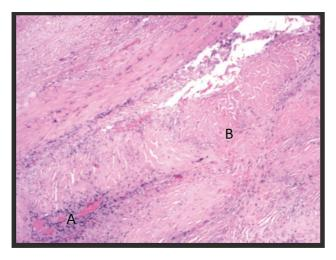

Figure 3 Meningeal biopsy in hematoxylin and eosin stain demonstrating dense lymphoplasmacytic infiltrate (A) and storiform fibrosis (B), two of the three histopathological criteria of IgG4-related disease.

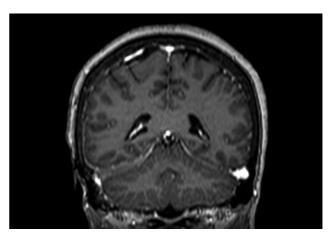

Figure 4 Postcontrast weighted MRI scan showing improvement in dural thickening at the right side on coronal view after treatment with rituximab.

Authors' Contributions

AVKC: writing o the original draft, writing – review and editing; ACA: writing of the original draft; SMCASMMG, AJR, and HRSN: supervision.

Conflict of Interest

AJR is an Associate Editor of this journal.

References

- 1 De Virgilio A, de Vincentiis M, Inghilleri M, et al. Idiopathic hypertrophic pachymeningitis: an autoimmune IgG4-related disease. Immunol Res 2017;65(01):386–394. Doi: 10.1007/s12026-016-8863-1
- 2 Deshpande V, Zen Y, Chan JK, et al. Consensus statement on the pathology of IgG4-related disease. Mod Pathol 2012;25(09): 1181–1192. Doi: 10.1038/modpathol.2012.72
- ³ Lu LX, Della-Torre E, Stone JH, Clark SW. IgG4-related hypertrophic pachymeningitis: clinical features, diagnostic criteria, and treatment. JAMA Neurol 2014;71(06):785–793. Doi: 10.1001/ jamaneurol.2014.243
- 4 Perugino CA, Stone JH. IgG4-related disease: an update on pathophysiology and implications for clinical care. Nat Rev Rheumatol 2020;16(12):702–714. Doi: 10.1038/s41584-020-0500-7