

## First totally robotic mesohepatectomy with selective hepatic artery clamping for the treatment of a combined hepatocellular-cholangiocarcinoma

Rodrigo Cañada Trofo **SURJAN**<sup>1,2</sup>, Sergio do Prado **SILVEIRA**<sup>1,3</sup> and Leonardo Alfonso **BUSTAMANTE-LOPEZ**<sup>1,4</sup>

Received: 31 January 2021 Accepted: 12 May 2021

Mesohepatectomy or central hepatectomy is the removal of the hepatic segments drained by the middle hepatic vein (sg 4,5,8). It is a technically demanding procedure and an alternative to extended hepatectomies to treat centrally located liver tumors<sup>(1)</sup>. The main advantage of this parenchymal sparing procedure is to avoid postoperative liver failure<sup>(2)</sup>. Although minimally invasive approaches have several advantages over the traditional open approach and laparoscopic mesohepatectomies have been previously described, a robotic mesohepatectomy for the treatment of a combined hepatocellular-cholangiocarcinoma (cHCC-CC) has not been previously described.

In this multimedia article we present a robotic mesohepatectomy with selective hepatic artery clamping instead the use of intermittent Pringle maneuver to treat a centrally located cHCC-CC in a patient with chronic hepatic disease.

The patient was a 73-year-old male with previous history of hepatitis C related chronic hepatic disease submitted to routine image studies that disclosed a hepatic tumor. A magnetic resonance with hepatobiliary intravenous contrast agent was performed and disclosed signs of chronic hepatic disease and a 6 cm tumor in the hepatic segment four with no enhancement in the late hepatobiliary phase suggestive of a cholangiocarcinoma. Hepatic volumetry estimated a total hepatic volume of 1750 cm³, the left liver with 882 cm³, the left lateral sector with 630 cm³ and the right liver with 868 cm³ (FIGURE 1).

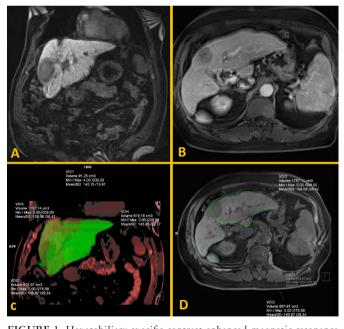

FIGURE 1. Hepatobiliary specific contrast enhanced magnetic resonance image study. A, B) Liver with signs of chronic hepatic disease and tumor in segment 4: A) coronal plane; B) axial plane; C, D) hepatic volumetry disclosing total liver volume of 1750 cm³, left lateral sector with 630 cm³ and the right liver with 868 cm³: C) coronal plane; D) axial plane.

Declared conflict of interest of all authors: none

Disclosure of funding: no funding received

\*E-VIDEO: https://youtu.be/gguw707V-xQ

<sup>&</sup>lt;sup>1</sup> Hospital Nove de Julho - Serviço de Cirurgia, São Paulo, SP, Brasil. <sup>2</sup> Faculdade de Medicina da Universidade de São Paulo, Departamento de Cirurgia, São Paulo, SP, Brasil. <sup>3</sup> Hospital A.C.Camargo Cancer Center, São Paulo, SP, Brasil. <sup>4</sup> Faculdade de Medicina da Universidade de São Paulo. Departamento de Cirurgia Gastrointestinal, São Paulo, SP, Brasil. Corresponding author: Rodrigo Cañada Trofo Surjan. E-mail: rodrigo.surjan@gmail.com

A robotic mesohepatectomy with selective hepatic artery clamping was performed (FIGURE 2, E-VIDEO\*). Operative time was 5 hours. Estimated blood loss was 200 milliliters. Postoperative period was uneventful. The patient was discharged on the fifth postoperative day. He developed mild ascites treated with espironolactone 50 mg p.o. daily for 1 month. Final pathology disclosed a 6.0 cm cHCC-CC with free surgical margins. Three months after the procedure, a magnetic resonance was performed and did not disclose focal hepatic lesions (FIGURE 3).

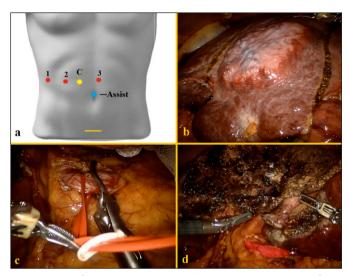

FIGURE 2. Robotic mesohepatectomy. A) trocar placement (1-3 robotic arms: 1- Prograsp for retraction; 2- Maryland Bipolar Forceps- fenestrated; 3- Fenestrated Bipolar Forceps – Bipolar Cadiere. C: robotic camera. (Assist: assistant port); B) cHCC-CC, chronic hepatic disease and lines of transection; C) selective hepatic artery clamping; D) final aspect. (cHCC-CC: combined hepatocellular-cholangiocarcinoma).

While minimally invasive hepatectomies became a well-stablished approach with several advantages over the open approach, laparoscopic central hepatectomies are technically challenging procedures rarely performed<sup>(1)</sup>. Although the robotic approach was developed to compensate innumerous technical limitations imposed by the laparoscopy, robotic mesohepatectomies have been rarely described, and not for the treatment of a cCHC-CC<sup>(3,4)</sup>. We described the first totally robotic mesohepatectomy with selective hepatic artery clamping instead of intermittent Pringle maneuver. Although not previously tested in large clinical studies, we regularly use the selective clamping of the hepatic artery instead of the conventional Pringle maneuver to reduce bleeding during hepatic transection as previously published, and it has proved to be a safe and an effective alternative to avoid remnant liver warm ischemia and reduce the risk of postoperative hepatic failure, especially in patients with chronic hepatic disease<sup>(5,6)</sup>.

Therefore, totally robotic mesohepatectomy with selective hepatic artery clamping is a promising alternative for minimally invasive treatment of centrally located hepatic tumors.

## **Authors' contribution**

Surjan RCT: wrote the article. Surjan RCT: and Silveira SP: designed the study. Bustamante-Lopez LA: performed data collection. Surjan RCT, Silveira SP and Bustamante-Lopez LA: provided critical advice. All authors discussed the results and commented on the article and take full responsibility on the manuscript.

## Orcid

Rodrigo Cañada Trofo Surjan: 0000-0003-3918-8920. Sergio do Prado Silveira: 0000-0003-3415-6700. Leonardo Alfonso Bustamante Lopez: 0000-0002-3159-5858.

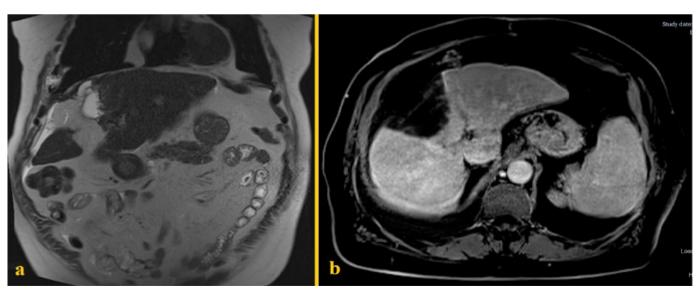

FIGURE 3. Hepatobiliary specific contrast enhanced magnetic resonance image study performed 3 months after the robotic central hepatectomy disclosing no signs of recurrence. A) coronal plane; B) axial plane.

Surjan RCT, Silveira SP, Bustamante-Lopez LA. Primeira mesohepatectomia totalmente robótica com clamp seletivo de artéria hepática para tratamento de hepatocolangiocarcinoma. Arq Gastroenterol. 2021;58(3):408-10.

Keywords - Hepatectomy; robotics; cholangiocarcinoma.

Palavras-chave – Hepatectomia; robótica; colangiocarcinoma.

## **REFERENCES**

- Li J, Wang C, Song J, Chen N, Jiang L, Yang J, Yan L. Mesohepatectomy Versus Extended Hemihepatectomies for Centrally Located Liver Tumors: A Meta-Analysis. Sci Rep. 2017;7:9329. DOI: 10.1038/s41598-017-09535-0.
- Lee SY. Central hepatectomy for centrally located malignant liver tumors: A systematic review. World J Hepatol. 2014;6:347-357. DOI: 10.4254/wjh.v6.i5.347.
- Kitisin K, Packiam V, Bartlett DL, Tsung A. A current update on the evolution of robotic liver surgery. Minerva Chir. 2011;66:281–293.
- Liu R, Wakabayashi G, Kim HJ, Choi GH, Yiengpruksawan A, Fong Y, et al. International consensus statement on robotic hepatectomy surgery in 2018. World J Gastroenterol. 2019;25:1432-44. DOI: 10.3748/wjg.v25.i12.1432.
- Surjan RC, Makdissi FF, Basseres T, Leite D, Charles LF, Bezerra RO, et al. First totally laparoscopic ALPPS procedure with elective hepatic artery clamping: Case report of a new technique. Medicine (Baltimore). 2016;95:e4236. DOI: 10.1097/ MD.0000000000004236.
- Surjan RC, Makdissi FF, Basseres T, Machado MAC. Advanced hepatocellular carcinoma with portal tumor thrombosis in cirrhotic patient: laparoscopic right hepatectomy with vascular reconstruction. J Vis Surg. 2018;4:223. DOI: 10.21037/ joys.2018.10.16.

