

**Image in Focus** 

## **Right coronary artery anomaly**

Kleio Fragkouli<sup>1</sup> (), Theodore Vougiouklakis<sup>1</sup> ()

How to cite: Fragkouli K, Vougiouklakis T. Right coronary artery anomaly. Autops Case Rep [Internet]. 2021;11:e2020242. https://doi.org/10.4322/acr.2020.242

## **Keywords**

Autopsy; Coronary Vessel Anomalies; Adolescent; Death; Sudden.

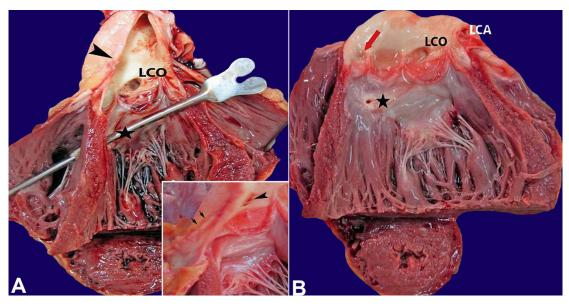

**Figure 1. A**, **B**, and inset - The right coronary artery originated aberrantly from the aortic wall (black arrowhead). The intramural course of the right coronary artery (black arrows in the inset). Congenital atresia of the right coronary artery ostium (red arrow). Defect in the membranous part of the interventricular septum (asterisk). *LCO*: Left coronary ostium. *LCA*: Left coronary artery.

Anomalous origin of the right coronary artery (RCA) from the ascending aorta (high take-off) is uncommon. The prevalence of this anomaly is reported as 0.006% to 0.17%.<sup>1,2</sup> It is notably discovered incidentally during angiography, MRI, or surgery but rarely at autopsy.<sup>1,2</sup> In adolescents and young adults, obstruction to the blood flow due to this RCA anomaly causes ischemia, angina, syncope, or sudden death. Potential symptoms of the right coronary artery

anomaly are typically more pronounced with physical/ athletic activity.<sup>3</sup> During exertion, the aortic root suddenly dilates by increasing systolic blood pressure, and this dilation may press the intramural artery decreasing RCA blood flow. Other possible causes of reduced arterial perfusion include ostial obstruction due to slit-like orifice and compression of RCA between the aorta and the right outflow tract.<sup>3,4</sup> Not only is the distance of the anomalous RCA origin from

<sup>&</sup>lt;sup>1</sup> University of Ioannina, Department of Forensic Medicine and Toxicology, Ioannina, Greece



Copyright: © 2021 The Authors. This is an Open Access article distributed under the terms of the Creative Commons Attribution License, which permits unrestricted use, distribution, and reproduction in any medium, provided the original work is properly cited

aortic annulus considered responsible for myocardial ischemia and sudden death, but also the intramural course of the artery along with a slit-like orifice.<sup>5,6</sup> The congenital atresia of the right coronary artery ostium is exceedingly rare. Absence of myocardial scarring along the RCA territories is considered as significant finding for congenital, non-acquired, atresia of the right coronary artery ostium.<sup>7</sup>

The image above refers to a 16-year-old male, who weighed 55 kg, with no previous medical history, who suddenly collapsed during sports activity. None of his family members had any history of cardiac problems or sudden death. At autopsy, there was no injury on the body. Findings of interest were confined to the heart, which weighed 260 g (mean reference range 276 g for 50 kg). On dissection, congenital atresia of the right coronary ostium was noted. The orifice of the right coronary artery (RCA) was of a slit-like appearance. It was abnormally located on the lateral surface of the aortic wall, on the lesser curvature side of the ascending aorta, approximately 2 cm above the sinotubular junction (Figure 1). The RCA presented a normal lumen and, after its origin, followed an intramural course for a short distance toward the right atrioventricular groove and was discontinued by the postmortem incision. However, most areas of the heart were supplied by branches of the RCA demonstrating the right dominance. In addition, a small defect in the upper interventricular septum, measuring about 3mm in diameter, and a patent foramen ovale were also observed. The left coronary artery normally arose from its ostium, located in the left coronary cusp's sinus. No myocardial scarring was observed.

We reported a rare case of sudden death due to an infrequent RCA anomaly. In this case, we hypothesize that the dilation of the aorta during exercise combined with the slit-like origin of the RCA led to arterial obstruction and sudden death, through acute myocardial ischemia and malignant ventricular arrhythmia in the RCA territory. Interestingly, the co-existence of the patent foramen ovale and the interventricular septum defect makes the case even rare. The defect in the upper interventricular septum could be either a small muscular ventricular septal defect or a small ventricular septal defect in the lower portion of the membranous septum, which could represent a residual defect associated with spontaneous closure of a previously larger ventricular septal defect. Nonetheless, it is uncertain whether these concurring minor anomalies have played a role in the mechanism of sudden death in this case. To the authors' knowledge, this is the first case of anomalous origin of the right coronary artery from the aortic wall with atresia of the right coronary ostium accompanied by patent foramen ovale and ventricular septal defect.

Examination of coronary artery anomalies is substantial for anatomical classification of the coronary artery variants. Also, the necessity of recognition of a rare coronary anomaly through diagnostic modalities in order to prevent devastating events in the young is emphasized.

## REFERENCES

- 1. Eren B, Türkmen N, Gündoğmuş UN. Sudden death due to high take-off right coronary artery. Soud Lek. 2013;58(3):45-6. PMid:23964586.
- 2. Yuksel S, Meric M, Soylu K, et al. The primary anomalies of coronary artery origin and course: a coronary angiographic analysis of 16,573 patients. Exp Clin Cardiol. 2013;18(2):121-3. PMid:23940436.
- Rao C, Rao V, Heggtveit HA, King DL. Sudden death due to coronary artery anomalies: a case report and clinical review. J Forensic Sci. 1994;39(1):246-52. http://dx.doi. org/10.1520/JFS13592J. PMid:8113704.
- 4. Motamedi MHK, Hemmat A, Kalani P, Rezaee MR, Safarnezhad S. High take-off of right coronary artery: an extremely rare case of RCA anomaly. J Card Surg. 2009;24(3):343-5. http://dx.doi.org/10.1111/j.1540-8191.2009.00834.x. PMid:19438794.
- Tavaf-Motamen H, Bannister SP, Corcoran PC, Stewart RW, Mulligan CR, DeVries WC. Repair of anomalous origin of right coronary artery from the left sinus of Valsalva. Ann Thorac Surg. 2008;85(6):2135-6. http://dx.doi. org/10.1016/j.athoracsur.2007.07.006. PMid:18498845.
- Nishida N, Hata Y, Kinoshita K. High takeoff of the left main coronary artery at autopsy after sudden unexpected death in a male. Pathology. 2014;46(4):361-4. http://dx.doi.org/10.1097/PAT.00000000000099. PMid:24798158.
- 7. Angelini P. Congenital coronary artery ostial disease: a spectrum of anatomic variants with different pathophysiologies and prognoses. Tex Heart Inst J. 2012;39(1):55-9. PMid:22412228.

Study carried out at the Department of Forensic Medicine and Toxicology, University of Ioannina.

**Authors' contributions:** The authors equally contributed for the manuscript conception, collectively proofread and approved the final version for publication.

**Ethics statement:** The authors retain an informed written consent for publication.

Conflict of interest: none

Financial support: none

**Submitted on:** June 19<sup>th</sup>, 2020 **Accepted on:** October 25<sup>th</sup>, 2020

## Correspondence

Theodore Vougiouklakis University of Ioannina, Department of Forensic Medicine and Toxicology University Campus – 45110, Ioannina, Greece Phone: +30 26510 265199764 / Fax:+30 26510 265107857 tvougiouk@gmail.com