

Role of SOX9 and Hif-1 α expression in placentas of patients with HELLP

Senem Alkan Akalın¹ 💿, Ece Öcal² 💿, Engin Deveci³* 💿

- 1. Private Medical Practice Department of Gynecology and Obstetrics Bursa Turkey.
- 2. Private Medical Practice Department of Perinatology Diyarbakir Turkey.
- 3. Dicle University Kor Medical School Department of Histology and Embryology Diyarbakir Turkey.

ABSTRACT

Purpose: In this study, we investigated the immunohistochemical staining of SRY-box transcription factor 9 (SOX9) and Hif-1 α expression in placentas of pregnant woman with hemolysis, elevated liver enzymes and low platelets (HELLP) syndrome. **Methods:** Placentas of 20 normotensive and 20 women with HELLP syndrome were processed for routine histological tissue processing. The biochemical and clinical parameters of patients were recorded. Placentas were stained with hematoxylineosin and SOX9 and Hif-1 α immunostaining. **Results:** Normotensive placentas showed normal histology of placenta, however placentas of HELLP syndrome showed intense thrombosis, thinning of the villi membrane and vascular dilatation. In placentas of normotensive patients, SOX9 reaction was immunohistochemically negative, however placentas of HELLP group showed SOX9 expression in decidual cells, and syncytial regions of floating villi and inflammatory cells. In placentas of nemotensive patients, Hif-1 α reaction was mainly negative in vessels and connective tissue cells. Placentas of HELLP group showed increased Hif-1 α expression in decidual cell and especially inflammatory cells in the maternal region. **Conclusion:** Hif-1 α and SOX9 proteins can be used as a marker to show severity of preeclampsia and regulation of cell proliferation and angiogenesis during placental development.

Key words: Pre-Eclampsia. Placenta. Histology. Angiogenesis, Pathologic.

Introduction

Many complications can develop during pregnancy, and they are called maternal morbidity. The most common diseases among pregnancy complications are gestational hypertension, preeclampsia, eclampsia, superimposed preeclampsia, gestational diabetes mellitus (GDM), postpartum hemorrhage and infections^{1,2}. Regular pregnancy follow-ups are important for the early diagnosis of these diseases, but there are no definitive and clear screening and test according to studies. Detailed medical and obstetric history is still the most used method for diagnosis. Most pregnancy complications may be resolved after delivery, however their long-term effect may be continued future^{3,4}.

Hemolysis, elevated liver enzymes and low platelets (HELLP) syndrome was first reported in the literature by Pritchard et al.⁵ in 1954 as severe pregnancy poisoning with hemolysis and thrombocytopenia. However, in 1982, Louis Weinstein redefined the disease as intravascular hemolysis, high liver enzymes and low platelets, which gave the disease its current

*Corresponding author: devecie32@hotmail.com

Received: May 25, 2023 | Accepted: Aug 13, 2023

Research performed at Departments of Gynecology and Obstetrics and Perinatology, Private Medical Practice, and Laboratory of the Department of Histology and Embryology and Faculty of Medicine, Dicle University, Diyarbakır, Turkey.



name⁶. The incidence of HELLP syndrome in pregnancies is 0.2-0.76% in 1,000 live deliveries, the mortality rate is 0-24%, and the perinatal mortality rate is 37%. The incidence of HELLP syndrome is increasing in patients with eclampsia and severe preeclampsia.

There are three different subgroups of HELLP syndrome according to the platelet count. Its clinical presentation is the same as preeclampsia, but some patients may not have hypertension or proteinuria. The pathophysiology of HELLP syndrome is still not clear nowadays. Vascular endothelial injury is the widely accepted theory. Vasoconstrictive substances are released as a result of the deterioration of vascular permeability, and it has been reported that these are found at high rates in patients with HELLP syndrome^{7,8} (Fig. 1). Gardikioti et al.⁹ similarly stated that pathogenesis of HELLP syndrome is linked to increase in response of maternal inflammatory and high endothelial activation. They furtherly claim that there is a relationship between ADAMTS13 and HELLP. ADAMTS13 can be used as reliable diagnostic tool for differential diagnosis of HELLP.

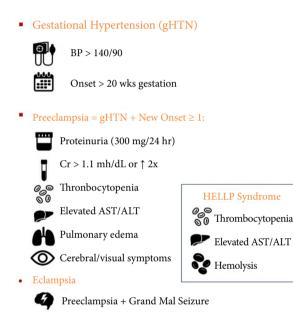

BP: blood pressure; Cr: creatinine; AST: aspartate transaminase; ALT: alanine transaminase. Source: Elaborated by the authors.

Figure 1 – Demonstration of clinical findings of hemolysis, elevated liver enzymes and low platelets (HELLP) syndrome.

Transcription factors belonging to the SOX family were first identified in mammals in 1990. Y-box 9, the sexdetermining region, belongs to the SOX family of transcription factors. Morphologically, it has been reported to have a vital role in survival and many developmental processes. It has also been shown that many tumors have oncogenes. It has been stated that there are important tumors that seriously threaten the life of patients in terms of gynecological malignancies. Among the most common gynecological malignancies, ovarian cancer, cervical cancer, and endometrial cancers have been reported.

Up to now, the obscurity of the molecular mechanisms related to the incidence and development of gynecological malignancies has been the main theme of the studies. Recent studies have reported that multiple mechanisms play a role in the regulation of the expression of the sex-determining region Y-box 9, which leads to the emergence and development of gynecological malignancies¹⁰. In addition, members of the SOX family contain a conserved high mobility group DNA binding domain.

There are 22 known SOX genes in both humans and mice, which are subdivided into nine subgroups (A, B1, B2, C, D, E, F, G, H)¹¹. SOX9 is part of the SOXE subgroup, along with SOX8 and SOX10. These genes share a very conserved

amino acid sequence in the HMG domain and a transactivation domain at the N-terminus. SOXE genes appear to have duplicated early during evolution since they have been detected in lampreys¹². It appears that over time the SOXE genes have acquired other important roles in the development of many organs. SOX9 mutant mice die early during embryogenesis¹³, while SOX10 mutants show defects in neural crest differentiation¹⁴. SOX8 mutant mice are viable and show no detectable phenotypic abnormality, which is thought to be in part to a shared functional redundancy between all three members of the SOXE group¹⁵. All three members seem to have overlapping spatio-temporal expression patterns during development. For example, SOX9 is highly expressed initially during embryonic development of the pancreas, and SOX8 and SOX10 appear to be also expressed although a low levels¹⁶.

Hif-1 was discovered as a transcription factor for the erythropoietin protein-coding gene in humans in 1992. Studies showed that Hif-1 is a heterodimeric protein, and it consists of an Hif-1 α regulatory subunit and an Hif-1 β subunit. When the intracellular oxygen level decreases, prolyl hydroxylase's enzyme activity is inhibited, and these conditions lead to nuclear transcription and synthesis of Hif-1 α after the formation of the active heterodimer Hif-1 β , which has a fundamental role in the transcription of hypoxia-related genes, including angiogenesis, glycolysis, hematopoiesis, and catecholamines. Nowadays, more than 2% of human genes participate in Hif-1 α synthesis in arterial endothelial cells, directly and indirectly¹⁷, of which the vascular endothelial growth factor is the strongest endothelial mitogen¹⁸. Animal experiments showed that the elimination of Hif-1 α gene, which encoded Hif-1 α protein synthesis, stopped the progression of fetal development during days 8 to 9 and led to lethal fetal conditions during days 10 to 11, along with cardiovascular disorders and decreased hematopoiesis¹⁹.

The aim of this study was to investigate SOX9 and Hif-1 α expression of in placentas of women with HELLP syndrome by immunohistochemical methods.

Methods

Patients and follow-up periods

Ethical approval was taken from Dicle University Medical Faculty Ethics Committee for Non-Interventional Clinical Studies (Date: February 28, 2023, protocol number: 74). In our study, 20 normotensive women and 20 women with HELLP syndrome were included. Placentas were obtained from gynecology and obstetrics clinics. All patients signed informed patient consent form. Biochemical and clinical parameters for each patient were recorded. Placental tissues were processed for routine paraffine wax embedding protocol.

Histological tissue processing

Placental tissues were fixed with zinc-Formalin solution (catalog no: Z2902, Sigma-Aldrich, St. Louis, MO, United States of America) and washed under tap water by 5 minutes. Tissues were passed through ascending alcohol series for about 24 hours. Tissues were washed with xylene 2×30 minutes and incubated within paraffin wax. Five-µm sections were cut with microtome (catalog no: Leica RM2265, Wetzlar, Germany). Deparaffinized within xylene for 2×30 minutes, sections were brought to distilled water. Sections were stained with Sox-9 and Hif-1 α immunohistochemical staining²⁰.

SOX9 and Hif-1α immunostaining

All placental tissues were brought to distilled water. Hydrogen peroxide solution (catalog no. TA-015-HP, ThermoFischer, Fremont, CA, United States of America) were dropped on sections for 20 minutes. After washing in phosphate buffer solution (PBS) for 3×5 minutes, ultra V Block (catalog no. TA-015-UB, ThermoFischer, Fremont, CA, United States of America) was applied to sections for 8 minutes. Sections were incubated with primary antibodies SOX9 and Hif-1 α (catalog no. A75956 and A75872, AFG Scientific, United States of America, 1/100) at +4°C overnight. Sections were allowed

to warm at room temperature for 30–60 minutes. Sections were washed with biotinylated secondary antibody (catalog no. TP-015-BN, ThermoFischer, Fremont, CA, United States of America) for 14 minutes. Streptavidin-peroxidase (catalog no. TS-015-HR, ThermoFischer, Fremont, CA, United States of America) was dropped onto sections for 15 minutes. Clearing with PBS, diaminobenzidine (DAB) (catalog no. TA-001-HCX, ThermoFischer, Fremont, CA, United States of America) was used as chromogen. Sections were counter stained with Gill hematoxylin (catalog no. 105174, Sigma-Aldrich, St. Louis, MO, United States of America) and mounted with entellan (catalog no. 107961, Sigma-Aldrich, St. Louis, MO, United States of America). Slides were analyzed with Zeiss Imager A2 Zen 3.0 software (Germany, Carl-Zeiss-Straße, Oberkochen, Germany) and photomicrographed²¹.

Statistical analysis

The data were recorded as median (minimum – maximum). Statistical analysis was done using the IBM Statistical Package for the Social Sciences (SPSS) 25.0 software (IBM, Armonk, New York, United States of America).

Result

Biochemical findings

Age, gravida, parity, systolic blood pressure (BP), diastolic BP, hemoglobin, platelet, glucose, urea, creatinine, alanine transaminase (ALT), aspartate transaminase (AST)-urine protein were recorded in women with normotensive and HELLP syndrome. Data are shown in Table 1. Systolic and diastolic BP level were higher, platelet level was lower in HELLP syndrome group than in normotensive group. Graphical illustration of Table 1 is shown in Fig. 2.

Parameter	Normotensive (n = 20) Median (min-max)	HELLP (n = 20) Median (min-max)
Age	25 (18-33)	32 (26–40)
Gravida	1 (0-3)	5 (1-7)
Parity	0 (0–4)	6 (1-8)
Systolic blood pressure	98 (90–112)	210 (125–220)
Diastolic blood pressure	70 (60–85)	95 (87–109)
Hemoglobin	13 (10–14.5)	12.5 (9.5–13)
Platelet	248 (123–447)	163 (148–398)
Glucose	80 (68–105)	90 (72–125)
Urea	14 (12–20)	32 (18.5–48.60)
Creatinine	0.58 (0.54–0.71)	0.62 (0.53-0.84)
Alanine transaminase	11 (7–20)	14 (9–60)
Aspartate transaminase	15 (12–40)	23 (19–53)
2 h-urine protein	130 (103–180)	985 (450–1,200)

 Table 1 – Clinical and biochemical parameters of normotensive and hemolysis, elevated liver enzymes and low platelets (HELLP) patients.

Source: Elaborated by the authors.

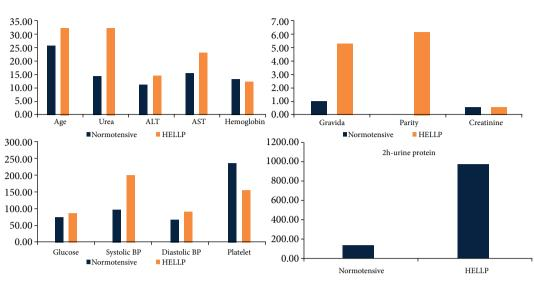

AST: aspartate transaminase; ALT: alanine transaminase; BP: blood pressure; HELLP: hemolysis, elevated liver enzymes and low platelets. Source: Elaborated by the authors.

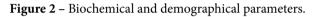

SOX9 and Hif-1a findings

In the placental sections of normotensive patients, SOX9 expression was generally negative in connective tissue cells, in syncytial cells and bridges in areas with floating villi expanding with root villi. SOX9 expression was positive in some Hoffbauer cells. In addition, the SOX9 reaction was generally recorded as negative (Fig. 3a). In the placental sections of the patients with HELLP syndrome, it was clearly detected that there was enlargement of blood vessels and thrombosis with severe bleeding due to HELLP syndrome. It was observed that the decidual cells in the maternal region were hyperplastic, and the expression of SOX9 was evident. SOX9 expression was positive in the syncytial regions of floating villi and inflammatory cells, but negative in connective tissue cells (Fig. 3b).

Hif-1 α reaction was evaluated as negative in the placenta sections of normotensive patients, in the areas where the umbilical cord continues and the arterial vein structure, connective tissue cells and vascular endothelium. It was evaluated that Hif-1 α expression was positive in individual fibroblast cells and syncytial node regions in some collagenized areas (Fig. 3c). In the placental sections of patients with HELLP syndrome, thrombosis increased intensely, and there was thinning of the membrane structure of chorionic villi. Hif-1 α expression was positive in small decidual cell nuclei and numerous clustered inflammatory cells in the maternal region. Expression of Hif-1 α reaction in hyalinized areas, especially in decidual cells, was considered positive (Fig. 3d).

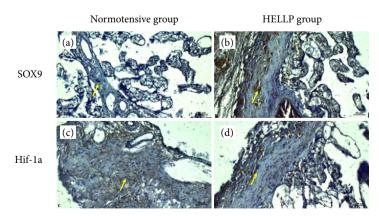

HELLP: hemolysis, elevated liver enzymes and low platelets. Source: Elaborated by the authors.

Figure 3 – Normotensive and HELLP syndrome placentas with immune staining. Decidual cells (yellow arrows). Scale bar = $50 \mu m$; magnification = 40x for all sections.

Discussion

During pregnancy, complications can lead the placental abnormalities such as preeclampsia, GDM, placenta previa and accreta. HELLP syndrome have short- and long-term effects on placenta, additionally on other organs such liver and kidney. Vinnars et al.²² studied 196 women diagnosed with HELLP syndrome. In the histopathology of placenta, intervillous thrombosis, abruption and infarction were more common in women with HELLP syndrome. Nergiz et al.²³ found that Hoffbauer cells were increased in placenta of HELLP syndrome. In their ultrastructural analysis, degenerative structure in cell surface membrane, intracytoplasmic edema, and degenerative vacuoles in syncytiotrophoblast were recorded. HELLP syndrome can also cause renal dysfunction due to glomerular endotheliosis and liver pathology due to apoptosis of liver sinusoidal endothelial cells, causing lesion in renal and hepatic histopathology²⁴.

SRY-box transcription factor 9 or SOX9 is a transcription factor that is required for testicular development, organogenesis of liver and pancreas, cytoskeleton, and chondrocytes. Mutations in SOX9 gene can lead to autosomal sex reversal, skeletal formation, and testis development^{25,26}. Sekido et al.²⁶ studied two genes in Sertoli cell by investigating sry expression. They found that upregulation of SOX9 gene in supporting cells determine their fate as Sertoli cells, which shows importance of SOX9 gene in testis.

Zhao et al.²⁷ studied endothelial to mesenchymal transition in murine endovascular progenitors. They found that endothelial to mesenchymal transition was dependent on relative expression of SOX9 along with Notch signaling, affecting their plasticity, which may be a therapy tool for fibrotic diseases. Xian et al.²⁸ showed that stimulation of SOX9 can induce cellular differentiation gene, and this can be a mechanism in transformation of extra villous trophoblast to endovascular trophoblasts during placentation. In our study, normotensive placentas showed mainly negative SOX9 expression, but positive in Hoffbauer cells (Fig. 3a). In the HELLP group, SOX9 expression was intense in decidual cells, in the syncytial regions of floating villi and in inflammatory cells, but negative in connective tissue cells (Fig. 3b).

Hypoxia-inducible factor- 1α is a pleiotropic transcription factor for the survival of mammalian cells under hypoxia. It affects transcription of battery of downstream genes such as erythropoietin, glucose transporters, glycolytic enzymes, vascular endothelial growth factor during hypoxic conditions. Hif- 1α regulates vasculogenesis in embryonic stage, tumor angiogenesis and ischemia²⁹. During placental formation, cellular hypoxia develops, thus Hif- 1α is activated to induce trophoblast proliferation and the formation of specific cell subtypes³⁰.

Zamudio et al.³¹ investigated role of hypoxia in placentas of women living in high (3,100 m), moderate (1,600 m), and sea level (75 m) altitudes. The authors found that Hif-1 α expression were increased in women living in high altitudes. Elevated Hif-1 α level induced many vascular circulating proteins, which may role in placental pathologies. Ietta et al.³² showed that, in human placenta, Hif-1 α expression is increased when oxygen tension is low, and decreased when oxygen tension is high. They also stated that Hif-1 α is localized in cytotrophoblasts in early weeks of pregnancies, and function to change expression of many genes during placental development. Another study showed that during placentogenesis constitutive expression of Hif-1 α in trophoblastic cells leads to significant decrease in birth weight³³.

In normotensive group, Hif-1α reaction was mainly negative, but it was positive in some fibroblast cells and syncytial node (Fig. 3c). In the placenta with HELLP syndrome, Hif-1α expression was positive in small decidual cell nuclei, but mainly positive in inflammatory cells in the maternal region (Fig. 3d).

Conclusion

HELLP syndrome causes degeneration in syncytial development and decidual cells. Hypoxia causes vascular endothelial dysfunction. Therefore, Hif-1α signal and SOX9 transformation factor may play an important role in determining the severity of preeclampsia and also in the regulation of cell proliferation and angiogenesis.

Conflict of interest

Nothing to declare.

Authors' contribution

Substantive scientific and intellectual contributions to the study: Akalın SA, Deveci E and Öcal S; Conception and design: Akalın SA; Acquisition of data: Akalın SA and Öcal S; Analysis and interpretation of data: Akalın SA and Öcal S; Technical procedures: Deveci E and Öcal S; Histopathological examinations: Deveci E; Statistics analysis: Akalın SA and Deveci E; Manuscript preparation: Akalın SA, Deveci E and Öcal S; Manuscript writing: Akalın SA, Deveci E and Öcal S.

Data availability statement

All data sets were generated or analyzed in the current study.

Funding

Not applicable.

Acknowledgments

Not applicable.

About the authors

Akalın SA and Öcal E are MD. Deveci E is PhD.

References

- Mitra M, Clements KM, Zhang J, Iezzoni LI, Smeltzer SC, Long-Bellil LM. Maternal Characteristics, Pregnancy Complications, and Adverse Birth Outcomes Among Women With Disabilities. Med Care. 2015;53(12):1027–32. https://doi.org/10.1097/MLR.00000000000427
- Ko JY, DeSisto CL, Simeone RM, Ellington S, Galang RR, Oduyebo T, Gilboa SM, Lavery AM, Gundlapalli AV, Shapiro-Mendoza CK. Adverse Pregnancy Outcomes, Maternal Complications, and Severe Illness Among US Delivery Hospitalizations With and Without a Coronavirus Disease 2019 (COVID-19) Diagnosis. Clin Infect Dis. 2021;73(Suppl. 1):S24–S31. https://doi.org/10.1093/cid/ciab344
- Qin J, Wang H, Sheng X, Liang D, Tan H, Xia J. Pregnancy-related complications and adverse pregnancy outcomes in multiple pregnancies resulting from assisted reproductive technology: a meta-analysis of cohort studies. Fertil Steril. 2015;103(6):1492–508.e1-7. https://doi.org/10.1016/j.fertnstert.2015.03.018
- 4. Neiger R. Long-Term Effects of Pregnancy Complications on Maternal Health: A Review. J Clin Med. 2017;6(8):76. https://doi.org/10.3390/jcm6080076

- Pritchard J, Weisman Jr. R, Ratnoff O, Vosburgh G. Intravascular hemolysis, thrombocytopenia and other hematologic abnormalities associated with severe toxemia of pregnancy. N Engl J Med. 1954;250(3):89–98. https://doi.org/10.1056/ NEJM195401212500301
- 6. Weinstein L. Syndrome of hemolysis, elevated liver enzymes, and low platelet count: a severe consequence of hypertension in pregnancy. Am J Obstet Gynecol. 1982;142(2):159-67. https://doi.org/10.1016/s0002-9378(16)32330-4
- Lisonkova S, Bone JN, Muraca GM, Razaz N, Wang LQ, Sabr Y, Boutin A, Mayer C, Joseph KS. Incidence and risk factors for severe preeclampsia, hemolysis, elevated liver enzymes, and low platelet count syndrome, and eclampsia at preterm and term gestation: a population-based study. Am J Obstet Gynecol. 2021;225(5):538.e1-e19. https://doi. org/10.1016/j.ajog.2021.04.261
- Kongwattanakul K, Saksiriwuttho P, Chaiyarach S, Thepsuthammarat K. Incidence, characteristics, maternal complications, and perinatal outcomes associated with preeclampsia with severe features and HELLP syndrome. Int J Womens Health. 2018;10:371–7. https://doi.org/10.2147/IJWH.S168569
- 9. Gardikioti A, Venou TM, Gavriilaki E, Vetsiou E, Mavrikou I, Dinas K, Daniilidis A, Vlachaki E. Molecular Advances in Preeclampsia and HELLP Syndrome. Int J Mol Sci. 2022;23(7):3851. https://doi.org/10.3390/ijms23073851
- Chen H, He Y, Wen X, Shao S, Liu Y, Wang J. SOX9: Advances in Gynecological Malignancies. Front Oncol. 2021;11:768264. https://doi.org/10.3389/fonc.2021.768264
- 11. Kiefer JC. Back to basics: Sox genes. Dev Dyn. 2007;236(8):2356-66. https://doi.org/10.1002/dvdy.21218
- 12. McCauley DW, Bronner-Fraser M. Importance of SoxE in neural crest development and the evolution of the pharynx. Nature. 2006;441(7094):750–2. https://doi.org/10.1038/nature04691
- Akiyama H, Chaboissier MC, Behringer RR, Rowitch DH, Schedl A, Epstein JA, de Crombrugghe B. Essential role of Sox9 in the pathway that controls formation of cardiac valves and septa. Proc Natl Acad Sci U S A. 2004;101(17):6502– 7. https://doi.org/10.1073/pnas.0401711101
- 14. Britsch S, Goerich DE, Riethmacher D, Peirano RI, Rossner M, Nave KA, Birchmeier C, Wegner M. The transcription factor Sox10 is a key regulator of peripheral glial development. Genes Dev. 2001;15(1):66–78. https://doi.org/10.1101/gad.186601
- Sock E, Schmidt K, Hermanns-Borgmeyer I, Bösl MR, Wegner M. Idiopathic weight reduction in mice deficient in the high-mobility-group transcription factor Sox8. Mol Cell Biol. 2001;21(20):6951–9. https://doi.org/10.1128/ MCB.21.20.6951-6959.2001
- 16. Lioubinski O, Müller M, Wegner M, Sander M. Expression of Sox transcription factors in the developing mouse pancreas. Dev Dyn. 2003;227(3):402-8. https://doi.org/10.1002/dvdy.10311
- 17. Ke Q, Costa M. Hypoxia-inducible factor-1 (HIF-1). Mol Pharmacol. 2006;70(5):1469-80. https://doi.org/10.1124/ mol.106.027029
- Semenza GL. HIF-1: Mediator of physiological and pathophysiological responses to hypoxia. J Appl Physiol (1985). 2000;88(4):1474–80. https://doi.org/10.1152/jappl.2000.88.4.1474
- 19. Folkman J. Angiogenesis. Annu Rev Med. 2006;57:1-18. https://doi.org/10.1146/annurev.med.57.121304.131306
- 20. Aşır F, Nergiz Y, Pala A. Vitamin E protected the mouse adrenal gland against immobilization stress. Pol J Vet Sci. 2022;25(3):447–54. https://doi.org/10.24425/pjvs.2022.142029
- 21. Durgun C, Aşır F. Effect of ellagic acid on damage caused by hepatic ischemia reperfusion in rats. Eur Rev Med Pharmacol Sci. 2022;26(22):8209–15. https://doi.org/10.26355/eurrev_202211_30352
- 22. Vinnars MT, Wijnaendts LC, Westgren M, Bolte AC, Papadogiannakis N, Nasiell J. Severe preeclampsia with and without HELLP differ with regard to placental pathology. Hypertension. 2008;51(5):1295–9. https://doi.org/10.1161/ HYPERTENSIONAHA.107.104844
- 23. Nergiz Y, Nergiz Öztürk Ş, Aşır F, Deveci F, Sak ME, Evsen MS, Tunik S, Şeker U. Severe Pre-Eclampsia Complicated by HELLP Syndrome in the Hoffbauer and Syncytiotrophoblast Cells (Ultrastructural And Immunohistochemical Study). Middle East J Sci. 2022;8(2):91-8. https://doi.org/10.51477/mejs.1166842

- 24. Petca A, Miron BC, Pacu I, Dumitrașcu MC, Mehedințu C, Șandru F, Petca RC, Rotar IC. HELLP Syndrome-Holistic Insight into Pathophysiology. Medicina (Kaunas). 2022;58(2):326. https://doi.org/10.3390/medicina58020326
- Aguilar-Medina M, Avendaño-Félix M, Lizárraga-Verdugo E, Bermúdez M, Romero-Quintana JG, Ramos-Payan R, Ruíz-García E, López-Camarillo C. SOX9 Stem-Cell Factor: Clinical and Functional Relevance in Cancer. J Oncol. 2019;2019:6754040. https://doi.org/10.1155/2019/6754040
- 26. Sekido R, Bar I, Narváez V, Penny G, Lovell-Badge R. SOX9 is up-regulated by the transient expression of SRY specifically in Sertoli cell precursors. Dev Biol. 2004;274(2):271-9. https://doi.org/10.1016/j.ydbio.2004.07.011
- Zhao J, Patel J, Kaur S, Sim SL, Wong HY, Styke C, Hogan I, Kahler S, Hamilton H, Wadlow R, Dight J, Hashemi G, Sormani L, Roy E, Yoder MC, Francois M, Khosrotehrani K. Sox9 and Rbpj differentially regulate endothelial to mesenchymal transition and wound scarring in murine endovascular progenitors. Nat Commun. 2021;12(1):2564. https://doi.org/10.1038/s41467-021-22717-9
- Xian L, Georgess D, Huso T, Cope L, Belton A, Chang YT, Kuang W, Gu Q, Zhang X, Senger S, Fasano A, Huso DL, Ewald AJ, Resar LMS. HMGA1 amplifies Wnt signaling and expands the intestinal stem cell compartment and Paneth cell niche. Nat Commun. 2017;8:15008. https://doi.org/10.1038/ncomms15008
- 29. Luo Z, Tian M, Yang G, Tan Q, Chen Y, Li G, Zhang Q, Li Y, Wan P, Wu J. Hypoxia signaling in human health and diseases: implications and prospects for therapeutics. Signal Transduct Target Ther. 2022;7(1):218. https://doi. org/10.1038/s41392-022-01080-1
- Hellwig-Bürgel T, Stiehl DP, Wagner AE, Metzen E, Jelkmann W. Review: hypoxia-inducible factor-1 (HIF-1): a novel transcription factor in immune reactions. J Interferon Cytokine Res. 2005;25(6):297–310. https://doi.org/10.1089/ jir.2005.25.297
- Zamudio S, Wu Y, Ietta F, Rolfo A, Cross A, Wheeler T, Post M, Illsley NP, Caniggia I. Human placental hypoxiainducible factor-1alpha expression correlates with clinical outcomes in chronic hypoxia in vivo. Am J Pathol. 2007;170(6):2171–9. https://doi.org/10.2353/ajpath.2007.061185
- 32. Ietta F, Wu Y, Winter J, Xu J, Wang J, Post M, Caniggia I. Dynamic HIF1A regulation during human placental development. Biol Reprod. 2006;75(1):112–21. https://doi.org/10.1095/biolreprod.106.051557
- Albers RE, Kaufman MR, Natale BV, Keoni C, Kulkarni-Datar K, Min S, Williams CR, Natale DRC, Brown TL. Trophoblast-Specific Expression of Hif-1α Results in Preeclampsia-Like Symptoms and Fetal Growth Restriction. Sci Rep. 2019;9(1):2742. https://doi.org/10.1038/s41598-019-39426-5