



www.arquivosonline.com.br

www.cardiol.br

Brazilian Society of Cardiology • ISSN-0066-782X • Volume 100, Nº 4, Suppl. 1, April 2013

# I BRAZILIAN GUIDELINES ON MYOCARDITIS AND PERICARDITIS



# Arquivos Brasileiros de Cardiologia

# I BRAZILIAN GUIDELINES ON MYOCARDITIS AND PERICARDITIS

### List of authors:

Montera MW, Mesquita ET, Colafranceschi AS, Oliveira Junior AC, Rabischoffsky A, Ianni BM, Rochitte CE, Mady C, Mesquita CT, Azevedo CF, Bocchi EA, Saad EB, Braga FGM, Fernandes F, Ramires FJA, Bacal F, Feitosa GS, Figueira HR, Souza Neto JD, Moura LAZ, Campos LAA, Bittencourt MI, Barbosa MM, Moreira MCV, Higuchi ML, Schwartzmann P, Rocha RM, Pereira SB, Mangini S, Martins SM, Bordignon S, Salles SA



# Arquivos Brasileiros de Cardiologia

**REVISTA DA SOCIEDADE BRASILEIRA DE CARDIOLOGIA - Publicada desde 1948** 

### www.arguivosonline.com.br

SCIENTIFIC DIRECTOR

Luiz Felipe P. Moreira

Associated Editors

CLINICAL CARDIOLOGY

SURGICAL CARDIOLOGY

Paulo Roberto B. Evora

José Augusto Barreto-Filho

CHIEF EDITOR

Luiz Alberto Piva e Mattos

www.cardiol.br

Interventionist Cardiology Pedro A. Lemos

> PEDIATRIC/CONGENITAL CARDIOLOGY Antonio Augusto Lopes

**Arrhythmias/Pacemaker** Mauricio Scanavacca

Non-Invasive Diagnostic Methods Carlos E. Rochitte

**BASIC OR EXPERIMENTAL RESEARCH** Leonardo A. M. Zornoff

Eulógio E. Martinez Fº (SP)

**Editorial Board** 

**EPIDEMIOLOGY/STATISTICS** Lucia Campos Pellanda

ARTERIAL HYPERTENSION Paulo Cesar B. V. Jardim

ERGOMETRICS, EXERCISE AND CARDIAC REHABILITATION Ricardo Stein

FIRST EDITOR (1948-1953) † Jairo Ramos

### Brasil

Adib D. Jatene (SP) Alexandre A. C. Abizaid (SP) Alfredo José Mansur (SP) Álvaro Avezum (SP) Amanda G. M. R. Sousa (SP) André Labrunie (PR) Andrei Sposito (DF) Angelo A. V. de Paola (SP) Antonio Augusto Barbosa Lopes (SP) Antonio Carlos C. Carvalho (SP) Antônio Carlos Palandri Chagas (SP) Antonio Carlos Pereira Barretto (SP) Antonio Cláudio L. Nóbrega (RJ) Antonio de Padua Mansur (SP) Ari Timerman (SP) Armênio Costa Guimarães (BA) Ayrton Klier Péres (DF) Ayrton Pires Brandão (RJ) Barbara M. Janni (SP) Beatriz Matsubara (SP) Braulio Luna Filho (SP) Brivaldo Markman Filho (PE) Bruce B. Duncan (RS) Bruno Caramelli (SP) Carisi A. Polanczyk (RS) Carlos Alberto Pastore (SP) Carlos Eduardo Negrão (SP) Carlos Eduardo Rochitte (SP) Carlos Eduardo Suaide Silva (SP) Carlos Vicente Serrano Júnior (SP) Celso Amodeo (SP) Charles Mady (SP) Claudio Gil Soares de Araujo (RJ) Cleonice Carvalho C. Mota (MG) Dalton Valentim Vassallo (ES) Décio Mion Jr (SP) Denilson Campos de Albuquerque (RJ) Dikran Armaganijan (SP) Djair Brindeiro Filho (PE) Domingo M. Braile (SP) Edmar Atik (SP) Edson Stefanini (SP) Elias Knobel (SP) Eliudem Galvão Lima (ES) Emilio Hideyuki Moriguchi (RS) Enio Buffolo (SP)

Evandro Tinoco Mesquita (RJ) Expedito E. Ribeiro da Silva (SP) Fábio Sândoli de Brito Jr. (SP) Fábio Vilas-Boas (BA) Fernando A. P. Morcerf (RI) Fernando Bacal (SP) Flávio D. Fuchs (RS) Francisco Antonio Helfenstein Fonseca (SP) Francisco Laurindo (SP) Francisco Manes Albanesi Fº (RJ) Gilmar Reis (MG) Gilson Soares Feitosa (BA) Ínes Lessa (BA) Iran Castro (RS) Ivan G. Maia (RJ) Ivo Nesralla (RS) Jarbas Jakson Dinkhuysen (SP) João Pimenta (SP) Jorge Ilha Guimarães (RS) Jorge Pinto Ribeiro (RS) José A. Marin-Neto (SP) José Antonio Franchini Ramires (SP) José Augusto Soares Barreto Filho (SE) José Carlos Nicolau (SP) José Geraldo de Castro Amino (RJ) José Lázaro de Andrade (SP) José Péricles Esteves (BA) José Teles Mendonça (SE) Leopoldo Soares Piegas (SP) Luís Eduardo Rohde (RS) Luiz A. Machado César (SP) Luiz Alberto Piva e Mattos (SP) Lurildo Saraiva (PE) Marcelo C. Bertolami (SP) Marcia Melo Barbosa (MG) Marco Antônio Mota Gomes (AL) Marcus V. Bolívar Malachias (MG) Maria Cecilia Solimene (SP) Mario S. S. de Azeredo Coutinho (SC) Maurício I. Scanavacca (SP) Mauricio Wajngarten (SP) Max Grinberg (SP) Michel Batlouni (SP) Nabil Ghorayeb (SP) Nadine O. Clausell (RS) Nelson Souza e Silva (RJ)

Orlando Campos Filho (SP) Otávio Rizzi Coelho (SP) Otoni Moreira Gomes (MG) Paulo A. Lotufo (SP) Paulo Cesar B. V. Jardim (GO) Paulo J. F. Tucci (SP) Paulo J. Moffa (SP) Paulo R. A. Caramori (RS) Paulo R. F. Rossi (PR) Paulo Roberto S. Brofman (PR) Paulo Zielinsky (RS) Protásio Lemos da Luz (SP) Renato A. K. Kalil (RS) Roberto A. Franken (SP) Roberto Bassan (RI) Ronaldo da Rocha Loures Bueno (PR) Sandra da Silva Mattos (PE) Sergio Almeida de Oliveira (SP) Sérgio Emanuel Kaiser (RJ) Sergio G. Rassi (GO) Sérgio Salles Xavier (RJ) Sergio Timerman (SP) Silvia H. G. Lage (SP) Valmir Fontes (SP) Vera D. Aiello (SP) Walkiria S. Avila (SP) William Azem Chalela (SP) Wilson A. Oliveira Jr (PE) Wilson Mathias Jr (SP)

#### Exterior

Adelino F. Leite-Moreira (Portugal) Alan Maisel (Estados Unidos) Aldo P. Maggioni (Itália) Cândida Fonseca (Portugal) Fausto Pinto (Portugal) Hugo Grancelli (Argentina) James de Lemos (Estados Unidos) João A. Lima (Estados Unidos) John G. F. Cleland (Inglaterra) Maria Pilar Tornos (Espanha) Pedro Brugada (Bélgica) Peter A. McCullough (Estados Unidos) Piero Anversa (Itália)

### **Brazilian Society of Cardiology**

**President** Jadelson Pinheiro de Andrade

Vice-President Dalton Bertolim Précoma

President Elect Angelo Amato Vincenzo de Paola

Administrative Director Marcelo Souza Hadlich

Financial Director Eduardo Nagib Gaui

**Government Liaison Director** Daniel França Vasconcelos

**Communication Director** Carlos Eduardo Suaide Silva

Assistance Quality Director José Xavier de Melo Filho

Scientific Director Luiz Alberto Piva e Mattos

CardiovascularHealth Promotion Director -BSC/Funcor Carlos Alberto Machado

State / Regional Liaison Director Marco Antonio de Mattos

Specialized Department Director Gilberto Venossi Barbosa

Information Technology Director Carlos Eduardo Suaide Silva

Research Director Fernando Bacal

Chief Editor of the Brazilian Archives of Cardiology Luiz Felipe P. Moreira

**BSC Journal Editor** Fábio Vilas-Boas Pinto **Epidemiological Project Council Coordinator** David de Pádua Brasil

**Social Action Coordinators** Alvaro Avezum Junior Ari Timerman

New Project Council Coordinator Glaucia Maria Moraes Oliveira

Use of New Technology Council Coordinator Washington Andrade Maciel

Young Cardiologist Inclusion Council Coordinator Fernando Augusto Alves da Costa

Clinical Practice Quality and Patient Safety Council Coordinator Evandro Tinoco Mesquita

**Standardization and Guideline Council Coordinator** Harry Correa Filho

**Continuing Education Council Coordinator** Antonio Carlos de Camargo Carvalho

Emergency Care and Sudden Death Committee Manoel Fernandes Canesin Nabil Ghorayeb Sergio Timerman

**Cardiovascular Prevention Committee** Antonio Delduque de Araujo Travessa Sergio Baiocchi Carneiro Regina Coeli Marques de Carvalho

**Strategic Planning Committee** Fabio Sândoli de Brito José Carlos Moura Jorge Walter José Gomes

Member Assistance Committee Maria Fatima de Azevedo Mauro José Oliveira Gonçalves Ricardo Ryoshim Kuniyoshi International Liaison Committee Antonio Felipe Simão João Vicente Vitola Oscar Pereira Dutra

# Presidents of State and Regional Brazilian Societies of Cardiology

BSC/AL - Alfredo Aurelio Marinho Rosa

BSC/AM - Jaime Giovany Arnez Maldonado

BSC/BA - Augusto José Gonçalves de Almeida

BSC/CE - Eduardo Arrais Rocha

BSC/CO - Hernando Eduardo Nazzetta (GO)

BSC/DF - Renault Mattos Ribeiro Junior

BSC/ES - Antonio Carlos Avanza Junior

BSC/GO - Luiz Antonio Batista de Sá

BSC/MA - Magda Luciene de Souza Carvalho

BSC/MG - Maria da Consolação Vieira Moreira

**BSC/MS -** Sandra Helena Gonsalves de Andrade

BSC/MT - José Silveira Lage

**BSC/NNE -** Aristoteles Comte de Alencar Filho (AM)

BSC/PA - Claudine Maria Alves Feio

BSC/PB - Alexandre Jorge de Andrade Negri

BSC/PE - Silvia Marinho Martins

BSC/PI - Ricardo Lobo Furtado

BSC/PR - Álvaro Vieira Moura

BSC/RJ - Glaucia Maria Moraes Oliveira

BSC/RN - Carlos Alberto de Faria

BSC/RS - Justo Antero Sayão Lobato Leivas

BSC/SC - Conrado Roberto Hoffmann Filho

BSC/SE - Eduardo José Pereira Ferreira

BSC/SP - Carlos Costa Magalhães

BSC/TO - Adalgele Rodrigues Blois

### Presidents of the Specialized Departaments and Study Groups

**BSC/DA -** Hermes Toros Xavier (SP)

BSC/DCC - Evandro Tinoco Mesquita (RJ)

**BSC/DCM -** Orlando Otavio de Medeiros (PE)

**BSC/DCC/CP -** Estela Suzana Kleiman Horowitz (RS)

BSC/DECAGE - Abrahão Afiune Neto (GO)

BSC/DEIC - João David de Souza Neto (CE)

**BSC/DERC -** Pedro Ferreira de Albuquerque (AL)

**BSC/DFCVR -** José Carlos Dorsa Vieira Pontes (MS)

**BSC/DHA -** Weimar Kunz Sebba Barroso de Souza (GO)

BSC/DIC - Jorge Eduardo Assef (SP)

BSC/SBCCV - Walter José Gomes (SP)

BSC/SBHCI - Marcelo Antonio Cartaxo Queiroga Lopes (PB)

**BSC/SOBRAC -** Adalberto Menezes Lorga Filho (SP)

BSC/DCC/GAPO - Daniela Calderaro (SP)

**BSC/DCC/GECETI -** João Fernando Monteiro Ferreira (SP)

**BSC/DCC/GEECABE -** Luis Claudio Lemos Correia (BA)

BSC/DCC/GEECG - Carlos Alberto Pastore (SP)

**BSC/DCP/GECIP -** Angela Maria Pontes Bandeira de Oliveira (PE)

**BSC/DERC/GECESP** - Daniel Jogaib Daher (SP)

**BSC/DERC/GECN -** José Roberto Nolasco de Araújo (AL)

### Arquivos Brasileiros de Cardiologia

### Volume 100, Number 4, Supplement 1, April 2013

Indexing: ISI (Thomson Scientific), Cumulated Index Medicus (NLM), SCOPUS, MEDLINE, EMBASE, LILACS, SciELO, PubMed



Address: Av. Marechal Câmara, 160 - 3º andar - Sala 330 20020-907 • Centro • Rio de Janeiro, RJ • Brasil Phone.: (21) 3478-2700 E-mail: arquivos@cardiol.br www.arquivosonline.com.br *SciELO*: www.scielo.br

Commercial Department Phone: (11) 3411-5500 E-mail: comercialsp@cardiol.br

Editorial Production BSC - Internal Publication Department Graphic Design and Diagramming Ampel Produções Editoriais





Affiliated at the Brazilian Medical Association

### SUPPORT



The ads showed in this issue are of the sole responsibility of advertisers, as well as the concepts expressed in signed articles are of the sole responsibility of their authors and do not necessarily reflect the views of BSC.

This material is for exclusive distribution to the medical profession. The Brazilian Archives of Cardiology are not responsible for unauthorized access to its contents and that is not in agreement with the determination in compliance with the Collegiate Board Resolution (DRC) N. 96/08 of the National Sanitary Surveillance Agency (ANVISA), which updates the technical regulation on Drug Publicity, Advertising, Promotion and Information. According to Article 27 of the insignia, "the advertisement or publicity of prescription drugs should be restricted solely and exclusively to health professionals qualified to prescribe or dispense such products (...)".

To ensure universal access, the scientific content of the journal is still available for full and free access to all interested parties at: www.arquivosonline.com.br.



Ministério da **Educação** 

### Ministério da Ciência e Tecnologia



# Summary

Myocarditis	bage	1
1. Epidemiology	bage	1
2. Etiology	bage	1
3. Physiopathology	bage	2
4. Diagnosis	bage	3
4.1. Clinical diagnosis	bage	3
4.2. Laboratory assessment	0	
4.2.1. Laboratory markers of inflammatory activity		
4.2.2. Laboratory markers for etiopathogenic investigation		
4.3. Electrocardiogram (ECG)	bage	4
4.4 Echocardiogram	bage	4
4.5. Cardiac magnetic resonance imaging	bage	4
4.6. Computed tomography angiography	bage	5
4.7. Nuclear medicine	bage	5
4.8. Endomyocardial biopsy	bage	5
4.8.1. Technique	bage	6
4.8.2. Complications	bage	6
4.9. Pathology	bage	6
4.9.1. Pathology analysis	bage	6
4.9.2. Immunochemical histological analysis	bage	7
5. Treatment	bage	8
5.1. General and preventive measures: lifestyle, exercise, and diet	bage	8
5.2. General supportive treatment: beta-blockers, ACE inhibitors/ARB, anticoagulants	bage	8
5.3. Specific therapy	bage	8
5.3.1. Immunosuppression	bage	8
5.3.2. Antiviral therapy	bage	9
5.3.3. Immunomodulation	bage	10
6. Special Situations	bage	10
6.1. Treatment of arrhythmias and prevention of sudden death	bage	10
6.2. Fulminant myocarditis	bage	11
6.3. Stress (takotsubo) cardiomyopathy	bage	12
6.4. Chagas myocarditis	bage	12
7. Prognostic assessment	oage	13
Pericarditis	bage	14
1. Epidemiology	oage	14

2. Classification	page 14
3. Etiopathogenesis	page 14

4. Clinical Diagnosis	page 14
4.1. Acute pericarditis	
4.2. Cardiac tamponade	page 15
4.3. Constrictive pericarditis	page 15
4.4. Laboratory markers	page 16
4.4.1. Markers of disease activity	page 16
4.4.2. Markers for etiological diagnosis	page 16
4.5. Electrocardiogram	page 16
4.6. Radiography	
4.7. Echocardiogram	page 17
4.7.1. Pericardial effusion	page 17
4.7.2. Cardiac tamponade	page 17
4.7.3 Constrictive pericarditis	page 17
4.8. Cardiac computed tomography (CT)	page 18
4.9. Magnetic resonance imaging (MRI)	page 18
4.10. Nuclear medicine	page 18
4.11. Pericardiocentesis and pericardial biopsy	page 18
4.12. Histological analysis	page 20
5. Treatment	
5.1. Non-steroidal anti-inflammatory agents and colchicine	1 0
5.2. Immunosuppression	
5.3. Antiviral therapy	1 0
5.4. Treatment of cardiac tamponade	1 0
5.5. Surgical treatment of pericardial diseases	page 22
6. Special situations	page 22
6.1. Chronic kidney disease	page 22
6.2. Postpericardiotomy syndrome	page 22
6.3. Neoplasms and radiotherapy	page 23
6.3.1. Neoplasms	page 23
6.3.2. Radiation-induced pericarditis	
6.4. Tuberculous pericarditis	page 23
6.4.1. Treatment	page 23
6.5. Bacteria and fungi	page 24
6.6. Autoimmune diseases	page 25
6.7. Chylopericardium and hypothyroidism	page 25
6.8. Post-myocardial infarction pericarditis	page 25
6.9. HIV	page 26
6.10. Pericarditis following trauma and aortic dissection	
6.10.1 Posttraumatic pericarditis	
6.10.2. Pericarditis by aortic dissection	
6.11. Recurrent pericarditis	
References	



# I Brazilian Guidelines on Myocarditis and Pericarditis

### ACCOMPLISHMENT

Brazilian Society of Cardiology

### COORDINATOR OF STANDARDS AND GUIDELINES

Harry Correa Filho

### COORDINATOR OF I GUIDELINES

Marcelo Westerlund Montera

### COMMISSION OF WRITING AND PLANNING

Sabrina Bernardez Pereira, Vitor Agueda Salles and Pedro Schwartzmann

### AUTHORS

Marcelo Westerlund Montera (1), Evandro Tinoco Mesquita (1,2), Alexandre Siciliano Colafranceschi (1), Amarino Carvalho de Oliveira Jr. (1), Arnaldo Rabischoffsky (1), Barbara Maria Ianni (3), Carlos Eduardo Rochitte (1,3,4), Charles Mady (1), Claudio Tinoco Mesquita (1,2), Clerio Francisco Azevedo (5), Edimar Alcides Bocchi (3), Eduardo Benchimol Saad (1), Fabiana Goulart Marcondes Braga (3), Fábio Fernandes (3), Felix José Alvarez Ramires (3), Fernando Bacal (3), Gilson Soares Feitosa (6), Hélio Roque Figueira (7,8), João David de Souza Neto (9), Lídia Ana Zytynski Moura (10,11), Luiz Antônio de Almeida Campos (12,13), Marcelo Imbroinise Bittencourt (1,12), Márcia de Melo Barbosa (14), Maria da Consolação Vieira Moreira (15), Maria de Lourdes Higuchi (3), Pedro Schwartzmann (16), Ricardo Mourilhe Rocha (1,12), Sabrina Bernardez Pereira (2), Sandrigo Mangini (3,17), Silvia Marinho Martins (18), Solange Bordignon (19,20), Vitor Agueda Salles (21,22).

### INSTITUTIONS

 Hospital Pró-Cardíaco; 2. Universidade Federal Fluminense; 3. Instituto do Coração - FMUSP; 4. Hospital do Coração - HCOR; 5. Labs D'Or - Grupo Fleury / Instituto D'Or de Pesquisa e Ensino; 6. Hospital Santa Izabel da Santa Casa de Misericórdia da Bahia; 7. Hospital TotalCor; 8. Clínica São Vicente; 9. Hospital de Messejana Dr. Carlos Alberto Studart Gomes; 10. Santa Casa de Curitiba; 11. Pontificia Universidade Católica do Paraná; 12. Universidade do Estado do Rio de Janeiro - UERJ; 13. Hospital Unimed-Rio; 14. Ecocenter - Hospital SOCOR (MG); 15. Faculdade de Medicina da Universidade Federal de Minas Gerais; 16. Hospital das Clínicas da Faculdade de Medicina de Ribeirão Preto - USP; 17. Hospital Israelita Albert Einstein; 18. Pronto-Socorro Cardiológico de Pernambuco, Universidade de Pernambuco; 19. Instituto de Cardiologia, Fundação Universitária de Cardiologia (RS); 20. Hospital Nossa Senhora da Conceição; 21. Instituto Nacional de Cardiologia; 22. Hospital Federal dos Servidores do Estado (RJ).

### REVISION

Antonio Carlos Sobral Sousa, Harry Correa Filho, Iran Castro, Marcus Vinicius Bolívar Malachias, and Mario Sergio de Carvalho Bacellar.

### The guideline should be cited as:

Montera M.W., Mesquita E.T., Colafranceschi A.S., Oliveira Junior A.M., Rabischoffsky A., Ianni B.M., et al. Sociedade Brasileira de Cardiologia. I Diretriz Brasileira de Miocardites e Pericardites. Arq Bras Cardiol 2013; 100(4 suppl. 1): 1-36

### Mailing Address:

Marcelo W. Montera Dona Mariana street, Second floor - Botafogo - Rio de Janeiro Postal Code: 22280-020, E-mail: mmontera@uol.com.br

### DOI: 10.5935/abc.2013S004

### Declaration of potential conflict of interest of authors / collaborators | Brazilian Guidelines on Myocarditis and Pericarditis If the last three years the author / developer of the Guidelines:

Names Members of the Policy	Participated in clinical studies and / or experi- mental trials supported by pharmaceutical or equipment related to the guideline in question	Has spoken at events or activities sponsored by industry related to the guideline in question	It was (is) advisory board member or director of a pharmaceutical or equipment	Committees participated in completion of research sponsored by industry	Personal or institutional aid received from industry	Produced sci- entific papers in journals sponsored by industry	It shares the industry
Alexandre Siciliano Colafranc- eschi	No	No	No	No	No	No	No
Amarino Carvalho de Oliveira Jr.	No	No	No	No	No	No	No
Antonio Carlos Sobral Sousa	No	No	No	No	No	No	No
Arnaldo Rabischoffsky	No	No	No	No	No	No	No
Barbara Maria Ianni	No	No	No	No	No	No	No
Carlos Eduardo Rochitte	No	No	No	No	No	No	No
Charles Mady	No	No	No	No	No	No	No
Claudio Tinoco Mesquita	No	No	No	No	No	No	No
Clerio Francisco Azevedo	No	No	No	No	No	No	No
Edimar Alcides Bocchi	No	No	No	No	No	No	No
Eduardo Benchimol Saad	No	No	No	No	No	No	No
Evandro Tinoco Mesquita	Laboratório Sérgio Franco	Laboratório Sérgio Franco	No	No	No	No	No
Fabiana Goulart Marcondes Braga	No	No	No	No	No	No	No
Fábio Fernandes	No	No	No	No	No	No	No
Felix José Alvarez Ramires	No	No	No	No	No	No	No
Fernando Bacal	No	No	No	No	No	No	No
Gilson Soares Feitosa	No	No	No	No	No	No	No
Harry Correa Filho	No	No	No	No	No	No	No
Hélio Roque Figueira	No	No	No	No	Abbott/ Medtronic	Abbott	No
Iran Castro	No	No	No	No	No	No	No
João David de Souza Neto	No	No	No	No	No	No	No
Lídia Ana Zytynski Moura	No	No	No	No	No	No	No
Luiz Antônio de Almeida Campos	No	No	No	No	No	No	No
Marcelo Imbroinise Bittencourt	No	No	No	No	No	No	No
Marcelo Westerlund Montera	No	No	No	No	No	No	No
Márcia de Melo Barbosa	No	No	No	No	No	No	No
Marcus Vinicius Bolivar Malachias	No	No	No	No	No	No	No
Maria da Consolação Vieira Moreira	No	No	No	No	No	No	No
Maria de Lourdes Higuchi	No	No	No	No	No	No	No
Mario Sergio de Carvalho Bacellar	No	No	No	No	No	No	No
Pedro Schwartzmann	No	No	No	No	No	No	No
Ricardo Mourilhe-Rocha	No	No	No	No	No	No	No
Sabrina Bernardez Pereira	No	No	No	No	No	No	No
Sandrigo Mangini	No	No	No	No	No	No	No
Silvia Marinho Martins	No	No	No	No	No	No	No
Solange Bordignon	No	No	No	No	No	No	No
Vitor Agueda Salles	No	No	No	No	No	No	No

### **Myocarditis**

### 1. Epidemiology

The true incidence of myocarditis is difficult to estimate due to factors such as diversified clinical presentation, the continued infrequency of endomyocardial biopsy (EMB) performance, and the lack of sensitive and standardized histological criteria.

Based on autopsy reports, the estimated incidence of myocarditis varies from 0.2 to 12% and depends on the investigated population<sup>1,2</sup>. The *Myocarditis Treatment Trial* found a myocarditis incidence of 9.6%, confirmed by EMB, in patients with unexplained heart failure<sup>3</sup>. Recent studies that show a high rate of viral genome presence in adults with left ventricular dysfunction suggest that myocarditis is a main determinant of idiopathic dilated cardiomyopathy<sup>4</sup>.

The prevalence of myocarditis is higher in males, especially in young adults, and it represents a main cause of sudden death in children and adults younger than 40 years old <sup>5</sup>. Pediatric survivors of myocarditis exhibit increased mortality and requirements for heart transplantation over a 12-year span.

Myocarditis might also be present in other types of cardiomyopathy, such as amyloidosis and hypertrophic cardiomyopathy, as well as in patients with acute myocardial infarction, for which it is a factor of poor prognosis<sup>6,7</sup>.

### 2. Etiology

Myocarditis can be triggered by several infectious and non-infectious causes, and the most prevalent form occurs secondarily to viral infections (Table 1)<sup>8</sup>.

Viral infections are the most common of the various infectious diseases that can induce myocarditis. The most prevalent cardiotropic viruses include adenoviruses, enteroviruses, parvovirus B19, the herpes simplex virus, the hepatitis C virus (HCV), cytomegalovirus (CMV), and the Epstein-Barr virus. Variations in viral prevalence profiles depend on the investigated geographical area. Adenoviruses, parvoviruses, and herpes viruses are prevalent in Brazil and in Europe, whereas enteroviruses predominate in the United States<sup>10</sup>. Multiple viral infections occur in approximately 30% of viral myocarditis cases.

According to autopsy reports, myocarditis is found in more than 50% of human immunodeficiency virus (HIV/AIDS)infected patients. Non-viral infectious microbial causes of myocarditis include *Clostridium*, *Corynebacterium diphtheria*, *Neisseria meningitidis*, *Streptococcus*, *Listeria*, and *Borrelia burgdorferi* (the etiological agent of Lyme disease)<sup>11</sup>.

In South America, particularly in some areas of Brazil, Chagas myocarditis, which is caused by the protozoan *Trypanosoma cruzi*<sup>12</sup>, is the most prevalent form of myocarditis or dilated cardiomyopathy.

Drugs such as cyclophosphamide, phenytoin, zidovudine, and amphetamines can induce eosinophilic hypersensitivity myocarditis or exhibit direct myocardial toxicity. Eosinophilic hypersensitivity myocarditis must be suspected if peripheral blood eosinophilia or myocardial eosinophilic infiltrates are observed. Vaccination-induced eosinophilic-lymphocytic myocarditis should also be considered<sup>13-15</sup>.

Autoimmune systemic diseases such as Churg-Strauss syndrome<sup>16</sup> and hypereosinophilic syndrome are associated with eosinophilic myocarditis<sup>17</sup>. Although rare, prognoses of giant-cell myocarditis and sarcoidosis might change as a function of early diagnosis and appropriate treatment<sup>18,19</sup>.

Of the connective tissue diseases, rheumatoid arthritis, dermatomyositis, and systemic lupus erythematosus are associated with the highest rates of myocardial inflammatory activity.

Possible etiological factors of peripartum cardiomyopathy include viral activity, autoimmunity, nutritional disorders, and family origin. The prevalence of myocarditis is variable and could occur in as many as 62% of the patients who were subjected to endomyocardial biopsy. Likely, myocarditis in response to viral infections and autoimmune diseases is due to a higher susceptibility to viral infections during pregnancy and postpartum immune responses to fetal cells<sup>20,21</sup>.

### Table 1: Etiology of myocarditis

	Infectious
RNA viruses	Picornaviruses (Coxsackie A + B, echovirus, poliovirus, hepatitis virus), orthomyxovirus (influenza), paramyxoviruses (respiratory syncytial virus, mumps), togaviruses (rubella), flaviviruses (dengue fever, yellow fever)
DNA viruses	Adenovirus (A 1, 2, 3, and 5), erythrovirus [1 (B19V) and 2], herpesviruses (human herpes virus 6 A/B, cytomegalovirus, Epstein-Barr virus, varicella-zoster virus), retrovirus (HIV)
Bacteria	Chlamydia (C. pneumonia/psittacosis), Haemophilus influenzae, Legionella pneumophila, Brucella, Clostridium, Francisella tularensis, Neisseria meningitidis, Mycobacterium tuberculosis, Salmonella, Staphylococcus, Streptococcus A, S. pneumoniae, tularemia, tetanus, syphilis, Vibrio cholerae
Spirochetes	Borrelia recurrentis, Leptospira, Treponema pallidum
Rickettsia	Coxiella burnetii, R. rickettsii/prowazekii
Fungi	Actinomyces, Aspergillus, Candida, Cryptococcus, Histoplasma, Nocardia
Protozoa	Entamoeba histolytica, Leishmania, Plasmodium falciparum, Trypanosoma cruzi, Trypanosoma brucei, Toxoplasma gondii
Helminths	Ascaris, Echinococcus granulosus, Schistosoma, Trichinella spiralis, Wuchereria bancrofti
	Non-infectious
Autoimmune diseases	Dermatomyositis, inflammatory bowel disease, rheumatoid arthritis, Sjögren's syndrome, systemic lupus erythematosus, Wegener's granulomatosis, giant cell myocarditis
Drugs	Aminophylline, amphetamines, anthracyclines, catecholamines, chloramphenicol, cyclophosphamide, doxorubicin, 5-fluorouracil, phenytoin, mesylate, methysergide, trastuzumab, zidovudine

Non-infectious		
Hypersensitivity (to drugs)	Azithromycin, benzodiazepines, clozapine, cephalosporins, dapsone, dobutamin, lithium, diuretics, thiazide, methyldopa, mexiletine, streptomycin, sulfonamides, non-steroidal anti-inflammatory drugs, tetanus toxoid, tetracycline, tricyclic antidepressants	
Hypersensitivity	Bee, wasp, black widow spider, scorpion, snake	
Systemic diseases	Churg-Strauss syndrome, collagen disease, sarcoidosis, Kawasaki disease, scleroderma	
Other	Acute myocardial infarction, hypothermia, transplant rejection, radiation	

### 3. Physiopathology

Viral myocarditis is comprised of acute, subacute, and chronic phases. These temporal and physiopathological stages indicate important diagnostic and therapeutic considerations<sup>22</sup>.

The acute stage is characterized by the presence of viremia. Myocyte loss due to necrosis occurs as a direct result of viral activity, the cytotoxic effects of inflammatory mediators, and oxidative stress products associated with endothelial dysfunction and ischemia23. Direct effects result from viral entry into the cells, which is mediated by membrane receptors such as CAR (coxsackie-adenovirus receptor) as well as cytoplasmic and nuclear damage24. Viral activity induces a complex immune response that is characterized by a considerable infiltration of inflammatory cells such as natural killer cells and macrophages. The inflammatory response also includes the production of cytokines (interleukin-1 and 2. interferon-g, and tumor necrosis factor)25 as a mechanism of defense; however, these cytokines can induce myocyte damage in a time and dose-dependent manner. Neutralizing antibodies are not detectable until day 4 post-viral inoculation when the viral titers are extremely high. These antibodies are part of the immune virus clearance response; titers reach peak levels on day 14 and correlate with viral elimination in cardiac tissues (day 10).

The subacute phase lasts from day 4 to day 14 postinoculation. T lymphocyte infiltration of the myocardium reaches a peak level at 7 to 14 days post-inoculation, and the greatest myocardial cell damage occurs during this period. Additionally, B lymphocyte infiltration appears and gradually increases from the first to the third month<sup>26</sup>. The humoral immune response plays an important role in the processes of myocardial damage and dysfunction. Direct or indirect myocyte injury releases myosin into the circulation, promoting the release of anti-myosin heavy chain antibodies, and also stimulates CD4+ T lymphocytes, which can perpetuate and amplify cardiac cell damage. CD4+ T lymphocyte-stimulated amplification stimulates the production of anti-myosin antibodies from B-lymphocytes, as well as the cytotoxic activity of CD8+ T lymphocytes. Antibody cross-reactivity between viral antigens and myocardial cells can also contribute to myocyte damage. Sera from myocarditis patients exhibits immunohistochemical motifs that could react with various cardiac myocyte membrane or cytoplasmic proteins <sup>27</sup>.

The chronic phase extends from day 15 to day 90 postinoculation and is characterized by intense collagen deposition in the myocardial interstitium, myocardial fibrosis, and progression to heart dilation, dysfunction and failure<sup>28,29</sup>.

In addition to direct bacterial effects on myocytes, bacterial myocarditis-related cell damage is caused by the considerable production of toxins (variations in toxicity levels depend on the etiological agent) and intense inflammatory responses, which are characterized by high cytokine levels and infiltration of inflammatory cells such as macrophages and natural killer cells.

In drug-induced myocarditis, sensitivity responses can vary from hours to months. Hypersensitivity is partially explained as a response to chemically reactive components that bind to proteins and promote structural alterations. These particles are phagocytized by defense cells and macrophages, which subsequently present then to T lymphocytes through surface receptor. Cytokines such as interleukin-5 (IL-5), which stimulates eosinophils, are released as part of the delayed hypersensitivity response. IL-5 accumulation promotes high levels of eosinophilic infiltration, increased hypersensitivity responses, and increased myocardial injury. Genetic predisposition seems to favor this type of response.

Hypereosinophilic syndrome is associated with several systemic diseases such as Churg-Strauss syndrome, cancer, and parasitic and helminth infections, as well as vaccinations. Those can trigger an intense inflammatory response in the myocardium that results in cell injury, dysfunction, and heart failure30-32.

From a pathophysiological perspective, intense eosinophilic infiltrates (mainly CD69-positive cells) occur in the myocardium and other organs and promote the release of mediators that cause extreme damage to the myocytes, thus resulting in necrosis and loss of the myocardial structure. These aggressive factors include eosinophil-derived neurotoxin, eosinophil cationic protein, and eosinophil protease. Additionally, inflammatory cytokines such as tumor necrosis factor (TNF)-a, the interleukins IL-1, IL-6, IL-8, IL-3, and IL-5, and macrophage inflammatory protein also promote myocyte damage and loss and the progression to myocardial dysfunction33.

Giant-cell myocarditis is an autoimmune form of myocardial injury that is histologically characterized by the infiltration of multinucleated giant-cells as well as inflammatory T lymphocytes, eosinophils, and histiocytes. However, well-defined granulomas are not always observed. Cytotoxic CD8+T cells are present in significant numbers and promote intense myocyte injury. This condition is observed in 20% of patients with autoimmune diseases, including Hashimoto's thyroiditis, rheumatoid arthritis, myasthenia gravis, and Takayasu arteritis. The release of large amounts of inflammatory cytokines and oxidative stress mediators causes considerable myocyte damage and results in myocyte loss and fibrotic deposition. The intense damage accelerates the progression of myocarditis and is accompanied by rapid losses of ventricular function and unfavorable clinical prognosis<sup>34</sup>.

Sarcoidosis is a multisystemic disease of unknown etiology that is characterized by the accumulation of T lymphocytes, mononuclear phagocytes, and non-caseating granulomas in the affected tissues<sup>35,36</sup>. The lungs are affected in 90% of sarcoidosis patients, and the presence of lung disease is an independent factor that correlates with sarcoidosis-associated morbidity and mortality.

### 4. Diagnosis

Initially, diagnostic assessment of myocarditis is performed by non-invasive diagnostic methods in response to clinical suspicion of disease. However, a diagnosis must be confirmed by a histological analysis of endomyocardial biopsy samples from the right ventricle. Most clinical cases remain at the level of diagnostic suspicion because only a very small fraction of the patients are subjected to EMB to confirm the presence of inflammatory activity (Figure 1).

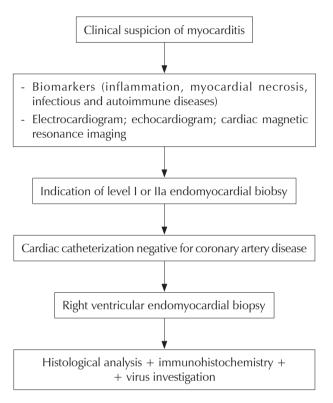

Figure 1 - Flowchart of diagnostic assessment of myocardits

### 4.1. Clinical diagnosis

Clinical manifestations of myocarditis are highly variable and range from subclinical forms such as asymptomatic ventricular dilation and dysfunction to acute clinical manifestations such as decompensated heart failure, fulminant myocarditis with cardiogenic shock, chest pain, myocarditis that mimics coronary heart disease, palpitations, syncope or presyncope, and sudden death<sup>22,37,38</sup>.

Although most cases of myocarditis occur in response to viral infection, respiratory, gastrointestinal, or systemic viral infections are found in only 30% of patients with acute clinical symptoms<sup>39</sup>.

Acute forms with chest pain can be clinically similar to angina and include characteristics similar those typically observed in acute coronary syndrome, including electrocardiogram alterations and increased levels of myocardial necrosis markers. Acute myocarditis might also present with similar characteristics to pericarditis when the epimyocardium is affected. Other clinical presentations include acute heart failure, frequent ventricular and atrial arrhythmias, cardiogenic shock, and death<sup>13,40</sup>.

In newborns and children, myocarditis usually manifests as acute heart failure, sometimes as fulminant heart failure<sup>41</sup>, and less frequently as oligosymptomatic dilated cardiomyopathy.

The subacute and chronic forms of myocarditis often manifest initially as dilated cardiomyopathy of recent or indeterminate onset in asymptomatic patients or patients with symptoms of heart failure.

Myocarditis rarely presents with electrocardiographic alterations that indicate variable degrees of atrioventricular conduction disorders that can be associated or not with bundle branch block. More advanced cases exhibit signs of reduced cardiac output due to complete atrioventricular block such as an escape rhythm<sup>42</sup>.

Other symptoms point to more specific forms of myocarditis, including rash, fever, and peripheral eosinophilia, which are suggestive of hypersensitivity myocarditis;) dilated cardiomyopathy with thymoma, autoimmune disorders, ventricular tachycardia, or advanced block, which are suggestive of giant-cell myocarditis; and ventricular arrhythmias and advanced block, which might indicate sarcoidosis<sup>43</sup>.

#### 4.2. Laboratory assessment

### 4.2.1. Laboratory markers of inflammatory activity

Nonspecific serum inflammatory markers such as the erythrocyte sedimentation rate (ESR), C-reactive protein (CRP) levels, and white blood cell counts might be increased or unaltered. Such markers can reflect either the presence of myocardial or pericardial inflammation or the underlying systemic autoimmune or hypersensitivity disease. The detection of increased levels of myocardial necrosis markers depends on the stage of acute myocarditis progression and the extent of inflammatory activity at the time of diagnosis. Unlike coronary syndromes, which exhibit typical increasing/decreasing curves, the levels of myocardial necrosis markers remain at a plateau in myocarditis. Increased (I or T) troponin levels are more common than increased creatine kinase-MB (CK-MB) levels; high levels indicate a worse prognosis (Table 2)<sup>25-27,33,34</sup>.

#### 4.2.2. Laboratory markers for etiopathogenic investigation

Tests used to investigate the cause of myocarditis depend on the clinical suspicion. As a rule, all patients should be investigated for systemic autoimmune inflammatory diseases such as systemic lupus erythematosus, rheumatoid arthritis, sarcoidosis, Churg-Strauss syndrome, and celiac disease<sup>10</sup>. Viral serological tests often exhibit low sensitivity and specificity and only 4% correlate with myocardial viral infection<sup>44</sup>. Thus, viral serological tests should not be routinely included in diagnostic assessments of myocarditis (table 2). In Brazil, Chagas disease must be routinely investigated in all patients residing in endemic areas due to the high prevalence of infection.

### Table 2 – Recommendation of laboratory exams for myocarditis.

Recommendation class	Indications	Evidence level
Class I	Investigation of systemic inflammatory diseases in acute myocarditis	С
Class IIa	Troponin for diagnosis and prognosis of acute myocarditis	В
Class IIa	Nonspecific inflammatory markers (ESR, CRP, white blood cell count) for diagnosis of acute myocarditis	С
Class IIb	Viral serological testing	В

#### 4.3. Electrocardiogram (ECG)

Electrocardiographic alterations depend on the myocardial inflammatory activity stage. As a rule, the ECG diagnostic sensitivity is 47%<sup>45</sup>.

In acute myocarditis, the most common findings are repolarization disorders and atrioventricular block, as well as patterns that suggest coronary ischemia with ST segment elevation or depression (specific area or diffuse); the presence of Q waves indicates a worse prognosis. Supraventricular or ventricular arrhythmias are frequent findings<sup>27,33</sup>. In the subacute or chronic phases, electrocardiographic signs of chamber remodeling such as ventricular overload and left bundle branch block are common and indicate a worse prognosis<sup>46</sup>.

When the pericardium and myocardium are simultaneously affected (perimyocarditis), the classical electrocardiographic pattern of pericarditis with diffuse ST segment elevation and PR segment depression is commonly observed <sup>47</sup>.

Recommendations for the use of an electrocardiogram in myocarditis are described in Table 3.

 Table 3 – Recommendations for the use of an electrocardiogram in myocarditis assessment

Recommendation class	Indication	Evidence level
Class I	ECG on suspicion of myocarditis	С

### 4.4 Echocardiogram

Echocardiographic findings are nonspecific for myocarditis. The echocardiographic alterations reflect myocardial inflammatory activity and consequences to ventricular function and remodeling; additionally, intraventricular or atrial clots might also be found<sup>48,49</sup>. Alterations in ventricular contractions might be diffuse or segmental and are indistinguishable from signs of ischemia<sup>9,50</sup>.

Right ventricular dysfunction is uncommon and its presence is a sign of worse prognosis<sup>51</sup>. Fulminant myocarditis is usually accompanied by important systolic dysfunction that is characterized by normal chamber diameters and sometimes associated with increased septal wall thickness, which denotes myocardial edema<sup>49,52</sup>. Pericardial effusion in the absence of congestive heart failure suggests pericardial inflammation such as myopericarditis.

Echocardiography plays an important role in the differential diagnosis of myocarditis over other conditions with similar clinical presentations, such as acute valvular heart disease, takotsubo inflammatory cardiomyopathy, and acute myocardial infarction. It also serves as guide for endomyocardial biopsies (Table 4).

# Table 4 – Recommendations for the use of an echocardiogram in myocarditis assessment

Recommendation class	Indications	Evidence level
Class I	Echocardiogram for functional assessment	В
Class IIa	Echocardiogram as a guide during EMB	С

#### 4.5. Cardiac magnetic resonance imaging

Cardiac magnetic resonance imaging (MRI) permits the identification of myocardial inflammatory injuries in the acute and subacute phases of myocarditis, as well as scars that are often present in chronic myocarditis. The three main MRI techniques used to characterize myocardial injury in patients with myocarditis are the T2-weighted sequences (*T2 imaging*), early global myocardial enhancement, and the late enhancement technique53.

T2-weighted images permit the assessment of myocardial edema secondary to regional or systemic inflammation in patients with acute myocarditis.

In the early global enhancement technique, images acquired during the first minutes after gadolinium administration represent the areas most affected by inflammatory injury<sup>54,55</sup>. This assessment measures the signal intensity before and after the injection of gadolinium-based contrast agents and compares the values to the variation of intensity in skeletal muscle tissue within the visual field (e.g. the pectoral muscle). Signal intensity ratios of myocardium to skeletal muscle greater than 4:1 denote inflammation-induced hyperemia and capillary extravasation.

The late enhancement technique permits the assessment of areas with irreversible myocardial injury and thus the identification of necrotic and fibrotic areas in acute or subacute and chronic myocarditis cases, respectively<sup>56-58</sup>. The late enhancement pattern of distribution in myocarditis and myocardial infarction are very different. In myocarditis, the pattern is often mesocardial and the endocardium is spared; however, the distribution is occasionally epicardial and transmural. The enhanced areas are usually multifocal, heterogeneous, sparse, and not restricted to the coronary territories. However, this pattern of distribution does not occur in every case; some cases exhibit patterns similar to those of coronary disease. Although each of the abovementioned individual techniques exhibits satisfactory diagnostic accuracy, several studies have shown that optimal results are achieved when the 3 diagnostic criteria are combined<sup>48</sup>. When at least 1 criterion is present, MRI exhibits sensitivity, specificity, positive predictive value (PPV), negative predictive value, and accuracy rates of 88%, 48%, 68%, 68%, and 70%, respectively; when 2 of the criteria are present, the respective rates are 67%, 91%, 91%, 69%, and 78%<sup>9</sup>. The diagnostic accuracy is greater in acute myocarditis cases than in suspected subacute or chronic cases.

MRI is indicated for the diagnostic assessment of patients with suspected acute or chronic myocarditis and also for patients with recent-onset ventricular dysfunction and suspicion of past myocarditis, regardless of manifestation. However, MRI has particular value in cases with increased levels of myocardial necrosis markers and normal coronary arteries according to angiography (acute infarction-like presentation). MRI must be performed as early as possible when myocarditis is clinically suspected. Follow-up tests must be performed 4 and 12 weeks after the acute episode to assess inflammatory progression and remodeling in positive cases. Due to logistical issues that are inherent to the method, MRI is not indicated for the assessment of patients with fulminant myocarditis and hemodynamic instability (Table 5).

Positive late enhancement correlates with worse long-term prognosis in patients with endomyocardial biopsy-confirmed viral myocarditis. The global mortality and heart disease-related mortality rates are higher in such patients, regardless of clinical symptoms and ventricular function. Negative late enhancement correlates with a low risk of sudden death, regardless of ventricular dysfunction and dilation<sup>59</sup>.

Table 5 – Recommendations for the use of MRI in myocarditis assessment

Recommendation class	Indications	Evidence level
Class I	MRI to assess ventricular function, geometry and morphology when acute, subacute or chronic myocarditis is suspected	В
Class Ila	MRI in diagnostic investigation of acute, chronic, and/or suspected past myocarditis	В
Class Ila	MRI as 4- to 12-week follow- up after the acute episode	С
Class III	MRI for fulminant myocarditis with hemodynamic instability	В

#### 4.6. Computed tomography angiography

Computed tomography angiography (CTA) is faster and more widely accessible than MRI, relative to differential chest pain diagnoses. However, disadvantages of CTA include the use of iodinated contrast agents and ionizing radiation<sup>60</sup>. CTA might provide normal coronary images (when triggered by ECG)<sup>61</sup> and thus rule out ischemia and myocardial infarction.

Additionally, coronary CTA might be used in the differential diagnosis of acute coronary syndrome to exclude significant coronary heart disease in patients who exhibit infarction-like clinical manifestations (chest pain, elevated myocardial necrosis markers, and ECG alterations; Table 6).

#### Table 6 – Recommendations for the use of coronary tomography angiography in myocarditis assessment.

Recommendation class	Indication	Evidence level
Class IIa	Coronary CTA to rule out severe obstructive coronary disease in the investigation of myocarditis	С

#### 4.7. Nuclear medicine

Nuclear medicine analyses have been used to assess patients with suspected myocarditis for more than three decades<sup>62</sup>. The main applications of such modalities are related to assessments of left ventricular function, the presence of cardiac inflammation, myocarditis subtype identification, and therapeutic responses.

In assessments of cardiac inflammation, myocardial inflammation can be detected by various radionuclide techniques<sup>63,64</sup>. Of these, gallium-67 scintigraphy is the most widely used and has a 50% sensitivity rate in myocarditis diagnosis. The best results are achieved when gallium-67 scintigraphy is performed within the first three months from the clinical disease onset<sup>65</sup>. The accuracy of gallium-67 scintigraphy is particularly high in some specific forms of myocarditis (e.g. sarcoidosis).

In gallium-positive cases with inflammation, as indicated by endomyocardial biopsy, changes in the marker over time can be used to monitor inflammatory activity and treatment response (Table 7). In some studies, indium-111-labeled monoclonal antibodies could predict myocarditis in myocardial biopsies.

#### Table 7 – Recommendations for the use of myocardial scintigraphy in myocarditis assessment

Recommendation class	Indication	Evidence level
Class Ilb	Gallium scintigraphy for the investigation of myocarditis	В

#### 4.8. Endomyocardial biopsy

Endomyocardial biopsy (EMB) is the gold standard for myocarditis diagnosis, investigations of viral persistence in the myocardium, and other non-inflammatory cardiovascular

diseases. The aim of EMB is to establish a diagnosis of myocardial inflammation with or without viral persistence and thus to define the need for and type of treatment<sup>66</sup>.

In cases of recent-onset heart failure (less than two weeks) with hemodynamic instability that is non-responsive to usual treatment and/or with ventricular arrhythmias or high-grade heart block, EMB is important in investigations of the causal factors that might affect treatment. EMB can indicate a need for immunosuppressant treatment and thus can improve the prognoses of conditions such as giant-cell and necrotizing eosinophilic myocarditis and cardiac sarcoidosis<sup>67-69</sup>.

Studies have focused on EMB for symptomatic chronic dilated cardiomyopathy with possible viral etiology because antiviral or immunomodulating therapies were found to improve the ejection fraction in patients with symptomatic heart failure after six months of optimized treatment<sup>70</sup>.

Myocarditis can also be induced by some pharmacological agents. EMB plays a crucial role in cases with unclear diagnoses and rapid disease progresses with suspicion of allergic reactions and eosinophilia, as these contribute to a differential diagnosis from other conditions. Due to the invasive nature, EMB is restricted to cases with unfavorable progression and unknown cardiac dysfunction etiology in patients subjected to chemotherapy 71.

Few studies have reported indications of EMB in ventricular arrhythmias of unknown cause. The incidence of histological myocarditis diagnoses in these studies is highly variable. The detection of active myocarditis in a patient with malignant ventricular arrhythmia could theoretically lead to a decision to defer the installation of an implantable cardioverterdefibrillator until the inflammatory activity decreases. Nevertheless, such an approach remains controversial<sup>72</sup>.

The indications of EMB in myocarditis are described in Table 8.

Recommendation class	Indications	Evidence level
Class I	Heart failure (HF) of recent onset (< 2 weeks) without definite cause; non-responsive to usual treatment; hemodynamic deterioration	В
Class I	HF onset between 2 weeks to 3 months without definite cause; associated with ventricular arrhythmias or second- or third-degree atrioventricular block	В
Class IIa	HF onset between 3 months and < 12 months, without definite cause; non-responsive to optimized standard treatment	С
Class IIa	HF due to dilated cardiomyopathy of any duration with suspected allergic reaction and/or eosinophilia	С
Class IIb	Ventricular arrhythmias without definite cause	С

### 4.8.1. Technique

EMB must be performed in a hemodynamics laboratory by a specialist with procedural experience. Local anesthesia is used, with conscious sedation if necessary, under the continuous supervision of an anesthesiologist.

EMB can be performed safely when guided by direct fluoroscopy, with echocardiographic support73,74 to indicate the proper positioning of the bioptome to avoid puncturing the right ventricular (RV) free wall<sup>75</sup>.

MRI prior to EMB might be helpful to identify focal right or left ventricular lesions and thus indicate sites for sample collection<sup>76</sup>. Although no comparative studies support the recommendation to perform EMB in either the right or the left ventricle (LV), EMB should be performed in the LV only if the full extent of disease is limited to the LV, which in some cases might be determined by MRI.

Samples must be taken from the distal portion of the interventricular septum and apical trabecular area of the RV while avoiding the free wall. The number of collected samples depends on the study aims 77. In cases of viral myocarditis, 10 samples are needed (six for viral investigation, two for hematoxylin-eosin (HE) staining, and two for immunohistochemical analysis). In cases of infiltrative or storage diseases, six samples are needed (two for HE staining, two for immunohistochemistry, and two for electron microscopy). The samples for HE staining and immunohistochemistry must be stored in 10% buffered formalin and should not be refrigerated. The samples for viral investigation must be collected in Eppendorf® microtubes (without transport solution), placed on dry ice, and quickly stored at -70 ºC. The samples for electron microscopy must be placed in Eppendorf® tubes with OCT solution.

### 4.8.2. Complications

EMB complications are rare; the complication frequencies were 1.7% in a case study of approximately 2,400 patients78 and less than 1% in another study of more than 4,000 patients79. The use of echocardiogram associated with fluoroscopy resulted in significant reductions in the likelihood of involuntary punctures and subsequent myocardial perforation or coronary injury.

The reported complications include vasovagal syncope, variable grades of atrioventricular (AV) block, perforation of the RV free wall, pneumothorax, perforation of the ventricular septum, puncture site hematoma, intracardiac fistula, retroperitoneal hematoma (femoral access), pericardial effusion, clot displacement, cardiac tamponade, tricuspid chord rupture, and ventricular arrhythmia.

#### 4.9. Pathology

#### 4.9.1. Pathology analysis

The Dallas classic criteria for myocarditis require the presence of inflammatory cells and myocyte necrosis in the endomyocardial biopsy; the absence of necrosis characterizes the so-called borderline myocarditis. The Dallas criteria are widely criticized for a lack of correlation with clinical progression, viral presence and interexaminer variability<sup>80</sup>.

More recently, a suggestion was made to base histological diagnoses of inflammation on lymphocyte and macrophage counts associated with immunohistochemical evaluations of HLA-DR expression<sup>81</sup>.

**Fulminant myocarditis** – The most common cause of fulminant myocarditis is **diffuse lymphocytic myocarditis** with interstitial edema and myocytolysis and good responses to immunosuppressant treatments. A differential diagnosis must be established from giant-cell and necrotizing eosinophilic myocarditis by endomyocardial biopsy due to the prognostic relevance.

**Giant-cell myocarditis** – Chronic diffuse inflammation with giant cell infiltration that usually occurs in patients that present with other autoimmune diseases.

**Necrotizing eosinophilic myocarditis** – Very rare condition, with diffuse inflammatory infiltrate where eosinophils predominate and there is extensive necrosis.

Acute myocarditis – Variable degrees of inflammation in an endomyocardial biopsy; usually presents with lymphohistiocytic infiltrates, intracellular and interstitial edema, and focal or diffuse myocytolysis.

**Chronic active myocarditis** – Frequent form of myocarditis in adults. Endomyocardial biopsy shows active lymphocytic or borderline myocarditis, degenerative fiber changes, and interstitial hypertrophy and fibrosis. Lymphocyte counts might improve diagnostic accuracy as the presence of more than 7 lymphocytes/mm<sup>2</sup> indicates mild myocarditis, while more than 14/mm<sup>2</sup> indicates moderate myocarditis. The diagnostic accuracy can be improved by Immunohistochemical.

**Storage diseases** – Diagnosis requires specific staining techniques to detect amyloid matter, iron, and mucopolysaccharides, among others. Electron microscopy is often helpful for diagnostic confirmation.

**Cardiotoxicity** – Electron microscopy is critical to the early diagnosis of alterations such as those induced by anthracyclines, which are characterized by extensive myofibrillar lysis, mitochondrial rupture and intramyocyte vacuolization82, and injury according to dose progression

### 4.9.2. Immunochemical histological analysis

To perform immunohistochemical analyses of myocardial tissues, at least two endomyocardial biopsy samples are needed. The samples must be stored in 10% buffered formalin at room temperature and must not be frozen. The diagnostic accuracy of immunohistochemistry for the detection of inflammation in myocarditis is higher than that of the histological criteria. The immunohistochemical assessment is based on the analysis of specific antigen-antibody reactions; for this purpose, mononuclear cells (T and B lymphocytes) and other leukocytes are labeled with specific antibodies to improve both inflammatory cell identification and counts. Immunohistochemistry can also identify the cytokine-induced activation of inflammation through the detection of class I and II histocompatibility antigens (HLA-DR) in the endothelial cells

or interstitium of cardiomyocytes or perivascular cells, as well as the expression of intercellular adhesion molecule (ICAM) receptors on cell surfaces<sup>83-85</sup>. Because it detects inflammatory infiltrates as well as cytokine-induced cell adhesion capabilities, immunohistochemistry can identify myocardial inflammation that is distant from the primary infection site, which renders it more accurate than conventional histological analyses for right ventricular endomyocardial biopsy-based myocarditis diagnoses<sup>86,87</sup>.

The increased myocardial expression of HLA-DR and ICAM might be diffuse or localized and is usually associated with the presence of inflammatory cells (more than two CD3+T lymphocytes per optical microscopy field (400X), which corresponds to 7.0 cells/mm<sup>2</sup>)<sup>88-90</sup>.

A diagnosis of myocarditis can be established from a score that combines HLA-DR expression and inflammatory infiltration<sup>91,92</sup>.

Score	Criteria
0	Absence or mild presence of HLA-DR in endothelial and interstitial cells
1	Focal presence of HLA-DR in endothelial and interstitial cells
2	Multifocal presence of HLA-DR restricted to the endothelial cells
3	Diffuse presence of HLA-DR in endothelial cells and focal presence in cardiomyocytes
4	Diffuse presence of HLA-DR in endothelial cells and cardiomyocytes

To establish a diagnosis of myocarditis, the HLA-DR positive score must be at least three or the ICAM-1 positive score must be at least two; additionally, the presence of at least 7.0 inflammatory cells/mm<sup>2</sup> should be observed. Scores from one to three indicate a possible diagnosis of inflammation.

A diagnosis of myocarditis might also be established when lymphocyte counts are at least 14.0 cells/mm<sup>2</sup>. If the count is less than 14 cells/mm<sup>2</sup>, the lymphocyte count might be used for to confirm myocarditis<sup>37,93</sup>.

Table 9 describes the indications for the use of immunohistochemical analysis in myocarditis.

### Table 9 – Indications for the use of immunohistochemistry for myocarditis diagnosis

Recommendation class	Indications	Evidence level
Class I	Immunohistochemistry with class I and II HLA-DR for diagnostic investigation of myocardial inflammation	В
Class I	Immunohistochemistry in the investigation and counting of T and B lymphocyte and macrophage infiltrates	В

### 5. Treatment

# 5.1. General and preventive measures: lifestyle, exercise, and diet

The general measures indicated for myocarditis treatment target symptomatic or asymptomatic heart failure (stages B to D). The restriction of dietary sodium intake to two to three g/day is indicated in the absence of hyponatremia and calorie restriction and is a crucial adjuvant in more advanced clinical stages. Fluid restriction to 1,000 - 1,500 ml/day is also recommended during the symptomatic stage.

Smoking and excessive alcohol consumption are contraindicated, and the patients must monitor body weight to avoid both obesity and cachexia. Non-steroidal anti-inflammatory agents should not be used during the acute phase nor in the presence of heart failure<sup>94,95</sup>. Animal studies showed that aerobic activity during the acute disease phase resulted in increased mortality<sup>96</sup>. Therefore, because myocarditis is a cause of sudden death in young athletes<sup>97</sup>, patients should not perform intense physical exercise for up to six months or longer after the acute phase, depending on the symptoms or the presence of residual effects on ventricular function<sup>98,99</sup>.

Available prophylactic vaccines (mumps, measles, rubella, poliomyelitis, and influenza) should be administered to reduce rates of myocarditis from the corresponding viruses. Vaccination should not be performed during the active disease phase. Studies in animal models show that influenza vaccination prevents myocardial damage but no studies have been conducted in human beings<sup>100</sup>.

Table 10 summarizes the indications of non-pharmacological measures in myocarditis.

# 5.2. General supportive treatment: beta-blockers, ACE inhibitors/ARB, anticoagulants

Modulation of the renin-angiotensin-aldosterone system attenuates the progression of ventricular dysfunction and reduces myocardial fibrosis, necrosis, and inflammation in experimental models<sup>101,102</sup>. Angiotensin-converting-enzyme (ACE) inhibitors and angiotensin-receptor blockers (ARB) are administered to all patients with ventricular dysfunction, even in the absence of heart failure, provided there are no contraindications; ACE and ARB are administered in increasing doses up to the recommended maximum. Maintenance ACE inhibitors/ARB regimens are recommended after ventricular function is normalized. In one study of ACE inhibitor discontinuation, approximately 33% of the patients exhibited new episodes of heart failure versus 5% of patients who did not discontinue the medication<sup>103</sup>. ARB can be used in cases of ventricular dysfunction and intolerance to ACE inhibitors.

The indication for beta-adrenergic blockers in myocarditis arises from the need to reduce the levels of sympathetic activity and noradrenaline and thus to hinder the progression of myocardial dysfunction and improve the prognosis. Betablockers are indicated for all patients with ventricular dysfunction and heart failure in increasing doses up to the recommended maximum, provided there are no contraindications. A maintenance regimen of beta-blockers is recommended for at least 1 year after ventricular function is normalized.

The use of oral anticoagulants (OAC) is indicated in patients with myocarditis associated with paroxysmal or permanent atrial fibrillation (AF), intracavitary clots, or a previous history of thromboembolism<sup>104</sup>.

Table 11 describes the recommendations of pharmacological measures in myocarditis.

# Table 11 – Recommendations of general pharmacological measures in myocarditis

Recommendation class	Indications	Evidence level
Class I	ACE inhibitors and ARB to all patients, except in cases with contraindications	С
Class I	Beta-blockers in ventricular dysfunction	С
Class I	OAC in paroxysmal or permanent AF	С
Class IIa	ACE inhibitors/ARB following normalization of the ventricular function	С
Class IIa	Beta-blockers following normalization of the ventricular function	С

# Table 10 – Recommendations of non-pharmacological measures in myocarditis

Recommendation class	Indications	Evidence level
Class I	Sodium intake of 2 to 3 g/day in patients with heart failure	С
Class I	Fluid restriction to 1,000-1,500 ml/ day in patients with heart failure	С
Class IIa	Body weight monitoring to avoid obesity and cachexia	С
Class IIa	Vaccination when disease is not active	С
Class III	Exercise during and up to 6 months after the acute phase	С
Class III	Use of non-steroidal anti- inflammatory agents in the acute phase and in cases of ventricular dysfunction in the chronic phase	С
Class III	Smoking	А

### 5.3. Specific therapy

### 5.3.1. Immunosuppression

The aim of immunosuppressive treatment for myocarditis is to suppress inflammatory responses and autoimmune activity, to induce consequent improvements in clinical manifestations and ventricular function, and to reduce mortality. Indications for immunosuppressive therapies require a confirmation of myocardial inflammatory activity via endomyocardial biopsy and the exclusion of viral presence (Figure 2).

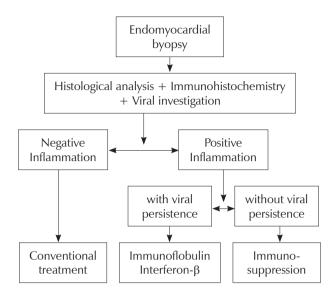

Figure 2 - Therapeutic flowchart for viral myocarditis

Factors such as the spontaneous regression of inflammation, which occurs by approximately 50%. Of cases, the lack of standardization of the diagnostic criteria used in studies, the small number of patients in most trials, the clinical heterogeneity of the investigated populations, and the lack of clinical studies that seek to assess the reduction of mortality alone have resulted in difficulties in analyses of the clinical benefits of immunosuppressant therapy. Clinical studies105 that assessed survival improvements did not find additional benefits from immunosuppressant therapy when compared to conventional treatments for heart failure. However, those studies had several methodological flaws, including a lack of viral investigation and the exclusive use of the Dallas histological criteria to diagnose myocarditis without immunohistochemical analysis. Because these flaws could compromise the results of immunosuppressive therapies, the potential effects of such therapies on mortality reduction remain unexplored.

In patients with chronic heart failure with active myocarditis and without viral infection, immunosuppressive treatment correlated with clinical improvement, reduction in chamber diameters, improvement of ventricular function, and regression of inflammatory activity (Table 12)<sup>106-109</sup>. In cases of autoimmune, eosinophilic hypersensitive, sarcoidosis-related, cyclophosphamide-related (systemic lupus erythematosus) and giant-cell myocarditis, corticosteroids treatment correlated with improvements in clinical manifestations, ventricular function and survival. However, such benefits were reported in studies conducted on small numbers of patients<sup>110-112</sup>.

A combination of prednisone and azathioprine, administered over six months, is the most commonly used

immunosuppressant regimen in patients with post-viral myocarditis (Table 13). Patients receiving immunosuppressant therapy must be closely monitored for side effects that might significantly increase morbidity and mortality.

# Table 12 – Indications for the use of immunosuppressant therapy in myocarditis

Recommendation class	Indications	Evidence level
Class I	Myocarditis induced by giant cells, autoimmune diseases, sarcoidosis, and hypersensitivity, associated with ventricular dysfunction.	В
Class IIa	Myocarditis confirmed by EMB with negative viral tests in patients with chronic HF to improve the clinical state and ventricular function	В
Class III	In acute HF, non-responsive to usual treatment	С

# Table 13 – Immunosuppressant treatment with prednisone and azathioprine

Prednisone
1 mg/Kg/day
Reduce dose by 0.08 mg/kg/week
Maintain dose at 0.3 mg/kg/day
Reduce dose by 0.08 mg/kg/week
Azathioprine
2 mg/kg/day

### 5.3.2. Antiviral therapy

Antiviral therapy is used to eliminate viruses and prevent viral replication. Available regimens include subcutaneous interferon- $\beta$  (IFN- $\beta$ ) infusion and intravenous immunoglobulin (IG-IV).

In an experimental model of viral myocarditis in animals genetically modified for IFN- $\beta$ -deficiency, extensive viral proliferation and intense inflammatory activity were associated with greater ventricular dysfunction and mortality. These results suggest that IFN- $\beta$  is important to the control of viral infection in myocarditis<sup>113</sup>.

Subcutaneous IFN- $\beta$  infusion in patients with dilated cardiomyopathy and viral persistence (adenoviruses and enteroviruses) is associated with viral elimination and clinical improvements in functional capacity and ventricular function<sup>100</sup>. In patients with parvovirus B19-induced myocarditis, IFN- $\beta$  infusion correlated with reduced viral loads and improved endothelial and ventricular function<sup>114</sup>. Therefore, IFN- $\beta$  treatment is an increasingly reliable antiviral treatment option for patients with viral myocarditis.

IG-IV exhibits anti-inflammatory activities and thus reduces immune antiviral responses. It promotes the reduced pro-

inflammatory cytokine activity and exhibits anti-idiotypic properties associated with the reduced production and neutralization of autoantibodies. Additionally, IG-IV exhibits an antiviral activity by reducing viral replication and favoring viral elimination<sup>99</sup>.

The use of IG-IV in recent onset dilated cardiomyopathy was not associated with improved ventricular function when compared to a placebo. However, some methodological flaws might have compromised the results because patients with or without inflammation in endomyocardial biopsies were included; in this study, inflammation was confirmed only in 16% of patients, viral presence was not investigated, and inflammation was diagnosed according to the Dallas criteria<sup>99</sup>.

In adenoviruses and cytomegalovirus (CMV)-induced myocarditis, IG-IV reduced both the viral load and inflammation and consequently improved the clinical state and ventricular function. In parvovirus B19-induced myocarditis, the viral load persisted in 40% of the patients after IG-IV; patients that eliminated the virus exhibited improvements in ventricular function and reduced chamber diameters<sup>115</sup>. These results suggest that the therapeutic benefit of IG-IV is restricted to myocarditis with active inflammation as assessed by immunohistochemistry and positive virus identification (table 14).

# Table 14 – Recommendation of antiviral therapy with immunoglobulin in myocarditis

Recommendation class	Indications	Evidence level
Class IIa	Myocarditis confirmed by EMB and positive testing for adenoviruses, CMV, and parvovirus B19, to improve the clinical state and ventricular function	В
Class IIb	Myocarditis confirmed by EMB and positive testing for adenoviruses, enterovirus, and parvovirus B19 in patients with chronic HF, to improve the clinical state and ventricular function	В
Class III	Use of IG in patients with acute HF, non-responsive to treatment	С

### 5.3.3. Immunomodulation

Immunomodulation is used to reduce inflammatory and autoimmune responses by removing and modulating the aggressive agents that might be involved in myocarditis pathogenesis.

Immunoadsorption therapy by selective plasmapheresis aims to remove specific autoantibodies and can be used with IG-IV to modulate inflammatory cytokines and autoantibody production. Immunoadsorption is associated with IG-IV-induced reductions myocardial inflammatory activity, improvements in functional class and ventricular function, and longer survival after a five-year follow-up period in patients with chronic inflammatory cardiomyopathy and high serum levels of anti- $\beta$ 1 myocardial adrenoceptor autoantibodies.

Although those results point to the possible benefits of immunoadsorption for patients with autoimmune myocarditis, the number of investigated patients was too small to establish a definitive treatment strategy<sup>116</sup>.

The anti-inflammatory properties of pentoxifylline include blocking of TNF- $\alpha$  transcriptase and reduced IL-2 and IL-6 levels with consequent reductions in cytokine-induced cardiac damage<sup>117</sup>.

Pentoxifylline, administered in doses of 1,200 to 2,400 mg/day over six months, resulted in improvements in functional class and ventricular function in patients with dilated cardiomyopathy with chronic heart failure and peripartum cardiomyopathy (Table 15). Those results indicate a beneficial role for pentoxifylline as an adjuvant treatment for chronic inflammatory cardiomyopathy; however, this benefit must be investigated in recent-onset cardiomyopathy and acute myocarditis<sup>118-121</sup>.

# Table 15 – Recommendation for the use of pentoxifylline as an immunomodulator.

Recommendation class	Indication	Evidence level
Class IIb	Use of pentoxifylline in chronic inflammatory or peripartum cardiomyopathy to improve the clinical state and ventricular function	В

### 6. Special Situations

# 6.1. Treatment of arrhythmias and prevention of sudden death

During the acute phase of myocarditis, patients can develop tachy- or bradyarrhythmias. Such arrhythmias often disappear after the acute phase and thus only supportive treatment is normally provided.

As a rule, antiarrhythmic treatment is not recommended for asymptomatic atrial and ventricular extrasystoles. Supraventricular tachycardia (SVT), especially atrial fibrillation and flutter, can induce or exacerbate heart failure. The recommended initial approach to symptomatic sustained SVT is restoration of the sinus rhythm by electrical or chemical cardioversion. For cases of recurrent sustained SVT, therapeutic options include catheter ablation and ventricular frequency control.

Cases of asymptomatic nonsustained (NS) ventricular tachycardia (VT) should not be specifically treated. Sustained ventricular arrhythmias should be treated with antiarrhythmic agents after acute electrical reversion. Only amiodarone is available for such treatments because other class I and III drugs are normally avoided in these patients due to the proarrhythmic effects.

Complete atrioventricular (AV) block and symptomatic sinus bradycardia represent indications for temporary stimulation during the acute phase of myocarditis. These conduction disorders are often transient. As no data exists in the literature about long-term risks for patients with VT or cardiac arrest during the acute phase of myocarditis, management is decided on an individual basis. The implant of a cardiac defibrillator (ICD) is indicated after optimized pharmacological therapy in patients who develop dilated cardiomyopathy during the chronic phase of myocarditis, according to the criteria described in Table 16.

Table 16 – Treatment of arrhythmias and prevention of sudden of	death
in myocarditis	

Recommendation class	Indications	Evidence level
Class I	Placement of temporary transvenous pacemaker in patients with symptomatic bradycardia and/or AV block during the acute phase of myocarditis	С
Class I	Beta-blockers in optimized doses to prevent sudden death in patients with myocarditis	A
Class Ila	ICD implant as primary prevention of sudden death in patients with dilated cardiomyopathy during the chronic phase of myocarditis, functional class II-III, LVEF ≤ 35%, and at least one year of life expectancy	A
Class Ila	ICD implant as primary prevention of sudden death in patients with dilated cardiomyopathy during the chronic phase of myocarditis (>6 months), functional class III-IV, QRS ≥ 150 ms, LVEF ≤ 35%, with indication of TRC, and with at least one year of life expectancy	В
Class IIa	Antiarrhythmic treatment with amiodarone in symptomatic NSVT or sustained VT during the acute phase of myocarditis	С
Class III	Physical activity during the acute phase of myocarditis	С
Class III	Indication of ICD in the acute and subacute phase of myocarditis (<6 months)	С

### 6.2. Fulminant myocarditis

Traditionally, fulminant myocarditis was thought to be the most severe form of acute myocarditis. It is characterized by an acute and extremely fast disease progression with functional class IV congestive heart failure, cardiogenic shock and high lethality in the absence of appropriate hemodynamic support<sup>122</sup>.

In fulminant viral myocarditis, persistently high viral levels usually occur in susceptible individuals in combination with persistent T lymphocyte activation and the production of antibodies that mediate injury responses against myocytes<sup>22</sup>.

Felker et al. described the characteristics clinical fulminant myocarditis over a long-term follow-up period<sup>123</sup>. Frequently, in such patients infectious responses were observed during the last four weeks as well as febrile syndromes during the last 12 weeks. The presentation is acute and progressive

and the vast majority of patients exhibit functional class III/IV symptoms at the time of diagnosis. Additionally, the affected patients exhibit higher levels of arterial hypotension and tachycardia and reduced ventricular dilation than those with non-fulminant myocarditis.

Despite the dramatic progression, the prognosis for fulminant myocarditis can be very good if a diagnosis is established early and clinical and hemodynamic supportive treatments are started immediately; eventually, reversion of the ventricular dysfunction and satisfactory late survival rates are observed<sup>124,125</sup>.

Concerning the specific treatment for myocarditis, identification of causal factors by EMB and histological investigation permits the establishment of specific therapeutic strategies such as immunoglobulin in viral myocarditis cases, immunosuppressants in virus-negative autoimmune myocarditis cases, and corticosteroids in sarcoidosis or giant-cell myocarditis cases. High doses of immunoglobulin were tested and were effective in a case study; however, this result has not yet been confirmed in randomized trials<sup>126,127</sup>. inotropic agents and eventually vasopressor drugs should be included in supportive treatment regimens Immediate failures of pharmacological treatment and fluid replacement indicate a need for hemodynamic support via circulatory assist devices. Frequently used devices such as intra-aortic balloon pumps, percutaneous devices (e.g. TandemHeart and Impella), extracorporeal circulation (ECMO), and paracorporeal artificial ventricles (CENTRIMAG) provide a bridge to recovery or to heart transplantation. Short-term devices are indicated for seven-to-10 days of supportive treatment<sup>128.</sup> If stabilization is not achieved in that time period, ECMO or artificial ventricles might provide additional support and thus increase the odds of ventricular dysfunction recovery<sup>129</sup>.

The indications in fulminant myocarditis are described in table 17.

#### Table 17: Indications in fulminant myocarditis

Recommendation class	Indications	Evidence level
Class I	Myocarditis induced by giant cells, autoimmune diseases, sarcoidosis, and hypersensitivity.	В
Class I	Hemodynamic support by means of temporary circulatory assist devices when fulminant myocarditis is suspected, and when facing failure of inotropic agents, vasoactive drugs with intra-aortic balloon pump	В
Class I	Priority heart transplant in patients who do not exhibit clinical and hemodynamic improvement in spite of the instituted treatment	В
Class I	Circulatory support with long-term devices when clinical and hemodynamic states do not improve after more than 10 days of temporary support	В
Class I	Performance of EMB in fulminant myocarditis	С

Recommendation class	Indications	Evidence level
Class IIb	Use of IG-IV in patients with clinical manifestations of fulminant myocarditis after confirmation of viral infection via EMB; non-responsive to the initial supportive treatment	В
Class IIb	Indication of immunosuppressant therapy for patients with clinical manifestations of fulminant myocarditis after confirmation of inflammation and viral absence by means of EMB; non-responsive to the initial supportive treatment	В

### 6.3. Stress (takotsubo) cardiomyopathy

Stress cardiomyopathy diagnoses in emergency care settings have increased in patients with acute ventricular dysfunction. Older postmenopausal women represent the largest risk group (approximately 80% of cases). Cardiomyopathy is frequently triggered by intense physical or emotional stress, financial losses, or natural disasters and sometimes by stress from other diseases. The prognosis of stress cardiomyopathy is good; the in-hospital mortality rate is 2% and normally, cardiac function is fully recovered in two to four weeks<sup>130</sup>.

The main clinical findings are chest pain, dyspnea, and syncope. Electrocardiographic alterations occur frequently and include segment ST depression (34 to 56%), pathologic Q waves, inverted T wave with QT interval prolongation, and nonspecific repolarization disorders. Cardiac troponin levels are often elevated and small increases in troponin conflict with the contractility and hemodynamic disorders<sup>131</sup>. Left ventriculography and Doppler echocardiography show apical ballooning with dyskinesis or akinesis, which affects 50-67% of the left ventricle and is associated with hyperdynamic basal segments. Gadolinium-contrast MRI is helpful to distinguish stress cardiomyopathy from AMI and myocarditis because myocardial edema and late enhancement are absent. The right ventricle is affected in 25% of the cases. The main acute complications are heart failure, ventricular tachycardia, thromboembolism, mitral regurgitation, and cardiogenic shock.

Stress cardiomyopathy has a good long-term prognosis, which sometimes contrasts with the significant hemodynamic impairment revealed upon clinical assessment. Treatment regimens provide clinical-hemodynamic support to permit spontaneous myocardial recovery. Beta-blockers, ACE inhibitors and diuretics can be used in the absence of arterial hypotension or signs of low cardiac output. Hemodynamic support in patients with arterial hypotension requires the cautious use of inotropic agents such as dobutamine, and vasopressor drugs must be used in cases with refractory hypotension. Mechanical hemodynamic support via an intra-aortic balloon pump is indicated when the clinicalhemodynamic state does not improve. ECMO can be used in patients who progress into refractory shock, due to the transient nature of this condition.

The indications for the diagnosis of takotsubo cardiomyopathy are described in Table 18.

# Table 18 – Indications for the diagnosis of takotsubo cardiomyopathy

Recommendation class	Indications	Evidence level
Class I	Coronary angiography in patients with suspected diagnosis of takotsubo cardiomyopathy, chest pain, and segment ST elevation	С
Class I	Transthoracic echocardiogram in the initial diagnostic assessment of suspected takotsubo cardiomyopathy	С
Class I	MRI to confirm diagnosis of takotsubo cardiomyopathy when there is disagreement between segmental alterations and coronary anatomical injury	С

### 6.4. Chagas myocarditis

Chagas disease is endemic in Latin America132. Chagas myocarditis might present as acute myocarditis during *de novo Trypanosoma cruzi* infection via several transmission pathways, including vertical transmission as chronic myocarditis in the later stages of post-infection progression. Furthermore, Chagas myocarditis can be secondary a reactivated infection during immunodeficient states, particularly HIV infection or after the use of immunosuppressants.

The manifestation of acute myocarditis depends on the degrees of cardiac involvement and systemic disease and thus varies from symptomatic forms (sinus tachycardia, low QRS voltage, conduction disorders, QT interval alterations, signs of altered ventricular repolarization, arrhythmias, biventricular function impairment, acute heart failure) to subclinical forms, in which a diagnosis depends on clinical suspicion<sup>13</sup>. Acute myocarditis must always be considered in patients who reside in endemic areas or in whom transmission could occur through vectors or other forms such as oral, congenital and blood transfusions. Acute myocarditis might be associated with signs of systemic infection, such as fever and hepatosplenomegaly, as well as signs of parasitic entry in cases of vector-mediated transmission. Reactivated Trypanosoma cruzi infections associated with immunodeficient states might present as acute myocarditis, but the systemic manifestations might be more variable and affect the skin (chagoma and erythema) and the bone marrow and induce meningoencephalitis, fever and hepatosplenomegaly. Biopsy-based differential diagnoses between reactivation and rejection-induced myocarditis can be difficult133. The congenital form might present with jaundice, skin hemorrhage, and neurological signs, particularly in premature newborns. The presence of acute inflammation and apoptosis and lack of significant fibrosis is indicated by lesions in anatomical pathology examinations. Diagnosis is based on the presence of the parasite in the myocardium; alternatively, detection of the parasite in the bloodstream provides a sound basis for diagnosis. Blood smears and xenodiagnosis are commonly used to determine the presence of the parasite. In Brazil, treatment of the acute and reactivated forms is based on specific drug regimens such as benznidazole in doses of five to 10 mg/kg/day over 30 to 60 days in adults

and 15 mg/kg/day in children, and it is highly successful. Allopurinol also successfully treated reactivated disease.

Chronic myocarditis can be found in chronic Chagas disease, which can manifest after a long latency period because acute infection, alone or combined with another disorder, can present as chronic or acute heart failure, arrhythmia, sudden death, and pulmonary or systemic embolism<sup>134,135</sup>. The signs and symptoms are typical of cardiomyopathy, with an eventual higher incidence of bradycardia and conduction disorders that particularly affect the right bundle branch. The prognosis for this form of cardiomyopathy is poor when compared to other forms<sup>136</sup>. The potential mechanisms involved in the pathogenesis of this form include neurogenic and microvascular injury, apoptosis, chronic inflammation, fibrosis, parasite persistence, and autoimmunity<sup>137</sup>. Currently, parasitic persistence is indicated as an important trigger of Chagas chronic myocarditis<sup>138</sup>. However, other agents might also influence the development of chronic myocarditis<sup>139</sup>. During the chronic phase of Chagas disease, when the clinical diagnosis is highly suggestive and based on compatible epidemiological data, positive serological tests, and typical manifestations of heart failure or other cardiac disorders, an endomyocardial biopsy is usually not performed and other methods may be used<sup>140</sup>. Heart failure might result in BNP elevation and a more intense pro-inflammatory process<sup>141,142</sup>. Specific treatments for the forms without heart failure are controversial and contraindicated in forms with heart failure<sup>143,144</sup>. The treatment regimens are identical to those used for other forms of both compensated and decompensated heart failure<sup>145-148</sup>. Previously, some surgical procedures were considered to be potentially favorable but were later forsaken149-151. In the terminal stage, heart transplantation or the use of circulatory assist devices156 is indicated to improve the quality of life and survival<sup>152-155</sup>. Although transplantation requires special monitoring due to the higher number of comorbidities, including neoplasia and the reactivation of infection, the outcomes are better for this form of myocarditis than for other forms<sup>57-161</sup>.

The indications for the diagnosis and treatment of Chagas myocarditis are described in Table 19.

# Table 19 – Indications for the diagnosis and treatment of Chagas myocarditis

Recommendation class	Indications	Evidence level
Class I	Serological tests (2 different techniques) for the diagnosis of Chagas myocarditis in children older than 7 months old	С
Class I	Investigation of <i>T. cruzi</i> (through endomyocardial, skin, or other affected organ biopsy) in cases of reactivation of Chagas myocarditis	С
Class I	Specific treatment with benznidazole in cases of reactivation of Chagas myocarditis	С
Class IIa	Treatment with allopurinol in the absence of ventricular dysfunction in patients with reactivated Chagas myocarditis	С
Class Ilb	Routine serological testing to diagnose reactivation of <i>T. cruzi</i> infection	С

### 7. Prognostic assessment

The natural progression of myocarditis varies in a causedependent manner, and clinical and hemodynamic data can contribute to a determination of prognosis (Table 20)<sup>13</sup>.

There are several clinical and pathological forms of myocarditis, and endomyocardial biopsies not only serve to establish diagnoses but might also contribute to prognostic assessments. This is primarily accomplished through the identification of the specific forms of myocarditis such as fulminant, giant-cell, chronic active and eosinophilic myocarditis and sarcoidosis. Clinical and pathological findings might help to distinguish, for example, fulminant lymphocytic from acute lymphocytic myocarditis, with important prognostic implications (table 1)<sup>162</sup>. The onset of fulminant lymphocytic myocarditis is clearly indicated by a severe hemodynamic compromise approximately two weeks after a viral prodrome. Despite the initial severity, the odds of ventricular function recovery are high and thus the overall prognosis is good when treatments establish a satisfactory level of vital support (eventually using inotropic agents or mechanical circulatory assistance)<sup>163</sup>.

Previously, the low sensitivity and exclusive use of the Dallas criteria did not permit a strong correlation between histological findings and clinical progression in patients<sup>45</sup>. Currently, indications of viral presence might contribute to predictions of clinical outcomes. In one observational study of 59 biopsy samples that were collected from 48 children with clinical and histological myocarditis or dilated cardiomyopathy diagnoses, viral presence as detected by polymerase chain reaction (PCR) correlated with a poorer prognosis that resulted in heart transplantation or death<sup>164</sup>.

The impairment of right ventricular function is also frequently predictive of death or a requirement for heart transplantation<sup>76</sup>.

#### Table 20 – Correlations of clinical scenarios and prognosis in myocarditis

Clinical scenario	Prognosis	
Syndrome similar to acute myocardial infarction with normal coronary arteries	Good when lymphocytic myocarditis is diagnosed via biopsy	
Heart failure with hemodynamic compromise	Good in fulminant lymphocytic myocarditis, but therapeutic support may require inotropic therapy or mechanical circulatory assistance.	
Heart failure with LV dilation and new ventricular arrhythmias, advanced block, or non-response to usual treatment in 1 to 2 weeks	Poor; high risk of death or required heart transplantation when giant-cell myocarditis is found on biopsy. Requirement for pacemaker or defibrillator increases when sarcoidosis is found.	
Heart failure with LV dilation, without ventricular arrhythmias or advanced block	Good during the first few years, but risk of late disease progression into heart failure and cardiomyopathy when the viral genome persists	
Heart failure and eosinophilia	Poor	

\* Adapted from de Cooper LT Jr. Myocarditis. N Engl J Med. 2009 Apr 9; 360(15):1526-38.29

### **Pericarditis**

### 1. Epidemiology

There are no official reports of epidemiological data relative to pericardial disorders in Brazil. Additionally, the available data in the international literature are scarce and are influenced by the characteristics of each institution. Data from emergency departments indicate that 5% of patients with chest pain in whom acute coronary insufficiency is ruled out<sup>165</sup> and 1% of patients with ST segment elevation have acute pericarditis<sup>166</sup>.

Pericardial effusion and cardiac tamponade appear more frequently in response to tuberculosis or neoplasms. The frequencies of these findings due to other causes are lower in pericarditis.

### 2. Classification

Pericarditis is an inflammatory process of the pericardium in response to multiple causes. It can manifest as primary or secondary disease. Although it is usually benign and selflimited, pericarditis can be associated with pericardial effusion or constriction, which result in increased morbidity<sup>167,168</sup>. Pericarditis is classified according to clinical progression and presentation as<sup>153,169</sup>:

- Acute pericarditis
- · Chronic pericarditis
- · Pericardial effusion and cardiac tamponade
- · Constrictive pericarditis
- Recurrent pericarditis

### 3. Etiopathogenesis

Pericarditis has both infectious and non-infectious causes (Table 21). Viral pericarditis is the most common form of pericardial infection and is due to direct viral activities or to the corresponding immune response. The viruses most commonly associated with pericarditis are enteroviruses, echoviruses, the Epstein-Barr virus, herpes simplex virus, influenza virus, and cytomegalovirus; the latter most frequently affects immunodeficient and HIV-positive individuals<sup>170</sup>. In seropositive individuals, pericarditis can be caused by infectious, non-infectious, or neoplastic (Kaposi's sarcoma, or lymphoma) diseases and can occasionally progress to myopericarditis<sup>25</sup>.

Generally, bacterial pericarditis presents with pericardial effusion. It can occur in response to conditions such as pneumonia or empyema, through hematogenous dissemination, or after heart or chest surgery and can be induced by a wide variety of bacterial species. Although the frequency of tuberculous pericarditis (TBP) decreased in response to the effective control of pulmonary tuberculosis (TB), it can still be found, particularly among HIV-infected individuals<sup>171,172</sup>.

Pericardial autoimmune involvement is found mainly in cases of systemic lupus erythematosus, rheumatoid arthritis, scleroderma, polymyositis and dermatomyositis.

Post-infarction pericarditis might occur early (e.g. within the first three days after acute myocardial infarction

(pericarditis epistenocardica)) and in such cases, can affect the adjacent epicardium and pericardium. Alternatively, it might appear from three weeks to six months after an infarction due to autoimmune activity; such instances are known as Dressler's syndrome. Kidney failure is a common cause of pericardial disease that induces effusion in 20% of patients and can manifest as uremic or dialysis-associated pericarditis. Neoplastic pericarditis occurs in response to tumoral or lymphatic invasion or hematogenous dissemination<sup>167</sup>.

### Table 21 – Causes of pericarditis

	Infectious
	Viral ( <i>coxsackie</i> , herpes, enteroviruses, CMV, HIV, EBV, varicella, rubella, influenza, etc.)
	Bacterial (Pneumococcus, meningococcus, Haemophilus, Chlamydia, Mycobacteria, Mycoplasma, Leptospira, etc.)
	Fungal (Candida, Histoplasma)
	Parasitic (Toxoplasma, Entamoeba histolytica, etc.)
	Autoimmune diseases
p	Systemic lupus erythematosus, rheumatoid arthritis, rheumatic fever, scleroderma, ankylosing spondylitis, systemic sclerosis, dermatomyositis, olyarteritis nodosa, polymyositis, thrombocytopenic purpura, postcardiotomy syndrome, post-myocardial infarction syndrome, among others
	Diseases of adjacent organs
	Myocarditis, myocardial infarction, aortic dissection, pulmonary infarction, pneumonia, empyema, esophageal diseases, hydropericardium in heart failure, paraneoplastic syndromes
	Metabolic diseases
	Kidney failure (uremia), dialysis, myxedema, Addison's disease, diabetic ketoacidosis
	Neoplastic diseases
	Primary: mesothelioma, sarcoma, fibroma, lipoma and others
	Secondary to: lung, breast, stomach, and colon cancer, leukemia and lymphoma, melanoma, sarcoma, among others
	Trauma
	Direct: penetrating chest wounds, esophageal perforation, foreign bodies
	Indirect: non-penetrating chest wounds, mediastinal irradiation
	Other situations or syndromes
	Pericardial and myocardial injury syndromes, inflammatory bowel disease, Loffler's syndrome, Stevens-Johnson syndrome, giant-cell aortitis, eosinophilic syndrome, acute pancreatitis, pregnancy, among others

### 4. Clinical Diagnosis

### 4.1. Acute pericarditis

Acute pericarditis classically manifests as a febrile syndrome that frequently affects the upper airways and includes chest pain and pericardial friction rub. Chest pain might vary in response to respiration or chest position; additionally, the intensity and duration are variable. The pericardial friction rub might have one, two, or three sounds and can be transient. Pleural involvement is denoted by a pleural effusion or friction rub. Occasionally, pericarditis is associated with myocarditis, which must be suspected when clinical signs of acute ventricular dysfunction are present. pericardial effusion with or without cardiac tamponade, immunosuppression, previous use of oral anticoagulants, and global dysfunction on echocardiogram suggestive of myopericarditis. The presence of these markers indicate a need for hospital admission, more aggressive etiological investigation, and therapeutic optimization<sup>173,174</sup>.

High-risk markers in acute pericarditis include elevated levels of myocardial necrosis enzymes, fevers higher than 38°C, leukocytosis (high risk for purulent pericarditis), large

A flowchart of assessment of pericarditis on admission is shown below (Figure 3).

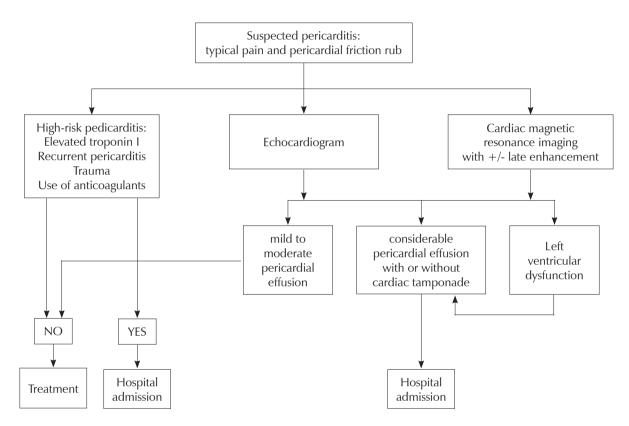

Figure 3 - Flowchart of behavior related to pericarditis on admission

### 4.2. Cardiac tamponade

The pericardial sac contains a small amount of fluid (30 to 50 ml) that surrounds the heart. If a large amount of fluid accumulates and surpasses the distension capability of the pericardial fibroelastic tissue, the heart chambers are progressively compressed due to the increased intrapericardial pressure, reduced cardiac volume, and greater ventricular interdependence<sup>175</sup>.

Tamponade progression depends on the speed of installation and the causal factor; acute cardiac tamponade develops within a few minutes after trauma, heart or aortic rupture, or as a complication of diagnostic and therapeutic procedures (cardiac biopsy, electrophysiological studies, atrial appendage occlusion, interatrial septum occluders, etc.) and results in shock. Subacute cardiac tamponade develops in days to weeks and might be associated with dyspnea and fatigue. Low-pressure (occult) tamponade occurs in hypovolemic patients with a consequent reduction in intracardiac pressure, which favors extrinsic compression by the pericardial effusion. Regional cardiac tamponade occurs when a localized effusion or hematoma exerts regional compression on one single chamber<sup>168</sup>.

Diagnosis of tamponade is clinical and is based on the history and physical evaluation of symptoms such as tachycardia, increased venous pressure, arterial hypotension, and paradoxical arterial pulse.

### 4.3. Constrictive pericarditis

Constrictive pericarditis should be suspected in symptomatic patients with dyspnea upon exertion and/or fatigue associated with diastolic dysfunction and ascites that is disproportionate to lower limb edema. In such cases, the jugular venous pulse exhibits a prominent "y" descent and Kussmaul's sign. Additionally, 33% of the cases exhibit a paradoxical arterial pulse.

Transient forms of constrictive-effusive pericarditis (constriction without considerable pericardial wall thickening, usually associated with effusion) can occur within the context of acute pericarditis; these occur more frequently in association with tuberculosis, malignant neoplasms, and hemopericardium.

### 4.4. Laboratory markers

### 4.4.1. Markers of disease activity

### a) Markers of myocardial necrosis:

High levels of myocardial markers are found in patients with acute pericarditis. Troponin I (TnI) is more frequently elevated when compared to CK-MB because it may be due to peripheral myocarditis rather than viral infection<sup>176,177</sup>. A retrospective study assessed 55 patients with acute pericarditis and found that TnI was elevated in 27% of the cases<sup>178</sup>. A small study suggested that TnI was expressed on the second day after symptom onset and that TnI levels remained high for longer times than CK-MB levels<sup>177</sup>. Increased TnI is a marker for associated myocardial impairment (myopericarditis).

### b) Markers of inflammatory activity:

Markers of acute inflammatory activity, such as ESR, leukocytosis, and CRP, are elevated in approximately 75% of patients, and normal levels of these markers at the initial assessment do not rule out a diagnosis of pericarditis, especially in patients who use non-steroidal anti-inflammatory agents or have immune affections. The levels of acute phase markers generally return to normal after two weeks; persistent elevation indicates a need for long-term anti-inflammatory treatment and a higher risk for pericarditis recurrence<sup>179</sup>. Serial CRP measurements are helpful in diagnoses of acute pericarditis and in assessments of response to treatment.

### c) BNP / NT-proBNP:

The levels of B-type natriuretic peptide (BNP) and N-terminal pro-BNP (NT-proBNP) might be elevated in pericardial disease<sup>180,181</sup>. However, there is not sufficient evidence to justify the routine use of these markers in the diagnosis of acute pericarditis.

### 4.4.2. Markers for etiological diagnosis

A serological assessment to investigate causal factors must include a measurement of thyroid hormones, rheumatologic tests, kidney function tests, and blood cultures if bacterial infection is suspected. Viral analysis via blood serological testing should not be performed because, those not correlate with the pericardial findings. In the presence of significant pericardial effusion, histological and immunohistochemical assessments of the pericardial tissue and fluid must be performed for tuberculosis (adenosine deaminase), neoplasms, viruses, and other factors to significantly increase the likelihood of an etiologic diagnosis<sup>182</sup>. In idiopathic recurrent acute pericarditis, low titers of antinuclear antibodies are a common finding and indicate a possible autoimmune pathogenic mechanism<sup>183</sup>.

Table 22 summarizes the main indications for the use of laboratory markers in pericarditis.

# Table 22 – Indications for the use of laboratory markers in pericarditis

Recommendation class	Indications	Evidence level
Class I	Measurement of CRP for diagnosis and follow-up in acute pericarditis	В
Class I	Measurement of thyroid hormones, autoantibodies, and assessment of the kidney function for etiologic assessment in acute pericarditis	С
Class IIa	Troponin measurement for diagnosis of acute pericarditis	С
Class IIb	CK-MB measurement for diagnosis of acute pericarditis	С
Class IIb	Measurement of BNP/NTproBNP to help in the differential diagnosis between constrictive pericarditis and restrictive cardiomyopathy	С
Class III	Measurement of BNP/NTproBNP for diagnosis of acute pericarditis	С

### 4.5. Electrocardiogram

The range of electrocardiographic alterations is quite wide in pericarditis (table 23) and includes abnormalities of the PR and ST segments and rhythm that vary according to the stage of pericarditis. ECG might be normal in up to 6% of cases<sup>184</sup>.

In acute pericarditis, the electrocardiographic alterations evolve over the following four stages<sup>185</sup>:

<u>Stage 1:</u> diffuse concave upward elevation of segment ST, except in leads aVR and V1, in which it is depressed; peaked T waves with mildly increased amplitude; depression of segment PR, except for lead aVR, in which it is elevated. These alterations are observed in more than 80% of cases<sup>186,187</sup>.

<u>Stage 2</u>: return of ST and PR segments to baseline and flattening of the T waves.

<u>Stage 3</u>: diffuse inversion of T waves that simulates myocardial ischemia.

<u>Stage 4</u>: return of T waves to baseline, which might occur several weeks or months after the onset.

Rhythm alterations can occur at any stage and can range from sinus tachycardia to various atrial arrhythmias<sup>188</sup>.

Low QRS amplitude denotes pericardial effusion; this improves after pericardiocentesis<sup>189,190</sup>. Alternations in QRS morphology or amplitude denote pericarditis that is associated with a large pericardial effusion and signs of cardiac tamponade<sup>191</sup>.

The main differential diagnoses suggested by electrocardiographic alterations are acute myocardial infarction, pulmonary thromboembolism, presence of dyskinetic areas, and early repolarization<sup>192</sup>.

Differentiation between pericarditis and early repolarization might be established by estimating the ratio of the ST segment onset amplitude to the T wave amplitude (ST/T) in the lead V6. A pericarditis diagnosis is established when the ST/T ratio is equal to or greater than 0.25  $^{193}$ .

The predominant findings in chronic pericarditis are inverted T waves and low QRS amplitude  $^{194}\!\!$ 

Table 23: Indication of electrocardiogram in pericarditis		
Recommendation class	Indication	Evidence level
Class I	Electrocardiogram for diagnosis of acute pericarditis	С

### 4.6. Radiography

Usually, chest radiographs are normal in acute pericarditis cases. Cardiomegaly occurs only when the fluid volume in the pericardial sac is greater than 200 ml. Progressive increases in pericardial effusion, as in cardiac tamponade, result in a globular shaped heart on the chest radiograph<sup>195</sup>.

Some studies show that an increased heart silhouette on chest radiographs has moderate sensitivity (70%) but low specificity (41%) for diagnoses of pericardial effusion. There are no studies that assess the sensitivity and specificity of radiography in the diagnosis of pericarditis, but considering that in most cases, pericarditis is not accompanied by pericardial effusion and that this disease has no other specific changes, a diagnosis of pericarditis cannot be established solely on the basis of radiological data<sup>196</sup>.

The presence of pericardial calcification, which is easily visualized on chest radiographs, strongly suggests a diagnosis of constrictive pericarditis in patients with heart failure. However, this appears in only 25% of constrictive pericarditis cases (Table 24)<sup>197</sup>.

Table 24 – Indications for the use of chest radiographs in pericardial disorders

Recommendation class	Indication	Evidence level
Class I	Chest radiograph as a complementary diagnostic resource when pericardial disorders are suspected	С

### 4.7. Echocardiogram

Echocardiography is a very useful tool for the diagnosis of pericardial diseases as well as the prognosis and follow-up evaluations of responses to treatment. It has also been used as a guide during pericardial effusion drainage.

As a rule, the echocardiographic findings in acute pericarditis involve pericardial thickening and effusion. However, some cases of acute pericarditis might not exhibit any echocardiographic alterations (e.g. the so-called "acute dry pericarditis").

### 4.7.1. Pericardial effusion

Two-dimensional echocardiography permits semiquantitative assessments of pericardial effusions and hemodynamic repercussions. Small effusions are defined as those that are < 10 mm in size on M-mode and are only visualized behind the left ventricle. Moderate effusions are those that range in size from 10 to 20 mm and extend around the entire heart. Finally, large effusions are defined as echo-free areas > 20 mm<sup>198</sup>. Small effusions are usually only visible behind the left ventricle, whereas the effusions large enough to cause cardiac tamponade can be visualized around the entire heart. The echocardiogram might provide etiological information because it can characterize the nature of the fluid (transudate or exudate) and identify the presence of fibrin (as in tuberculosis), calcium, clots and masses that are suggestive of tumors or cysts; thus, the echocardiogram permits inferences about the etiological diagnosis.

All possible sections of the pericardium must be assessed. When constrictive pericarditis is suspected, the pericardial thickness must be measured; a thickness > three mm on a transesophageal echocardiogram (TEE) indicates a thickened pericardium with sensitivity and specificity rates of 95% and 86%, respectively.

### 4.7.2. Cardiac tamponade

The usual echocardiographic findings associated with the clinical signs of cardiac tamponade include the dilation of the vena cava with little respiratory variation and diastolic collapse of the free wall of the right ventricle, right atrium, left atrium, and more rarely, the left ventricle. Right atrial collapse is the most sensitive indicator of cardiac tamponade, whereas a right ventricular collapse that lasting for more than one-third of the diastole is the most specific sign. Doppler echocardiograms show increased tricuspid and reduced mitral flow on inspiration and increased mitral flow up to 25% and reduced tricuspid flow on expiration. The findings from Doppler echocardiograms merely represent the echocardiographic expression of a paradoxical pulse.

### 4.7.3 Constrictive pericarditis

Up to 80% of the cases might exhibit pericardial thickening. However, this is not always detectable on echocardiography, including TEE, and thus other diagnostic methods such as MRI or computed tomography (CT) might be indicated.

The usual findings in pericardial constriction include abnormal motion of the ventricular septum, moderate restrictive flow increases in both atria, and respiratory variations greater than 25% of the mitral flow velocity. These variations are not pathognomonic of pericarditis but also occur in respiratory diseases (chronic obstructive pulmonary disease). However, in respiratory diseases the respiratory variation of the superior vena cava flow is much greater than in pericarditis.

Another useful finding for the diagnosis of constrictive pericarditis, and more particularly to distinguish it from restrictive syndromes, is the presence of e' wave normal velocity on tissue Doppler (> 8 cm/s), which is lacking in restrictive heart disease. It must be stressed that, in cases of pericardial disease, the septal rather than the lateral e' wave must be used, due to the possible influence of the pericardial thickening/effusion on the left ventricular free wall. Additionally, calcification of the mitral ring might reduce the septal e' wave199. The linear correlation between the E/E' index and the left atrial pressure, which is useful to assess filling pressures in cardiomyopathies, is inverted in constrictive pericarditis (annulus paradoxus). The systemic venous return does not increase with inspiration.

The indications for transthoracic echocardiography in pericarditis are described in Table 25.

Table 25 – Indications for the use of echocardiogram in pericarditis

Recommendation class	Indication	Evidence level
Class I	Doppler echocardiogram for diagnosis of pericardial disorders	В
Doppler echocardiogran Class I monitoring pericardiocen in pericardial disorder		В
Class I	Doppler echocardiogram for monitoring of pericardial disorders	С

### 4.8. Cardiac computed tomography (CT)

In acute pericarditis, cardiac CT might show uniform pericardial thickening, pericardial effusion, and some early enhancement of the intravenous contrast agent. The pericardial effusion might be loculated and exhibit septa; eventual observations of gas indicate the presence of microorganisms. The septa also exhibit contrast uptake. The effusion density must be investigated because it is low in transudates (0-10 HU) and high in exudates, hemorrhage, and neoplasms<sup>200</sup>.

In constrictive pericarditis, cardiac CT can identify pericardial thickening and/or calcification<sup>201</sup>. The normal pericardial thickness is less than two mm and is only properly identified when there is fatty tissue around the pericardium. Thickening can have diffuse or localized effects on the pericardium<sup>202,203</sup>. Cardiac constriction induced by a thickened pericardium gives the heart a narrow tubular shape. A sulcus is formed when constriction predominates in the fossa ovalis. The atria and vena cava are distended and pericardial effusion and ascites might be observed.

In neoplastic pericarditis, masses in the pericardium, infiltration of the adjacent tissues, impairment of the ventricular margins, and thickened septa that exhibit contrast uptake might be identified in addition to pericardial effusion and leaflet thickening.

Table 26 summarizes the main indications for cardiac CT in pericarditis.

Table 26 – Indications	s for cardiad	: CT in	pericarditis
------------------------	---------------	---------	--------------

Recommendation class	Indications	Evidence level	
Class IIa Acute pericarditis (acute infarction-like presentation, or associated with acute or subacute viral infection; < 3 months)		В	
Class IIa	Chronic pericarditis > 3 months	С	
Class IIa	Constrictive pericarditis with suspected association with pericardial calcification		
Class IIb	Constrictive pericarditis without suspected association with pericardial calcification	С	

### 4.9. Magnetic resonance imaging (MRI)

MRI is indicated in the diagnostic assessment of acute and chronic pericarditis (Table 27). It permits quantification of the degree of pericardial thickness and the volume of pericardial effusion. Additionally, the late enhancement technique permits identification of the signs suggestive of myopericardial inflammatory injury<sup>168</sup>.

#### Table 27: Indications for the use of MRI in pericarditis

Recommendation class	Indications	Evidence level
Class Ila	Acute pericarditis (acute infarction-like presentation, or associated with acute or subacute viral infection; < 3 months)	В
Class IIa	Chronic pericarditis > 3 months	В
Class IIa	Constrictive pericarditis with suspected association with pericardial calcification	В
Class Ila	Constrictive pericarditis without suspected association with pericardial calcification	С

### 4.10. Nuclear medicine

Among the main applications of nuclear medicine for the non-invasive diagnosis of pericarditis, the following stand out: differential diagnosis in patients with chest pain and electrocardiographic changes but without characteristic enzymatic curves, especially when MRI is not available or is contraindicated; diagnosis of pericarditis by active tuberculosis (new evidence indicates the use of [<sup>18</sup>F]fluorodeoxyglucosepositron emission tomography, FDG-PET); diagnosis of pericarditis in patients with systemic diseases such as meningitis, pneumococcal sepsis, rheumatoid arthritis, and systemic lupus erythematosus; monitoring of patients with chemotherapy or radiotherapy-induced pericarditis; and the clinical suspicion of pericarditis with diagnostic uncertainty after echocardiogram and MRI<sup>204,205</sup>.

#### 4.11. Pericardiocentesis and pericardial biopsy

Pericardiocentesis is an invasive procedure used for diagnostic and therapeutic purposes. It is indicated as a life-saving treatment in cardiac tamponade.<sup>168,195</sup> Pericardiocentesis is further indicated when there is clinical suspicion of post-traumatic hemopericardium, bacterial pericarditis or neoplastic pericarditis (Table 28)<sup>206</sup>.

In cases of significant but asymptomatic pericardial effusion (> 20 mm at diastole on echocardiogram), pericardiocentesis is indicated for diagnostic assessment and in response to the possibility of sudden progression into cardiac tamponade<sup>207</sup>.

Pericardiocentesis may be performed at the patient bedside under local anesthesia or in a cat lab via radioscopy. Although the access point may be transthoracic, median or subxyphoid, the latter provides limited exposure to the pericardium, which result in a low success rate<sup>208</sup>. The pericardial puncture needle must be guided by electrocardiographic monitoring or by imaging methods. Echocardiogram-guided pericardiocentesis carries a lower risk of complications and a higher rate of success. Additionally, saline injection permits localization of the needle during the procedure<sup>209</sup>. Once the catheter is introduced, the pericardial cavity pressure must be measured and the fluid aspirated. Relief of symptoms should ensue immediately.

In cases of constrictive-effusive pericarditis, the right atrial pressure remains high after the reduction of the intrapericardial pressure to normal levels in response to pericardial effusion drainage<sup>210</sup>. The pericardial fluid must be subjected to a cytological analysis, a microbiological culture, an investigation of neoplastic cells, a PCR-mediated viral analysis, and measurements of adenosine deaminase according to the suspected etiology (viral, bacterial, tuberculous, fungal or neoplastic). Aortic dissection is an absolute contraindication of pericardiocentesis; relative contraindications include clotting disorders, anticoagulation, platelet counts below 50,000/mm<sup>3</sup>, and small, posterior or loculated effusions.

To increase the diagnostic sensitivity of pericardiocentesis, new diagnostic and therapeutic strategies such as video pericardioscopy, which allows for large pericardial excision and wider exposure of the pericardial cavity, were developed<sup>211</sup>.

Furthermore, pericardial biopsy is indicated in the diagnostic investigation of patients with persistent pericarditis that is refractory to clinical treatment and lacks a definitive diagnosis. Biopsy might play an adjuvant role in therapeutic pericardial drainage for recurrent cardiac tamponade or large effusions that present with significant clinical symptoms.

Pericardial biopsy can also be performed by pericardioscopy, which indicates the sites for sample collection<sup>212,213</sup>. Pericardial biopsy was shown to improve diagnostic accuracy for pericarditis due to neoplastic disease, tuberculosis and bacterial infection<sup>214,215</sup>.

The presence of pericardial effusion favors biopsy via pericardioscopy and improves the likelihood of diagnosis, compared to pericarditis without associated pericardial effusion. The specimens must be subjected to histological (two fragments) and immunohistochemical (two fragments) analysis, as well as viral analysis by PCR (four to six fragments), which affords greater viral detection capability than viral analysis of the pericardial effusion fluid<sup>216-218</sup>.

Figure 4 represents a flowchart of the approach to pericardial effusion and the indications for pericardiocentesis and pericardial biopsy.

### Table 28 – Indications for the use of pericardiocentesis with pericardial biopsy

Recommendation Indications		Evidence level	
Class I	When tuberculosis, neoplasms, bacterial, or fungal etiology is suspected	В	
Class I	Associated with video pericardioscopy to increase the diagnostic sensitivity	В	
Class Ila	Class IIa In the diagnosis of significant but asymptomatic pericardial effusion		

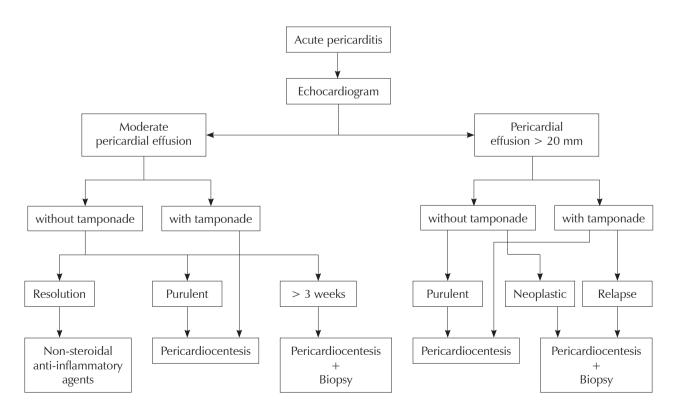

Figure 4 - Flowchart of indications for the use of pericardiocentesis and pericardial biopsy

### 4.12. Histological analysis

The histological status can be classified according to etiologic categories. In this regard, tuberculosis is the most frequent cause of pericarditis. It is believed that some viruses induce self-limited pericarditis. In cases with considerable inflammation, there is an exuberant proliferation of reactive mesothelial cells with nuclear atypia, which require a differential diagnosis from neoplastic infiltration. Immunohistochemistry is useful because it achieves differentiation with markers for epithelial and mesothelial cells<sup>212,219</sup>.

**Fibrinous pericarditis** – characterized by variable degrees of thickness due to edema, mild inflammatory infiltrates, and surface fibrin with collagen thickness and granulation tissue in more chronic cases. Occasionally, there is an exuberant proliferation of mesothelial cells.

**Fibrinous purulent pericarditis** – characterized by neutrophilic infiltrates, which sometimes form abscesses among fibrin and cell remnants on the serous surface. The etiological agent is frequently found.

**Unspecific chronic pericarditis** – characterized by lymphohistiocytic infiltrates that are associated with variable degrees of fibrosis. It is believed to be associated with viral infections.

**Hemorrhagic pericarditis** – is associated with acute pericarditis and exhibits significant hemorrhage. The main causes are tuberculosis, neoplastic infiltration and heart surgery.

**Granulomatous pericarditis** – The main causal agent is tuberculosis but atypical mycobacteria and fungi such as Histoplasma and Candida must also be considered. Caseous necrosis is common in tuberculosis and can evolve to constrictive pericarditis.

**Constrictive pericarditis** –results from scars induced by previous pericarditis. It is characterized by considerable fibrous thickening and adherences between the visceral and parietal leaflets. Extensive calcification or plaques of calcification are occasionally present.

**Post-myocardial infarction pericarditis and Dressler's syndrome** – proximity to necrotic myocardium might trigger post-myocardial infarction pericardial inflammation. When this process occurs at a later timepoint, it is called Dressler's syndrome. The histologic appearance corresponds to unspecific chronic pericarditis.

Table 29 summarizes the indications for the use of immunohistochemistry in the diagnosis of pericarditis.

#### Table 29 – Indications for immunohistochemistry in the diagnosis of pericarditis

Recommendation class	Indications	Evidence level
Class IIa	Immunohistochemistry with class I and II HLA-DR in the diagnostic investigation of epimyocardial and pericardial inflammation	В
Class IIa	Immunohistochemistry to investigate and count epimyocardial and pericardial T and B lymphocyte and macrophage infiltrates	В

### 5. Treatment

Hospitalization is desirable in most cases of pericarditis to investigate the etiology, monitor the signs and symptoms of cardiac tamponade, and begin a non-steroidal antiinflammatory drug (NSAID) and symptomatic treatment regimen. NSAIDs are the primary treatment drugs; ibuprofen is the most widely used because it seldom exhibits side effects and induces favorable effects on the coronary flow when used in high doses.

Treatment with systemic corticosteroids must be restricted to connective tissue disorders, autoimmune diseases and uremic pericarditis. Intrapericardial application of corticosteroids bypasses the systemic side effects, is highly effective in the withdrawal of prednisone, ibuprofen and colchicine<sup>220,221</sup>, and should be introduced early. Recovering patients should be monitored for possible recurrence or constriction.

Heparin is recommended under close supervision in cases that require anticoagulants.

### 5.1. Non-steroidal anti-inflammatory agents and colchicine

NSAIDs are the pharmacological agents of choice for the treatment of idiopathic and viral pericarditis. Treatment is administered mainly to relieve pain and resolve inflammation<sup>222,223</sup>.

NSAIDs must be administered in anti-inflammatory doses; for example, acetylsalicylic acid (ASA) at 500 to 750 mg every six or eight hours over seven to 10 days, followed by a gradual reduction of 500 mg per week over three weeks; ibuprofen at 400 to 800 mg every six to eight hours over 14 days; or indomethacin at 75 to 150 mg/day. Indomethacin should be avoided in cases of post-myocardial infarction pericarditis because it impairs healing of the infarcted area<sup>224,225</sup>.

The normal length of NSAID treatment is approximately 14 days and can be monitored using serum levels of CRP as a marker of inflammatory activity. Tapering off of NSAID therapy must be gradual and slow to decrease the odds of recurrence<sup>226</sup>. All patients must use proton-pump inhibitors (PPI) to protect the gastric mucosa.

Colchicine was shown to be effective as an adjuvant treatment for pain relief and prevention of recurrence after an 18-month follow-up in acute pericarditis cases <sup>220,227</sup>. It is used in doses of 0.5 mg, given every 12 or 24 hours to patients who weigh less than 70 kg, for three months after the first event and six months in cases of recurrent pericarditis<sup>228,229</sup>. According to some studies, in more severe and recurrent forms, colchicine should be given for 12 to 24 months after the last event, followed by a gradual withdrawal<sup>230,231</sup>.

The main adverse effect of colchicine is diarrhea, which affects approximately 8% of patients. Less frequent effects are associated with hepatotoxicity, myotoxicity and bone marrow suppression. Thus, colchicine should be avoided in patients with severe kidney failure, liver dysfunction, blood disorders and gastrointestinal motility disorders<sup>232-234</sup>.

### 5.2. Immunosuppression

The use of corticosteroids to suppress inflammation usually induces a dramatic improvement of the clinical state and inflammatory response in pericarditis. Nevertheless, the following clinical and physiopathological features that limit the clinical efficacy of these agents must be taken into consideration: treatment with corticosteroids favors the recurrence of pericarditis and A possible explanation is that some recurrences may be provoked by acute or chronic viral infections, and corticosteroids could promote viral replication, or through the phenomenon of autoimmune recurrence; the cause of pericarditis should be identified to predict the response to treatment and determine the treatment regimen; and when viral pericarditis is suspected, viral presence should be ruled out through an analysis of the pericardial fluid and endopericardial biopsy before administering corticosteroids<sup>235</sup>.

Corticosteroids are indicated for the treatment of idiopathic acute pericarditis cases that do not respond to non-steroidal anti-inflammatory agents and colchicine. This indication also applies to cases of pericarditis due to autoimmune disease, connective tissue diseases or uremia. The recommended dose is one mg/kg body weight over a two to four week period. To avoid autoimmune recurrences and consequent reactivation of pericarditis, corticosteroids should be tapered off slowly and colchicine should be given at a dosage of one mg/day<sup>168,228</sup>.

Intrapericardial corticosteroid use was shown to induce considerable clinical improvement and low recurrence rates of pericarditis after a one-year follow-up period. The advantage of this route of administration is that bypasses the side effects of systemic corticosteroid administration and prevents the recurrence of pericarditis. The therapeutic regimen for this purpose involves the use of triamcinolone, 300 mg every 12 hours in combination with colchicine, over a six month period. All patients were subjected to pericardial and epimyocardial biopsies to investigate the state of inflammation and rule out viral infection or other etiological agents. The limitations of this procedure derive from its invasive nature<sup>221,236</sup>.

The first feature that requires attention in recurrent pericarditis cases is the investigation of the possible causal factor, which may include an inadequate therapeutic regimen, inadequate dosing, rapid withdrawal from corticosteroids, viral replication due to corticosteroid use, reinfection, and the reactivation of autoimmune or connective tissue disease. If none of those factors are identified, corticosteroids can be used in patients who present with frequent crises and severely impaired clinical conditions. Thus, prednisone at a dose of 1-1.5 mg/kg is recommended over a four week period with a slow taper off over three months. In patients with frequent recurrences, azathioprine at a dose of 75-100 mg/day or cyclophosphamide might be combined. Additionally, colchicine must be included in the therapeutic regimen to reduce the odds of recurrence<sup>206,237</sup>.

The use of low doses of prednisone (0.2 - 0.5 mg/kg/day) over four weeks) exhibited the same therapeutic efficacy a dose of one mg/kg/day with lower incidences of side effects<sup>238</sup>.

### 5.3. Antiviral therapy

Viral pericarditis can be induced by several viral species. Diagnosis is established after a positive viral assessment in the epimyocardial and pericardial tissue, as well as in the pericardial fluid. The aim of antiviral therapy is not only to induce the improvement of symptoms and remission of disease but also to avoid disease recurrence. Several antiviral regimens are currently being tested. These include the use of hyperimmunoglobulin (four ml/kg on days zero, four, and eight; two ml/kg on days 12 and 16) to treat CMV-induced pericarditis, interferon-a (2.5 millions IU/m2, per subcutaneous route, over three weeks) for Coxsackie B-induced pericarditis, and intravenous immunoglobulin (10 g on days one and three) for adenovirus and parvovirus B19-induced pericarditis. Although the rationale for the use of immunoglobulin is the same as for viral myocarditis, randomized trials are still needed to establish the efficacy of this therapeutic strategy<sup>239,240</sup>.

Table 30 – Indications for the use of anti-inflammatory,
immunosuppressant and antiviral therapies in pericarditis

Recommendation class	Indications	
	anti-inflammatory in acute pericarditis	
Class I	Aspirin or ibuprofen in 14 days for the treatment of acute pericarditis	А
Class I	Colchicine in 3 months for the treatment of acute pericarditis and 6 months for the treatment of recurrent pericarditis	A
Im	munosuppression in acute pericarditis	
Class I	Prednisone in cases non-responsive to NSAIDs and colchicine in the absence of infection by viruses or other agents confirmed by epimyocardial and pericardial biopsy	В
Class I	Prednisone in the absence of infection by viruses or other agents confirmed by epimyocardial and pericardial biopsy in the following clinical situations: autoimmune pericarditis, connective tissue diseases, or uremic pericarditis	В
Class IIa	Prednisone in patients with recurrent pericarditis without identified causal factor in the absence of infection by viruses or other agents confirmed by epimyocardial and pericardial biopsy	С
Class IIa	Azathioprine in patients with recurrent pericarditis despite use of prednisone	В
Class IIb	Triamcinolone per intrapericardial route in auto-reactive pericarditis in the absence of infection by viruses or other agents confirmed by epimyocardial and pericardial biopsy	В
	Antiviral agents in acute pericarditis	
Class IIb	Use of immunoglobulin in viral pericarditis	С

#### 5.4. Treatment of cardiac tamponade

Cardiac tamponade is treated by pericardial drainage to reduce intrapericardial pressure and thus improve the patient hemodynamic condition. A rapid crystalloid infusion might be indicated to improve perfusion and stabilize the patient hemodynamic state prior to pericardial drainage, whereas amines or atropine are used when bradycardia is present.

Pericardial drainage might be performed by percutaneous puncture and catheter placement, open surgical drainage with or without pericardiectomy (pericardial window), or video-assisted pericardioscopy<sup>241</sup>. Pericardiocentesis with a catheter must be guided by echocardiography, which permits identification of the best site and pressure angle, thus reducing the risk of complications and increasing the rate of success<sup>242</sup>. Catheter drainage might occur over a few days, and the catheter should not be removed until the drainage rate is below 20 - 30 ml/24 hours.

The advantage of surgical drainage is that it permits the performance of a pericardial biopsy. It is recommended in cases of effusion relapse following catheter drainage as well as for clots or effusion that are located in sites not accessible by the percutaneous route<sup>197</sup>.

#### 5.5. Surgical treatment of pericardial diseases

Pericardial constriction syndrome is treated by pericardial excision. Pericardial resection can be a technical challenge due to the presence of dense adherences and calcifications that might penetrate into the myocardium. In most centers, the procedure is performed through a median sternotomy and might eventually require extracorporeal circulation<sup>243</sup>. The aim of this procedure is to rid the ventricles of the densely adhered pericardium. Special attention must be given in cases with epicardial coronary vessel dissection. The goal is to resect the pericardium from phrenic nerve to phrenic nerve and posteriorly around the entry of the vena cava and pulmonary veins. Although a complete resection will restore the pressurevolume curve<sup>244</sup>, it is not possible in all cases, particularly in cases of constrictive radiation-induced pericarditis. The surgical mortality may be as high as 10 to 20%245,246. Long-term survival is lower in patients with a history of previous heart surgery, especially those with constrictive radiation-induced pericarditis<sup>247,248</sup>.

Table 31 summarizes the indications for the use of surgical treatment for pericardial diseases.

Table 31 – Indications for the use of surgical treatment in pericardial diseases

Recommendation class	Indications	Evidence level
Class I	Pericardiocentesis or open pericardial drainage in patients with cardiac tamponade	С
Class I	Pericardiectomy in patients with symptomatic constrictive pericarditis refractory to clinical treatment	С
Class IIa Pericardial window in recurrent pericardial effusion		С

### 6. Special situations

### 6.1. Chronic kidney disease

Severe chronic kidney disease (CKD) is a common cause of pericardial disease, including pericarditis and pericardial effusion.

Several factors contribute to the development of pericardial diseases under this condition, which are generally described as two forms, uremic and dialysis-associated pericarditis<sup>249</sup>.

Uremic pericarditis occurs in approximately 10% of patients before or immediately after the onset of dialysis<sup>250</sup>. The pathophysiology is poorly understood and seemingly does not bear any relationship to the underlying cause of CKD (except for systemic lupus erythematosus and scleroderma), although it is related to urea concentrations. Generally, it is easily resolved with continued dialysis therapy.

Dialysis-associated pericarditis occurs in approximately 15% of the patients who undergo hemodialysis and less often among patients who undergo peritoneal dialysis. It is mainly associated with hypervolemia and inappropriate dialysis; therefore, fluid correction and adequate dialysis are of paramount importance<sup>251</sup>.

The clinical and laboratory manifestations are similar to those of non-uremic patients with similar pericardial diseases, except for chest pain, which occurs less often in individuals with terminal CKD, and the lack of electrocardiographic alterations that are typical of acute pericarditis due to the absence of myocardial inflammation<sup>252,253</sup>.

Most patients respond promptly to dialysis and the pericarditis is resolved in approximately one to two weeks<sup>1</sup>. Pain and inflammation can be managed with NSAIDs or corticosteroids, both of which are less effective in patients who are refractory to dialysis. In such cases, colchicine has shown some benefit<sup>255</sup>. The use of heparin during dialysis treatment should be controlled. Uremic pericarditis seldom progresses into pericardial constriction.

Patients who progress into pericardial tamponade or develop symptomatic volume-persistent pericardial effusion should be treated by pericardiocentesis combined with intrapericardial corticosteroid instillation (triamcinolone 50 mg every six hours over three days)<sup>256</sup>. Pericardiectomy is indicated for cases of recurrent pericarditis with persistent pain that is refractory to anti-inflammatory treatments<sup>257</sup>.

### 6.2. Postpericardiotomy syndrome

Postpericardiotomy syndrome (PPS) occurs in approximately 10 to 15% of the patients who are subjected to surgical heart and/or pericardial trauma and can occur days or even months after the trauma (80% within the first month)<sup>258</sup>. PPS is thought to have a mixed pathophysiology, in which surgical trauma causes primary inflammation, followed by the development of an autoimmune response (heart anti-sarcolemma antibodies)<sup>259</sup>.

The vast majority of patients exhibit pleuro-pericardial involvement, such as a fever that appears after the first postoperative week (without evidence of systemic or focal infection), pleuritic chest pain, and a new pleural effusion or aggravation of a pre-existing effusion. Less frequent findings include pericardial friction rub (one-third of patients) and typical electrocardiographic alterations<sup>260</sup>. Progression into pericardial tamponade or constrictive pericarditis is less common, but hospitalization is usually of longer duration in PPS cases, and PPS is associated with early recurrence and hospital readmission.

The use of aminocaproic acid (valvular or combined coronary and valvular surgery) during surgery has been reported as a predisposing factor for PPS. A recent study found that female gender and pleural incision behave as independent risk factors<sup>261</sup>.

Primary prevention with short courses of colchicine treatment seems to be particularly useful<sup>262</sup>, whereas there is no evidence to support the use of methylprednisolone or acetylsalicylic acid<sup>260</sup>.

Treatment of acute PPS is similar to that of acute pericarditis and includes the use of non-steroidal anti-inflammatory agents and colchicine over weeks or months until the effusion is resolved; colchicine is also indicated for recurrences<sup>229,263</sup>. The alternatives described for refractory cases include oral corticosteroids (three to six months) or pericardiocentesis with an intrapericardial instillation of triamcinolone.

### 6.3. Neoplasms and radiotherapy

### 6.3.1. Neoplasms

Pericardial effusion is a severe complication of malignant tumors. Metastatic disease is much more common than primary tumors, and the most common cause is lung cancer, followed by breast cancer, melanoma, lymphoma, and leukemia<sup>264</sup>.

The clinical course is usually benign. Symptomatic cases can exhibit complaints that range from chest pain and dyspnea to a severe progression into cardiac tamponade<sup>265</sup>. Very often, the differential diagnosis of effusion is difficult; therefore, a definitive diagnosis is based on a cytological analysis of the pericardial fluid.

Therapeutic options for the immediate relief of symptoms are percutaneous or surgical drainage. Several strategies have been suggested to prevent recurrence, including local sclerosis, pericardial window, systemic and/or local chemotherapy, and radiotherapy<sup>266</sup>. Intrapericardial sclerosis with bleomycin was shown to have modest benefits when compared to pericardial drainage alone<sup>267</sup>. Surgical drainage seems to be the best option for lung adenocarcinoma metastases<sup>268</sup>.

### 6.3.2. Radiation-induced pericarditis

Radiation-induced pericarditis can occur acutely during radiotherapy treatment or several years after the end of therapy. Patients may exhibit few symptoms, or clinical manifestations might be masked by the underlying neoplastic disease. Effusions might be hemorrhagic or serous, and can progress with formations of adherences and constriction. Pericarditis must be treated in a conservative manner in asymptomatic cases. Pericardiocentesis is indicated to facilitate a diagnosis and for patients with cardiac tamponade. Pericardiectomy is indicated for patients who progress into pericardial constriction; the surgical mortality rate is high, whereas the five-year survival is low<sup>269</sup>.

### 6.4. Tuberculous pericarditis

Tuberculous pericarditis (TBP) occurs in 1-4% of the individuals affected by pulmonary tuberculosis (TB)<sup>270,271</sup>; TB accounts for 7% of cardiac tamponade cases<sup>171</sup>.

TBP exhibits four stages of progression: dry, effusive, absorptive and constrictive<sup>272</sup>. The mortality rate of untreated

TBP is approximately 85%. Pericardial constriction occurs in approximately 30 - 50% of cases<sup>273</sup>.

The clinical presentation of TBP is quite variable and may include acute pericarditis with or without effusion, silent cardiac tamponade, persistent fever, acute, subacute, effusive, or chronic constrictive pericarditis, and pericardial calcification<sup>274</sup>.

Although the onset of TBP is insidious, it can also begin suddenly and dramatically in 20 - 25% of cases<sup>271</sup>. Echocardiogram is the best method to confirm the presence of a pericardial effusion. Diagnosis is established upon the identification of *Mycobacterium tuberculosis* in the pericardial fluid and/or tissue and/or the presence of caseous granulomas in the pericardium.

In TBP, the pericardial fluid has a high protein concentration and highly variable leukocyte counts (from 700 to 54,000 cells/ ml). The findings are unspecific and the bacillus is found on direct examination in only 40 to 60% of the patients subjected to pericardiocentesis<sup>275</sup>. The specificity of the tuberculin test also exhibits poor predictability in areas of high TB incidence. The skin tuberculin test yields false-negative results in 25-33% of patients and false-positive results in 30-40% of elderly patients<sup>276</sup>.

Pericardial fluid culture has a modest sensitivity rate and a specificity rate of 100% <sup>277</sup>. Increased adenosine deaminase (ADA) activity levels and interferon-c concentrations in the pericardial fluid have high diagnostic sensitivities and specificities <sup>278</sup>.

Polymerase chain reaction (PCR) is another method that can detect *Mycobacterium tuberculosis* in the pericardial fluid, as it is able to quickly identify mycobacterial DNA in the pericardial fluid<sup>279</sup>.

The interferon- $\gamma$  test (IGT) is approved for use in peripheral blood but not in other fluids such as the pleural and pericardial fluids. It is not known whether IGT of the pericardial fluid has significant advantages over ADA.

Perimyocardial TB involvement is also associated with high anti-myosin and anti-myolemmal antibody titers<sup>280</sup>.

Pericardial biopsy permits fast diagnosis and exhibits higher sensitivity than pericardiocentesis (100% vs. 33%). The mortality associated with this type of biopsy, as reported in studies with a rigid endoscope, was 2.1%<sup>281</sup> and 3.5%<sup>282</sup>; mortality was due to anesthetic induction in patients with very large pericardial effusion volumes.

### 6.4.1. Treatment

Several combinations of anti-TB drugs with different treatment durations (6, 9 and 12 months) have been used<sup>283</sup>. Only patients with confirmed or highly probable TBP must be treated. Attempts to prevent constriction in chronic pericardial effusions of indefinite etiology with anti-TB agents were unsuccessful<sup>284</sup>.

Steroid use remains controversial. A meta-analysis of patients with constrictive-effusive TBP suggests that a combined treatment of anti-TB drugs and steroids might correlate with reduced mortality and a reduced need for pericardiocentesis or pericardiectomy<sup>285,286</sup>. Pericardiectomy

is indicated when constriction develops in spite of the combination therapy.

The pharmacological treatment for all patients with TBP (and other forms of extrapulmonary TB) is comprised of an initial four-drug regimen (Table 32).

# Table 32 – Therapeutic doses and management of tuberculous pericarditis

Medication/ procedure	Dose/indication	
Isoniazid	300 mg PO once daily	
Rifampin	600 mg PO once daily	
Pyrazinamide	15 to 30 mg/kg/day	
Ethambutol	15 to 20 mg/kg PO once daily	
Prednisone	1 – 2 mg/kg/day can be administered simultaneously with anti-TB drugs over 5 to 7 days, with progressive tapering off over 6 to 8 weeks	
Following 2 months	Discontinue 4-drug regimen and maintain 2 drugs (isoniazid and rifampin) to complete 6 months of treatment	
Pericardiectomy	When pericardial constriction and/or tamponade develop in spite of combined therapy	

The initial treatment phase usually involves a daily regimen; the various options are described in table 33<sup>287</sup>.

# Table 33 – Preferential options for the initial treatment of tuberculous pericarditis

Option 1	Daily isoniazid, rifampin, pyrazinamide and ethambutol over 8 weeks, followed by isoniazid and rifampin 5 times per week over 18 weeks. *Selected patients (HIV- negative, negative smear after 2 months of treatment, without cavitary disease) might be given isoniazid and rifampin, or isoniazid and rifapentine once per week.* Consult a TB specialist when patients exhibit symptoms or a positive smear or culture after 3 months of treatment.
Option 2	Daily isoniazid, rifampin, pyrazinamide and ethambutol for 2 weeks, and then twice per week.* Give the same drugs over 6 weeks (by DOT) and then isoniazid and rifampin twice per week over 16 weeks (by DOT). Consult a TB specialist when patients exhibit symptoms or a positive smear or culture after 3 months of treatment.
Option 3	Isoniazid, rifampin, pyrazinamide and ethambutol three times per week* (by DOT) over 6 months.* Consult a TB specialist when patients exhibit symptoms or a positive smear or culture after 3 months of treatment.
Option 4	Daily Isoniazid, rifampin, pyrazinamide and ethambutol for 8 weeks or 5 times per week* (this regimen has evidence level C and must only be used when options 1, 2, and 3 are not available) followed by isoniazid and rifampin daily, five times per week*, or twice per week* over another 31 weeks.

\* All regimens used twice or three times per week must be performed as directly observed therapy (DOT). Adapted from the American Thoracic Society/ Centers for Disease Control/Infectious Diseases Society of America<sup>287</sup>.

### 6.5. Bacteria and fungi

Although purulent pericarditis has high morbidity and mortality rates, it occurs rarely in adults<sup>288</sup>. Predisposing conditions include previously existing pericardial effusive disease, recent heart surgery or recent chest trauma, chronic kidney disease, immunosuppression, alcohol abuse, rheumatoid arthritis, and malignant neoplasms. Fungal etiology is even more rare and usually appears in patients with fungal infections at other sites<sup>289</sup>.

The most common clinical presentation is an acute infectious illness; chest pain and pericardial friction rub are infrequent. Anemia, leukocytosis, electrocardiographic and radiological alterations might be present; however, the echocardiogram is one of the most widely used methods to detect and quantify pericardial effusions. Other diagnostic modalities that can be used are CT and MRI<sup>290</sup>.

Diagnostic suspicion is based on the clinical presentation and presence of pericardial effusion via echocardiogram. Diagnostic confirmation depends on the performance of pericardiocentesis with Gram staining and culture of the pericardial fluid, in addition to investigations of fungi and TB. Gram-positive bacteria are the most prevalent (64.2%), followed by Gram-negative microorganisms (27.7%) and fungi (1.4%)<sup>291,292</sup>.

Treatment includes pericardial drainage by pericardiocentesis and antibiotics. The initial regimen must target staphylococci and can be replaced later according to the culture results. In the case of multiloculated effusions by septa, the use of thrombolytic agents might be considered, particularly streptokinase in three doses of 500,000 IU, administered every 12 hours<sup>293,294</sup>. Pericardial drainage via pericardiectomy is the procedure of choice for persistent and recurrent forms<sup>168</sup>.

The indications for the diagnosis and treatment of purulent pericarditis are described in table 34.

# Table 34 – Indications for the diagnosis and treatment of purulent pericarditis

Recommendation class	Indications	Evidence level
Class I	Diagnostic pericardiocentesis is conducted when purulent pericarditis is suspected	В
Class I	Pericardiotomy for the treatment of purulent pericarditis	В
Class I	Use of antibiotics preferentially guided by the findings on pericardiocentesis, for the treatment of purulent pericarditis	A
Class IIa	Non-steroidal anti-inflammatory for the treatment of purulent pericarditis	В
Class IIa	Colchicine for the treatment of purulent pericarditis	В
Class IIa	Intrapericardial thrombolytic agent for the treatment of purulent pericarditis with multi-loculated pericardial effusion and much fibrin deposition	С
Class Ila	Pericardiectomy for the treatment of the recurrent and persistent forms of purulent pericarditis	В

Recommendation class	Indications	Evidence level
Class Ila	Oral corticosteroids in the treatment of persistent forms of purulent pericarditis to attenuate the symptoms	С
Class IIb Corticosteroids in the treatment of purulent pericarditis		С

### 6.6. Autoimmune diseases

Systemic autoimmune processes can induce pericarditis<sup>295</sup>, and this disorder occurs in patients with rheumatoid arthritis, systemic lupus erythematosus, multiple sclerosis, polymyositis, mixed connective tissue disease, seronegative spondylitis, Sjögren's syndrome, systemic vasculitis, Behçet's syndrome, granulomatosis with polyangiitis, and sarcoidosis, among others.

The clinical presentation varies from an asymptomatic finding to acute pericarditis; cardiac tamponade is less frequent. Cases of transient constrictive pericarditis have also been reported<sup>296</sup>. Progression to chronic constrictive pericarditis is rare. Management of the usual forms is directed at the underlying cause.

An isolated form of autoimmune pericarditis was described after a systematic search for evidence of auto-aggression and was confirmed by lymphocytic predominance or the presence of anti-sarcolemma autoantibodies<sup>297</sup> in the pericardial fluid. The presence of viruses or other infectious agents is excluded (no lgM against cardiotropic viruses in the pericardial fluid, and negative PCR for those same agents) in addition to systemic or neoplastic diseases.

Treatment is the same as for acute pericarditis and pericardial effusion associated with treatment of the underlying disease (table 35).

Intrapericardial administration of triamcinolone at a dose of 300 mg/m<sup>2</sup>/24 hours in 100 ml of normal saline solution proved to be efficacious for the relief of symptoms and prevention of recurrence while avoiding the side effects of systemic corticosteroids<sup>298</sup>.

Table 35 -	Indications	of treatment for	r autoimmune	pericarditis

Recommendation class	Indications	Evidence level	
Class I	NSAIDs for the initial treatment of autoimmune pericarditis	В	
Class I	Colchicine for the treatment of autoimmune pericarditis relapse	В	
Class I	Systemic corticosteroids in low doses for the treatment of refractory cases of autoimmune pericarditis (non- responsive to NSAIDs or colchicine)	В	
Class I	Surgical indication of refractory pericardial effusion due to chylothorax following heart surgery	В	
Class Ila	Possible intrapericardial use of corticosteroids in refractory cases	В	
Class III	Systemic corticosteroids in high doses for the treatment of refractory cases of autoimmune pericarditis		

### 6.7. Chylopericardium and hypothyroidism

Chylopericardium is the pericardial accumulation of the matter drained by the thoracic duct due to a fistula, complications of mediastinal surgery, cardiovascular surgery, chest trauma, mediastinal tumors or congenital anomalies of the thoracic duct<sup>250</sup>.

In such cases, the pericardial fluid has a milky white, opalescent appearance and high triglyceride (5 - 50 g/L), protein (22- 60 g/L) and fat concentrations. Magnetic resonance T1- and T2-weighted images provide data that permit a definitive diagnosis<sup>299</sup>.

However, sometimes it is difficult to distinguish chylopericardium from other causes of pericardial effusion. In such instances, surgical exploration of the pericardium is required to establish a diagnosis.<sup>300</sup> Treatment depends on the cause of chylopericardium and the amount of pericardial fluid. When the cause is chest or heart surgery and there are no signs of cardiac tamponade, treatment might merely consist of an occasional puncture and a medium-chain triglyceridebased diet<sup>301</sup>. Cases refractory to conservative treatment might require a surgical pericardioperitoneal shunt or an alternative ligation of the thoracic duct when its location can be established<sup>302</sup>.

Pericardial effusion is a relatively common occurrence in hypothyroidism and affects 30 to 80% of advanced and 3 to 6% of early cases<sup>303</sup>. Although very rare, cardiac tamponade is a possible complication and might be indicated by an unexpectedly fast heart rate in a patient with hypothyroidism and low QRS voltage<sup>304</sup>.

Treatment of pericardial effusion is easily achieved by the overall treatment of hypothyroidism (table 36).

Table 36 – Indications for	chylopericardium	and hypothyroidism
----------------------------	------------------	--------------------

Recommendation class	Indications	Evidence level
I	Surgery in refractory cases of chylopericardium following heart surgery	В
I	Treatment of pericardial effusion in hypothyroidism with thyroid hormone replacement	В

#### 6.8. Post-myocardial infarction pericarditis

There are two forms of pericarditis manifestation after AMI. One occurs early and is known as pericarditis epistenocardica or peri-infarction pericarditis; the other occurs late and is known as post-infarction pericarditis or Dressler's syndrome. Currently, the incidence of both forms is decreasing<sup>305,306</sup>. Peri-infarction pericarditis is defined by pericardial pain and pericardial friction rub and usually appears two or three days after the establishment of a transmural AMI. The electrocardiographic signs are difficult to identify because they overlap those of AMI. Persistent inverted T waves or the return of T waves to baseline levels might indicate pericarditis. The clinical course is benign and patient prognosis is not affected by this complication.

Post-infarction pericarditis occurs in approximately 5 to 6% of the patients subjected to thrombolysis and usually appears during the second week but can also manifest several months after AMI. It should be suspected in any patient who presents with pleuropericardial chest pain. Pericardial friction rub is not always present. A differential diagnosis between pericarditis and recurrent angina may be difficult; however, close attention to the patient history and serial electrocardiographic assessments can help to elucidate a diagnosis. Most cases have a benign course; however, because this form of pericarditis is associated with large infarctions, the overall long-term mortality rate is higher<sup>307</sup>.

Rare complications include hemopericardium, cardiac tamponade, and constrictive pericarditis. Treatment regimens target pain, which usually responds well to non-steroidal anti-inflammatory drugs. Nevertheless, treatments remain largely empirical due to a relative lack of controlled clinical trials<sup>308,309</sup>. Furthermore, the duration of treatment is not well established. However, despite such shortcomings, we suggest the following regimens: ibuprofen, at doses of 1,600 - 3,200 mg/day for up to two weeks, is the first-line drug because it increases coronary flow and exhibits the lowest incidence of side effects<sup>224,310</sup>; ASA, at doses of 2 to 4 g/day over two to five days, exhibits the same efficacy as ibuprofen In patients with refractory and recurrent symptoms, colchicine, at a dose of 0.5 mg twice per day, is preferable to oral corticosteroids, which should be used only in low doses (prednisone 0.2 -0.5 mg/kg/day)<sup>223,311,312</sup>.

### 6.9. HIV

Pericardial disease is the most frequent clinical manifestation of cardiovascular disease in patients with HIV/AIDS. Pericardial effusion occurs in approximately 20% (range: 10 to 40%) of patients, and 4% has large effusion<sup>313-316</sup>. Two-thirds of the cases are caused by infection or neoplasia; the latter correlates with poorer prognosis<sup>317</sup>.

The clinical manifestations of pericarditis in HIV/AIDS patients are similar to those of pericarditis by other causes. *M. tuberculosis* is frequently found in HIV-infected patients<sup>318-323</sup>; however, negative tuberculin tests do not rule out a diagnosis. Additionally, although pericardial biopsy is more sensitive than pericardial fluid smears and cultures, it might not indicate caseous granuloma positivity. The incidence of CMV-induced pericarditis is also higher in HIV-infected individuals<sup>324,325</sup>.

The treatment of pericarditis in HIV-infected patients is both symptomatic and preventive. When the effusion is symptomatic, recurrent, or chronic and viral infection is confirmed, specific treatment must be instituted<sup>242</sup>.

Cardiac tamponade occurs in 33 to 40% of cases, and immediate drainage is needed. When the pericardial effusion is large and has no established etiology, empirical anti-TB treatment is indicated<sup>326-328</sup>.

### 6.10. Pericarditis following trauma and aortic dissection

### 6.10.1 Posttraumatic pericarditis

Posttraumatic pericarditis occurs after accidental or iatrogenic wounds. The most severe cases progress to

pericardial effusion and tamponade and require emergency surgical treatment. Closed or penetrating chest or heart wounds with myocardial contusions can cause pericarditis. However, this form of pericarditis has little clinical significance and might develop days or months after the heart or chest injury. Inflammation seems to be due to production of antibodies in response to the myocardial injury. Pericarditis after heart surgery is reported to occur in 20% of myocardial revascularization procedures and can appear days to several months after intervention.

latrogenic pericarditis is rare; it occurs in less than 0.2% of percutaneous interventions. The procedures most frequently associated with pericarditis are percutaneous mitral valvuloplasty, transseptal puncture, coronary artery transection following angioplasty, endomyocardial biopsy, implantation of pacemaker electrodes in the right ventricle, and epicardial electrode implantation.

Injury-induced pericarditis also occurs in cases of chest or mediastinal radiation for the treatment of several types of neoplasms, especially Hodgkin disease, non-Hodgkin lymphomas and breast carcinoma. The odds of developing pericarditis are associated with the radiation source, dose, fractionation, duration, volume of exposure and field of application, as well as patient age. Radiation-induced pericarditis can occur during the course of treatment or months to several years afterwards<sup>167,168</sup>.

### 6.10.2. Pericarditis by aortic dissection

Pericardial effusion occurs in 17-45% of patients with aortic dissection and in 48% of autopsies of aortic dissection fatalities<sup>329</sup>. Dissection of the ascending aorta is commonly complicated by a potentially fatal hemopericardium. Diagnosis is usually established by transesophageal echocardiogram, chest tomography, or cardiac and aortic resonance<sup>330</sup>.

Pericardiocentesis is contraindicated due to the risk of increased bleeding and aggravation of the dissection. Patients must be subjected immediately to aortic corrective surgery and pericardial drainage<sup>331</sup>.

### 6.11. Recurrent pericarditis

Recurrent pericarditis usually occurs 18 to 20 months after the initially resolved episode. It appears in approximately 15-32% of cases and manifests in two forms, intermittent (asymptomatic intervals without treatment) and incessant pericarditis (symptoms return every time treatment is discontinued)<sup>168,254</sup>. The mechanisms involved in the development of recurrence are inadequate treatment with non-steroidal anti-inflammatory agents or corticosteroids (dose, duration), inappropriate corticosteroid use that permits viral replication, viral reinfection, and reactivation of autoimmune disease.

Colchicine is the safest and most efficacious therapy for the avoidance of recurrent of pericarditis, particularly when NSAIDs or corticosteroid treatment failed to prevent recurrence<sup>332</sup>.

Corticosteroid treatment is indicated in patients with frequent recurrence or important clinical manifestations. When responses to corticosteroids are inappropriate, azathioprine or cyclosporine may be administered concomitantly<sup>206</sup>. A main determinant of recurrence is rapid corticosteroid withdrawal; withdrawal should be done over a period of at least three months.

Pericardiectomy is indicated in cases with frequent, highly symptomatic, and treatment-refractory recurrence<sup>333-335</sup>.

Table 37 summarizes the indications for the treatment of recurrent pericarditis.

### Table 37 – Indications for the treatment of recurrent pericarditis

Recommendation class	Indications	Evidence level
Class I	Colchicine in 6 months for the treatment of recurrent pericarditis	В
Class Ila	Aspirin or ibuprofen for the treatment of recurrent pericarditis	В
Class Ila	Colchicine for the treatment of post- myocardial infarction pericarditis	В
Class Ilb	Pericardiectomy for the treatment of recurrent pericarditis and for refractory and highly symptomatic cases	В
Class Ilb	Systemic corticosteroids for the treatment of recurrent pericarditis following failure of NSAID and colchicine treatment	С
Class Ilb	Use of other immunosuppressant agents (azathioprine and cyclosporine) for recurrences due to autoimmune or collagen diseases	С

### References

- Carniel E, Sinagra G, Bussani R, Di Lenarda A, Pinamonti B, Lardieri G, et al. Fatal myocarditis: morphologic and clinical features. Ital Heart J. 2004;5(9):702-6.
- Kytö V, Saraste A, Voipio-Pulkki LM, Saukko P. Incidence of fatal myocarditis: a population-based study in Finland. Am J Epidemiol. 2007;165(5):570-4.
- Hahn EA, Hartz VL, Moon TE, O'Connell JB, Herskowitz A, McManus BM, et al. The Myocarditis Treatment Trial: design, methods and patients enrollment. Eur Heart J. 1995;16 (Suppl O):162-7.
- 4. Kühl U, Pauschinger M, Noutsias M, Seeberg B, Bock T, Lassner D, et al. High prevalence of viral genomes and multiple viral infections in the myocardium of adults with "idiopathic" left ventricular dysfunction. Circulation. 2005;111(7):887-93.
- 5. Neuspiel DR, Kuller LH. Sudden and unexpected natural death in childhood and adolescence. JAMA. 1985;254(10):1321-5.
- Rahman JE, Helou EF, Gelzer-Bell R, Thompson RE, Kuo C, Rodriguez ER, et al. Noninvasive diagnosis of biopsy- proven cardiac amyloidosis. J Am Coll Cardiol. 2004;43(3):410-5.
- Frustaci A, Verardo R, Caldarulo M, Acconcia MC, Russo MA, Chimenti C. Myocarditis in hypertrophic cardiomyopathy patients presenting acute clinical deterioration. Eur Heart J. 2007;28(6):733-40.
- 8. JCS Joint Working Group. Guidelines for diagnosis and treatment of myocarditis (JCS 2009): digest version. Circ J. 2011;75(3):734-43.
- Montera MW, Pereira Y, Silva EL, Takiya C, Mesquita ET. Accuracy of non invasive methods to diagnose Chronic Myocarditis in patients with dilated cardiomyophaty. Eur J Heart Fail. 2011; S10: S162–S165.
- 10. Blauwet LA, Cooper LT. Myocarditis. Prog Cardiovasc Dis. 2010;52(4):274-88.
- McAlister HF, Klementowicz PT, Andrews C, Fisher JD, Feld M, Furman S. Lyme carditis: an important cause of reversible heart block. Ann Intern Med. 1989;110(5):339-45.
- Andrade JP, Marin-Neto JA, Paola AA, Vilas-Boas F, Oliveira GM, Bacal F, et al; Sociedade Brasileira de Cardiologia. I Diretriz Latino Americana para o diagnóstico e tratamento da cardiopatia chagásica. Arq Bras Cardiol. 2011;97(2 supl. 3):1-47.
- Kilian JG, Kerr K, Lawrence C, Celermajer DS. Myocarditis and cardiomyopathy associated with clozapine. Lancet. 1999;354(9193):1841-5.
- Stelts S, Taylor MH, Nappi J, Van Bakel AB. Mesalamine associated hypersensitivity myocarditis in ulcerative colitis. Ann Pharmacother. 2008;42(6):904-5.
- Murphy JG, Wright RS, Bruce GK, Baddour LM, Farrell MA, Edwards WD, et al. Eosinophilic-lymphocytic myocarditis after smallpox vaccination. Lancet. 2003;362(9393):1378-80.
- Cassimatis DC, Atwood JE, Engler RM, Linz PE, Grabenstein JD, Vernalis MN. Smallpox vaccination and myopericarditis: a clinical review. J Am Coll Cardiol. 2004;43(9):1503-10.
- 17. Corssmit EP, Trip MD, Durrer JD. Loeffler's endomyocarditis in the idiopathic hypereosinophilic syndrome. Cardiology. 1999;91(4):272-6.
- Nunes H, Freynet O, Naggara N, Soussan M, Weinman P, Diebold B, et al. Cardiac sarcoidosis. Semin Respir Crit Care Med. 2010;31(4):428-41.
- Cooper LT Jr. Giant cell and granulomatous myocarditis. Heart Fail Clin. 2005;1(3):431-7.
- 20. Felker GM, Jaeger CJ, Klodas E, Thiemann DR, Hare JM, Hruban RH, et al. Myocarditis and long-term survival in peripartum cardiomyopathy. Am Heart J. 2000;140(5):785-91.

- 21. Midei MG, DeMent SH, Feldman AM, Hutchins GM, Baughman KL. Peripartum myocarditis and cardiomyopathy. Circulation. 1990;81(3):922-8.
- 22. Kindermann I, Barth C, Mahfoud F, Ukena C, Lenski M, Yilmaz A, et al. Update on myocarditis. J Am Coll Cardiol. 2012;59(9):779-92.
- 23. Kawai C. From myocarditis to cardiomyopathy: mechanisms of inflammation and cell death: learning from the past for the future. Circulation. 1999;99(8):1091-100.
- 24. Yuen S, Smith J, Caruso L, Balan M, Opavsky MA. The coxsackie-adenovirus receptor induces an inflammatory cardiomyopathy independent of viral infection. J Mol Cell Cardiol. 2011;50(5):826-40.
- 25. Oakley CM. Myocarditis, pericarditis and other pericardial diseases. Heart. 2000;84(4):449-54.
- Ammann P, Naegeli B, Schuiki E, Straumann E, Frielingsdorf J, Rickli H, et al. Long-term outcome of acute myocarditis is independent of cardiac enzyme release. Int J Cardiol. 2003;89(2-3):217-22.
- 27. Mason JW. Myocarditis. Adv Intern Med. 1999;44:293-310.
- 28. Andréoletti L, Lévêque N, Boulagnon C, Brasselet C, Fornes P. Viral causes of human myocarditis. Arch Cardiovasc Dis. 2009;102(6-7):559-68.
- 29. Cooper LT Jr. Myocarditis. N Engl J Med. 2009;360(15):1526-38.
- Taliercio CP, Olney BA, Lie JT. Myocarditis related to drug hypersensitivity. Mayo Clin Proc. 1985;60(7):463-8.
- Arness MK, Eckart RE, Love SS, Atwood JE, Wells TS, Engler RJ, et al. Myopericarditis following smallpox vaccination. Am J Epidemiol. 2004;160(7):642-51.
- 32. Spodick DH. Eosinophilic myocarditis. Mayo Clin Proc. 1997;72(10):996.
- Narula N, McNamara DM. Endomyocardial biopsy and natural history of myocarditis. Heart Fail Clin. 2005;1(3):391-406.
- Rosenstein ED, Zucker MJ, Kramer N. Giant cell myocarditis: most fatal of autoimmune diseases. Semin Arthritis Rheum. 2000;30(1):1-16.
- 35. Baughman RP, Lower EE, du Bois RM. Sarcoidosis. Lancet. 2003;361(9363):1111-8.
- Thomas PD, Hunninghake GW. Current concepts of the pathogenesis of sarcoidosis. Am Rev Respir Dis. 1987;135(3):747-60.
- Caforio AL, Calabrese F, Angelini A, Tona F, Vinci A, Bottaro S, et al. A prospective study of biopsy-proven myocarditis: prognostic relevance of clinical and aetiopathogenetic features at diagnosis. Eur Heart J. 2007;28(11):1326-33.
- Montera MW, Karinina A, Lycurgo G, Silva EE, Takya C, Evandro T, et al. Clinical and functional profile of patients with viral miocarditis vs non viral miocarditis. J Card Fail. 2006;12(6 Suppl):S28.
- 39. Magnani JW, Dec GW. Myocarditis: current trends in diagnosis and treatment. Circulation. 2006;113(6):876-90.
- Dec GW Jr, Palacios IF, Fallon JT, Aretz HT, Mills J, Lee DC, et al. Active myocarditis in the spectrum of acute dilated cardiomyopathies: clinical features, histologic correlates, and clinical outcome. N Engl J Med. 1985;312(14):885-90.
- 41. Amabile NF, Fraisse A, Bouvenot J, Chetaille P, Ovaert C. Outcome of acute fulminant myocarditis in children. Heart. 2006;92(9):1269-73.
- Morimoto S, Kato S, Hiramitsu S, Uemura A, Ohtsuki M, Kato Y, et al. Role of myocardial interstitial edema in conduction disturbances in acute myocarditis. Heart Vessels. 2006;21(6):356-60.
- Yazaki Y, Isobe M, Hiramitsu S, Morimoto S, Hiroe M, Omichi C, et al. Comparison of clinical features and prognosis of cardiac sarcoidosis and idiopathic dilated cardiomyopathy. Am J Cardiol. 1998;82(4):537-40.

- Mahfoud F, Gärtner B, Kindermann M, Ukena C, Gadomski K, Klingel K, et al. Virus serology in patients with suspected myocarditis: utility or futility? Eur Heart J. 2011;32(7):897-903.
- Morgera T, Di Lenarda A, Dreas L, Pinamonti B, Humar F, Bussani R, et al. Electrocardiography of myocarditis revisited: clinical and prognostic significance of electrocardiographic changes. Am Heart J. 1992;124(2):455-67.
- Nakashima H, Katayama T, Ishizaki M, Takeno M, Honda Y, Yano K. Q wave and non-Q wave myocarditis with special reference to clinical significance. Jpn Heart J. 1998;39(6):763-74.
- Mangini S, Conceição-Souza GE, Ramires JAF. Pericardites. In: Veronesi R. Tratado de infectologia. 3ª ed. São Paulo: Atheneu; 2005. p. 2067-94.
- Pinamonti B, Alberti E, Cigalotto A, Dreas L, Salvi A, Silvestri F, et al. Echocardiographic findings in myocarditis. Am J Cardiol. 1988;62(4):285-91.
- Escher F, Westermann D, Gaub R, Pronk J, Bock T, Al-Saadi N, et al. Development of diastolic heart failure in a 6-year follow-up study in patients after acute myocarditis. Heart. 2011;97(9):709-14.
- Angelini A, Calzolari V, Calabrese F, Boffa GM, Maddalena F, Chioin R, et al. Myocarditis mimicking acute myocardial infarction: role of endomyocardial biopsy in the differential diagnosis. Heart. 2000;84(3):245-50.
- Mendes LA, Dec GW, Picard MH, Palacios IF, Newell J, Davidoff R. Right ventricular dysfunction: an independent predictor of adverse outcome in patients with myocarditis. Am Heart J. 1994;128(2):301-7.
- Felker GM, Boehmer JP, Hruban RH, Hutchins GM, Kasper EK, Baughman KL, et al. Echocardiographic findings in fulminant and acute myocarditis. J Am Coll Cardiol. 2000;36(1):227-32.
- Friedrich MG, Sechtem U, Schulz-Menger J, Holmvang G, Alakija P, Cooper LT, et al. International Consensus Group on Cardiovascular Magnetic Resonance in Myocarditis. Cardiovascular magnetic resonance in myocarditis: a JACC White Paper. J Am Coll Cardiol. 2009;53(17):1475-87.
- Abdel-Aty H, Boye P, Zagrosek A, Wassmuth R, Kumar A, Messroghli D, et al. Diagnostic performance of cardiovascular magnetic resonance in patients with suspected acute myocarditis: comparison of different approaches. J Am Coll Cardiol. 2005;45(11):1815-22.
- Friedrich MG, Strohm O, Schulz-Menger J, Marciniak H, Luft FC, Dietz R. Contrast media-enhanced magnetic resonance imaging visualizes myocardial changes in the course of viral myocarditis. Circulation. 1998;97(18):1802-9.
- De Cobelli F, Pieroni M, Esposito A, Chimenti C, Belloni E, Mellone R, et al. Delayed gadolinium-enhanced cardiac magnetic resonance in patients with chronic myocarditis presenting with heart failure or recurrent arrhythmias. J Am Coll Cardiol. 2006;47(8):1649-54.
- Mahrholdt H, Goedecke C, Wagner A, Meinhardt G, Athanasiadis A, Vogelsberg H, et al. Cardiovascular magnetic resonance assessment of human myocarditis: a comparison to histology and molecular pathology. Circulation. 2004;109(10):1250-8.
- Mahrholdt H, Wagner A, Deluigi CC, Kispert E, Hager S, Meinhardt G, et al. Presentation, patterns of myocardial damage, and clinical course of viral myocarditis. Circulation. 2006;114(15):1581-90.
- Grün S, Schumm J, Greulich S, Wagner A, Schneider S, Bruder O, et al. Longterm follow-up of biopsy-proven viral myocarditis predictors of mortality and incomplete recovery. J Am Coll Cardiol. 2012;59(18):1604-15.
- Sparrow PJ, Merchant N, Provost YL, Doyle DJ, Nguyen ET, Paul NS. CT and MR imaging findings in patients with acquired heart disease at risk for sudden cardiac death. Radiographics. 2009;29(3):805-23.
- Boussel L, Gamondes D, Staat P, Elicker BM, Revel D, Douek P. Acute chest pain with normal coronary angiogram: Role of contrast-enhanced multidetector computed tomography in the differential diagnosis between myocarditis and myocardial infarction. J Comput Assist Tomogr. 2008;32(2):228-32.

- 62. O'Connell JB, Henkin RE, Robinson JA, Subramanian R, Scanlon PJ, Gunnar RM. Gallium-67 imaging in patients with biopsy-proven myocarditis. Circulation. 1984;70(1):58-62.
- 63. Dec GW. Introduction to clinical myocarditis. In: Cooper LT. (editor). Myocarditis: from bench to bedside. Totowa, NJ: Humana Press; 2003. p. 257-81.
- 64. Margari ZJ, Anastasiou-Nana MI, Terrovitis J, Toumanidis S, Agapitos EV, Lekakis JP, et al. Indium-111 monoclonal antimyosin cardiac scintigraphy in suspected acute myocarditis: evolution and diagnostic impact. Int J Cardiol. 2003;90(2-3):239-45.
- 65. Montera MW, Almeida DR, Peixoto CM, Takiya C, Mesquita CT, Mesquita ET. Correlation between gallium scanning and clinical characteristics, left ventricular systolic function, and immunologic alterations in patients with active lymphocite myocarditis. J Card Fail. 2004;10(4 Suppl):S82.
- 66. Cooper LT, Baughman K, Feldman AM, Frustaci A, Jessup M, Kuhl U, et al. The role of endomyocardial biopsy in the management of cardiovascular disease: a scientific statement from the American Heart Association, the American College of Cardiology, and the European Society of Cardiology Endorsed by the Heart Failure Society of America and the Heart Failure Association of the European Society of Cardiology. Eur Heart J. 2007;28(24):3076-93.
- Cooper LT Jr, Berry GJ, Shabetai R. Idiopathic giant-cell myocarditis: natural history and treatment. Multicenter Giant Cell Myocarditis Study Group Investigators. N Engl J Med. 1997;336(26):1860-6.
- Shields RC, Tazelaar HD, Berry GJ, Cooper LT Jr. The role of right ventricular endomyocardial biopsy for idiopathic giant cell myocarditis. J Card Fail. 2002;8(2):74-8.
- 69. Takada K, Ina Y, Yamamoto M, Satoh T, Morishita M. Prognosis after pacemaker implantation in cardiac sarcoidosis in Japan: clinical evaluation of corticosteroid therapy. Sarcoidosis. 1994;11(2):113-7.
- Wojnicz R, Nowalany-Kozielska E, Wojciechowska C, Glanowska G, Wilczewski P, Niklewski T, et al. Randomized, placebo-controlled study for immunosuppressive treatment of inflammatory dilated cardiomyopathy: two-year follow-up results. Circulation. 2001;104(1):39-45.
- 71. Feldman AM, Lorell BH, Reis SE. Trastuzumab in the treatment of metastatic breast cancer: anticancer therapy versus cardiotoxicity. Circulation. 2000;102(3):272-4.
- Oakes DF, Manolis AS, Estes NA 3<sup>rd</sup>. Limited clinical utility of endomyocardial biopsy in patients presenting with ventricular tachycardia without apparent structural heart disease. Clin Cardiol. 1992;15(1):24-8.
- 73. Sakakibara S, Konno S. Endomyocardial biopsy. Jpn Heart J. 1962;3:537-43.
- Copeland JG, Valdes-Cruz L, Sahn DJ. Endomyocardial biopsy with fluoroscopic and two-dimensional echocardiographic guidance: case report of a patient suspected of having multiple cardiac tumors. Clin Cardiol. 1984;7(8):449-52.
- 75. Rabischoffsky A. Biópsia miocárdica guiada pelo ecocardiograma. Rev Bras Ecocardiogr. 2008;21(2):27-30.
- Mavrogeni SI, Markussis V, Kaklamanis L, Tsiapras D, Paraskevaidis I, Karavolias G, et al. A comparison of magnetic resonance imaging and cardiac biopsy in the evaluation of heart iron overload in patients with beta-thalassemia major. Eur J Haematol. 2005;75(3):241-7.
- 77. Bowles NE, Ni J, Kearney DL, Pauschinger M, Schultheiss HP, McCarthy R, et al. Detection of viruses in myocardial tissues by polymerase chain reaction: evidence of adenovirus as a common cause of myocarditis in children and adults. J Am Coll Cardiol. 2003;42(3):466-72.
- Richardson PJ. Endomyocardial biopsy technique. In: Bolte HD. Myocardial biopsy: diagnostic significance. Berlin: Springer Verlag; 1982.
- Fowles RF, Mason JW. Myocardial biopsy (editorial). Mayo Clinic Proc. 1982;459-62.

- Baughman KL. Diagnosis of myocarditis: death of Dallas criteria. Circulation. 2006;113(4):593-5.
- Maisch B, Herzum M, Hufnagel G, Schönian U. Immunosuppressive and immunomodulatory treatment for myocarditis. Curr Opin Cardiol. 1996;11(3):310-24.
- Meinardi MT, van der Graaf WT, van Veldhuisen DJ, Gietema JA, de Vries EG, Sleijfer DT. Detection of anthracycline-induced cardiotoxicity. Cancer Treat Rev. 1999;25(4):237-47.
- Badorff C, Noutsias M, Kühl U, Schultheiss HP. Cell-mediated cytotoxicity in hearts with dilated cardiomyopathy: correlation with interstitial fibrosis and foci of activated T lymphocytes. J Am Coll Cardiol. 1997;29(2):429-34.
- Noutsias M, Pauschinger M, Schultheiss H, et al. Phenotypic characterization of infiltrates in dilated cardiomyopathy: diagnostic significance of T-lymphocytes and macrophages in inflammatory cardiomyopathy. Med Sci Monit. 2002;8(7):CR478-87.
- Milei J, Bortman G, Fernandez-Alonso G, Grancelli H, Beigelman R. Immunochemical staining of lymphocytes for the reliable diagnosis of myocarditis in endomyocardial biopsies. Cardiology. 1990;77(2):77-85.
- Kuhl U, Noutsias M, Seeberg B. Immunohistological evaluation of myocardial biopsies from patients with dilated cardiomyopathy. J Heart Fail. 1994;9:231-45.
- Kühl U, Noutsias M, Seeberg B, Schannwell M, Welp LB, Schultheiss HP. Chronic inflammation in the myocardium of patients with clinically suspected dilated cardiomyopathy. J Card Fail. 1994;1(1):13-25.
- Kühl U, Noutsias M, Seeberg B, Schultheiss HP. Immunohistological evidence for a chronic intramyocardial inflammatory process in dilated cardiomyopathy. Heart. 1996;75(3):295-300.
- Kuhl U, Toussaint H, Ulrich G, Wagner D, Wolff P, Schultheiss HP. Evaluation of immunohistological data for the diagnosis of myocarditis. In: Schultheiss HP. (editor). New concepts of viral heart disease. Berlin, Heidelberg, New York, Tokyo: Springer-Verlag; 1988. p. 325-36.
- 90. Noutsias M, Seeberg B, Schultheiss HP, Kühl U. Expression of cell adhesion molecules in dilated cardiomyopathy: evidence for endothelial activation in inflammatory cardiomyopathy. Circulation. 1999;99(16):2124-31.
- 91. Kühl U, Seeberg B, Schultheiss HP, Strauer BE. Immunohistological characterization of infiltrating lymphocytes in biopsies of patients with clinically suspected dilated cardiomyopathy. Eur Heart J. 1994;15 Suppl C:62-7.
- Wojnicz R, Nowalany-Kozielska E, Wodniecki J, Szczurek-Katanski K, Nozynski J, Zembala M, et al. Immunohistological diagnosis of myocarditis: potential role of sarcolemmal induction of the MHC and ICAM-1 in the detection of autoimmune mediated myocyte injury. Eur Heart J. 1998;19(10):1564-72.
- 93. Maisch B, Portig I, Ristic A, Hufnagel G, Pankuweit S. Definition of inflammatory cardiomyopathy (myocarditis): on the way to consensus: a status report. Herz. 2000;25(3):200-9.
- 94. Schultz JC, Hilliard AA, Cooper LT Jr, Rihal CS. Diagnosis and treatment of viral myocarditis. Mayo Clin Proc. 2009;84(11):1001-9.
- 95. Costanzo-Nordin MR, Reap EA, O'Connell JB, Robinson JA, Scanlon PJ. A nonsteroid anti-inflammatory drug exacerbates Coxsackie B3 murine myocarditis. J Am Coll Cardiol. 1985;6(5):1078-82.
- Cabinian AE, Kiel RJ, Smith F, Ho KL, Khatib R, Reyes MP. Modification of exercise-aggravated coxsackievirus B3 murine myocarditis by Tlymphocyte suppression in an inbred model. J Lab Clin Med. 1990;115(4):454-62.
- 97. Maron BJ. Sudden death in young athletes. N Engl J Med. 2003;349(11):1064-75.
- Maron BJ, Ackerman MJ, Nishimura RA, Pyeritz RE, Towbin JA, Udelson JE. Task Force 4: HCM and other cardiomyopathies, mitral valve prolapse, myocarditis, and Marfan syndrome. J Am Coll Cardiol. 2005;45(8):1340-5.

- Schultheiss HP, Kühl U, Cooper LT. The management of myocarditis. Eur Heart J. 2011;32(21):2616-25.
- Fohlman J, Ilbäck NG, Friman G, Morein B. Vaccination of Balb/c mice against enteroviral mediated myocarditis. Vaccine. 1990;8(4):381-4.
- Reyes MP, Khatib R, Khatib G, Ho KL, Smith F, Kloner RA. Prolonged captopril therapy in murine viral myocarditis. J Cardiovasc Pharmacol Ther. 1998;3(1):43-50.
- Xiao J, Shimada M, Liu W, Hu D, Matsumori A. Anti-inflammatory effects of eplerenone on viral myocarditis. Eur J Heart Fail. 2009;11(4):349-53.
- 103. Anguita-Sánchez M, Castillo-Domínguez JC, Mesa-Rubio D, Ruiz-Ortiz M, López-Granados A, Suárez de Lezo J. [Should angiotensin-converting enzyme inhibitors be continued over the long term in patients whose left ventricular ejection fraction normalizes after an episode of acute myocarditis?]. Rev Esp Cardiol. 2006;59(11):1199-201.
- Aboukhoudir F, Rekik S, Hirsch JL. Images in cardiovascular medicine. Live echocardiographic visualization of the migration of a voluminous left ventricular thrombus complicating an acute myocarditis. Circulation. 2009;120(2):e8-10.
- Mason JW, O'Connell JB, Herskowitz A, Rose NR, McManus BM, Billingham ME, et al. A clinical trial of immunosuppressive therapy for myocarditis. The Myocarditis Treatment Trial Investigators. N Engl J Med. 1995;333(5):269-75.
- Frustaci A, Russo MA, Chimenti C. Randomized study on the efficacy of immunosuppressive therapy in patients with virus-negative inflammatory cardiomyopathy: the TIMIC study. Eur Heart J. 2009;30(16):1995-2002.
- 107. Frustaci A, Chimenti C, Calabrese F, Pieroni M, Thiene G, Maseri A. Immunosuppressive therapy for active lymphocytic myocarditis virological and immunologic profile of responders versus nonresponders. Circulation. 2003;107(6):857-63.
- Montera MW, Almeida DR, Mesquita ET, Villacorta H, Mesquita CT, Takiya C, et al. Predictors of left ventricular function improvement after immunosuppression therapy in patients with active lymphocytic myocarditis. J Card Fail. 2004;10(4 Suppl):S82.
- Maisch B, Pankuweit S, Koelsch S, Hufnagel G, Funck R, Grimm W, et al. Sequential analysis of immunosuppressive therapy in autoreactive myocarditis: sequential analysis from ESETCID. Circulation. 2007;116:337-8.
- Stess CS, Khoo MS, Lowery CM, Sauer WH. Ventricular tachycardia storm successfully treated with immunosuppression and catheter ablation in a patient with cardiac sarcoidosis. J Cardiovasc Electrophysiol. 2011;22(2):210-3.
- 111. Nunes H, Bouvry D, Soler P, Valeyre D. Sarcoidosis. Orphanet J Rare Dis. 2007;2:46.
- 112. Wijetunga M, Rockson S. Myocarditis in systemic lupus erythematosus. Am J Med. 2002;113(5):419-23.
- 113. Deonarain R, Cerullo D, Fuse K, Liu PP, Fish EN. Protective role for interferonbeta in coxsackievirus B3 infection. Circulation. 2004;110(23):3540-3.
- 114. Schultheiss HP, Piper C, Sowade O, Karason K, Kapp JF, Wegscheider K, et al. The effect of subcutaneous treatment with interferon-Beta-1B over 24 weeks on safety, virus elimination and clinical outcome in patients with chronic viral cardiomyopathy. Circulation. 2008;118(22):2312.
- 115. Maisch B, Haake H, Schlotmann S, Funck R, Richter A, Pankuweit S. Intermediate dose of pentaglobin eradicates effectively inflammation in parvo B19 and adenovirus positive myocarditis. Eur Heart J. 2008;29(Abstract Supplement):438.
- Muller J, Wallukat G, Dandel M, Bieda M, Brandes K, Spiegelsberger S, et al. Immunoglobulin adsorption in patients with idiopathic dilated cardiomyopathy. Circulation. 2000;101(4):385-91.
- Shaw SM, Shah MK, Williams SG, Fildes JE. Immunological mechanisms of pentoxifylline in chronic heart failure. Eur J Heart Fail. 2009;11(2):113-8.

- 118. Sliwa K, Skudicky D, Candy G, Wisenbaugh T, Sareli P. Randomised investigation of effects of pentoxifylline on left-ventricular performance in idiopathic dilated cardiomyopathy. Lancet. 1998;351(9109):1091-3.
- 119. Skudicky D, Sliwa K, Bergemann A, Candy G, Sareli P. Reduction in Fas/APO-1 plasma concentrations correlates with improvement in left ventricular function in patients with idiopathic dilated cardiomyopathy treated with pentoxifylline. Heart. 2000;84(4):438-9.
- 120. Skudicky D, Bergemann A, Sliwa K, Candy G, Sareli P. Beneficial effects of pentoxifylline in patients with idiopathic dilated cardiomyopathy treated with angiotensin-converting enzyme inhibitors and carvedilol: results of a randomized study. Circulation. 2001;103(8):1083-8.
- 121. Sliwa K, Skudicky D, Candy G, Bergemann A, Hopley M, Sareli P. The addition of pentoxifylline to conventional therapy improves outcome in patients with peripartum cardiomyopathy. Eur J Heart Fail. 2002;4(3):305-9.
- 122. Gupta S, Markham DW, Drazner MH, Mammen PP. Fulminant myocarditis. Nat Clin Pract Cardiovasc Med. 2008;5(11):693-706.
- 123. Felker GM, Thompson RE, Hare JM, Hruban RH, Clemetson DE, Howard DL, et al. Underlying causes and long-term survival in patients with initially unexplained cardiomyopathy. N Engl J Med. 2000;342(15):1077-84.
- McCarthy RE 3<sup>rd</sup>, Boehmer JP, Hruban RH, Hutchins GM, Kasper EK, Hare JM, et al. Long-term outcome of fulminant myocarditis as compared with acute (nonfulminant) myocarditis. N Engl J Med. 2000;342(10):690-5.
- 125. Davydow DS, Hough CL. Surviving fulminant myocarditis: is the head the heart of the matter? Crit Care Med. 2011;39(5):1211-3.
- 126. Goland S, Czer LS, Siegel RJ, Tabak S, Jordan S, Luthringer D, et al. Intravenous immunoglobulin treatment for acute fulminant inflammatory cardiomyopathy: series of six patients and review of literature. Can J Cardiol. 2008;24(7):571-4.
- 127. McNamara DM, Rosenblum WD, Janosko KM, Trost MK, Villaneuva FS, Demetris AJ, et al. Intravenous immune globulin in the therapy of myocarditis and acute cardiomyopathy. Circulation. 1997;95(11):2476-8.
- Tanawuttiwat T, Trachtenberg BH, Hershberger RE, Hare JM, Cohen MG. Dual percutaneous mechanical circulatory support as a bridge to recovery in fulminant myocarditis. ASAIO J. 2011;57(5):477-9.
- 129. Sezai A, Hata M, Niino T, Yoda M, Takayama T, Saito S, et al. Mechanical circulatory support for fulminant myocarditis. Surg Today. 2008;38(9):773-7.
- 130. Dec GW. Recognition of the apical ballooning syndrome in the United States. Circulation. 2005;111(4):388-90.
- 131. Bybee KA, Prasad A. Stress-related cardiomyopathy syndromes. Circulation. 2008;118(4):397-409.
- 132. Bocchi EA, Guimarães G, Tarasoutshi F, Spina G, Mangini S, Bacal F. Cardiomyopathy, adult valve disease and heart failure in South America. Heart. 2009;95(3):181-9.
- 133. Higuchi M de L, Gutierrez PS, Aiello VD, Palomino S, Bocchi E, Kalil J, et al. Immunohistochemical characterization of infiltrating cells in human chronic chagasic myocarditis: comparison with myocardial rejection process. Virchows Arch A Pathol Anat Histopathol. 1993;423(3):157-60.
- 134. Melo LM, Souza GE, Valim LR, Moreira LF, Damico EA, Rocha TR, et al. Study of pro-thrombotic and pro-inflammatory factors in Chagas cardiomyopathy. Arq Bras Cardiol. 2010;95(5):655-62.
- Mangini S, Silveira FS, Silva CP, Grativvol PS, Seguro LF, Ferreira SM, et al. Decompensated heart failure in the emergency department of a cardiology hospital. Arq Bras Cardiol. 2008;90(6):400-6.
- 136. Bocchi EA. [Update on indications and results of the surgical treatment of heart failure]. Arq Bras Cardiol. 1994;63(6):523-30.
- 137. Bocchi EA. Exercise training in Chagas' cardiomyopathy: trials are welcome for this neglected heart disease. Eur J Heart Fail. 2010;12(8):782-4.

- Bellotti G, Bocchi EA, de Moraes AV, Higuchi ML, Barbero-Marcial M, Sosa E, et al. In vivo detection of Trypanosoma cruzi antigens in hearts of patients with chronic Chagas' heart disease. Am Heart J. 1996;131(2):301-7. Erratum in: Am Heart J. 1998;135(3):550.
- 139. Higuchi M de L, Kawakami J, Ikegami R, Clementino MB, Kawamoto FM, Reis MM, et al. Do Archaea and bacteria co-infection have a role in the pathogenesis of chronic chagasic cardiopathy? Mem Inst Oswaldo Cruz. 2009;104(Suppl 1):199-207.
- 140. Bocchi EA, Kalil R, Bacal F, de Lourdes Higuchi M, Meneghetti C, Magalhães A, et al. Magnetic resonance imaging in chronic Chagas' disease: correlation with endomyocardial biopsy findings and Gallium-67 cardiac uptake. Echocardiography. 1998;15(3):279-88.
- 141. Vilas-Boas F, Feitosa CS, Soares MB, Pinho-Filho JA, Nascimento T, Barojas MM, et al. Invasive and noninvasive correlations of B-type natriuretic peptide in patients with heart failure due to Chagas cardiomyopathy. Congest Heart Fail. 2008;14(3):121-6.
- 142. Mocelin AO, Issa VS, Bacal F, Guimarães GV, Cunha E, Bocchi EA. The influence of aetiology on inflammatory and neurohumoral activation in patients with severe heart failure: a prospective study comparing Chagas' heart disease and idiopathic dilated cardiomyopathy. Eur J Heart Fail. 2005;7(5):869-73.
- 143. Issa VS, Bocchi EA. Antitrypanosomal agents: treatment or threat? Lancet. 2010;376(9743):768.
- 144. Bocchi EA, Cruz F, Guimarães G, Pinho Moreira LF, Issa VS, Ayub Ferreira SM, et al. Long-term prospective, randomized, controlled study using repetitive education at six-month intervals and monitoring for adherence in heart failure out patients: the REMADHE trial. Circ Heart Fail. 2008;1(2):115-24.
- 145. Issa VS, Amaral AF, Cruz FD, Ferreira SM, Guimarães GV, Chizzola PR, et al. Beta-blocker therapy and mortality of patients with Chagas cardiomyopathy: a subanalysis of the REMADHE prospective trial. Circ Heart Fail. 2010;3(1):82-8.
- 146. Bocchi EA, Bacal F, Guimarães G, Mendroni A, Mocelin A, Filho AE, et al. Granulocyte-colony stimulating factor or granulocyte-colony stimulating factor associated to stem cell intracoronary infusion effects in non ischemic refractory heart failure. Int J Cardiol. 2010;138(1):94-7.
- 147. Bocchi EA, Marcondes-Braga FG, Ayub-Ferreira SM, Rohde LE, Oliveira WA, Almeida DR, et al; Sociedade Brasileira de Cardiologia. III Diretriz Brasileira de Insuficiência Cardíaca Crônica. Arq Bras Cardiol. 2009;93(1 supl 1):1-71.
- 148. Bocchi EA, Vilas-Boas F, Moreira Mda C, Barretto AC, Lage S, Albuquerque D, et al; Investigators of BELIEF Study; Heart Failure Working Group of Brazilian Society of Cardiology. Levosimendan in decompensated heart failure patients: efficacy in a Brazilian cohort. Results of the BELIEF study. Arq Bras Cardiol. 2008;90(3):182-90.
- 149. Bocchi EA, Moreira LF, Bellotti G, Barreto AC, Azul LG, Stolf N, et al. Hemodynamic study during upright isotonic exercise before and six months after dynamic cardiomyoplasty for idiopathic dilated cardiomyopathy or Chagas' disease. Am J Cardiol. 1991;67(2):213-4.
- 150. Moreira LF, Stolf NA, de Lourdes Higuchi M, Bacal F, Bocchi EA, Oliveira SA. Current perspectives of partial left ventriculectomy in the treatment of dilated cardiomyopathy. Eur J Cardiothorac Surg. 2001;19(1):54-60.
- 151. Bocchi EA, Bellotti G, Moreira LF, Bacal F, de Moraes AV, Fiorelli A, et al. Mid-term results of heart transplantation, cardiomyoplasty, and medical treatment of refractory heart failure caused by idiopathic dilated cardiomyopathy. J Heart Lung Transplant. 1996;15(7):736-45.
- Bocchi EA, Bellotti G, Uip D, Kalil J, de Lourdes Higuchi M, Fiorelli A, et al. Long-term follow-up after heart transplantation in Chagas' disease. Transplant Proc. 1993;25(1 Pt 2):1329-30.
- Borghetti-Maio SA, Romano BW, Bocchi EA, Moreira LF, Barreto AC, Stolf NA, et al. Quality of life after cardiomyoplasty. J Heart Lung Transplant. 1994;13(2):271-5.

- 154. Bocchi EA, Fiorelli A; First Guideline Group for Heart Transplantation of the Brazilian Society of Cardiology. The Brazilian experience with heart transplantation: a multicenter report. J Heart Lung Transplant. 2001;20(6):637-45.
- 155. Fiorelli AI, Stolf NA, Honorato R, Bocchi E, Bacal F, Uip D, et al. Later evolution after cardiac transplantation in Chagas' disease. Transplant Proc. 2005;37(6):2793-8.
- 156. Bocchi EA, Vieira ML, Fiorelli A, Hayashida S, Mayzato M, Leirner A, et al. [Hemodynamic and neurohormonal profile during assisted circulation with heterotopic artificial ventricle followed by heart transplantation]. Arq Bras Cardiol. 1994;62(1):23-7.
- 157. Bocchi EA, Higuchi ML, Vieira ML, Stolf N, Bellotti G, Fiorelli A, et al. Higher incidence of malignant neoplasms after heart transplantation for treatment of chronic Chagas' heart disease. J Heart Lung Transplant. 1998;17(4):399-405.
- 158. Bocchi EA, Fiorelli A. The paradox of survival results after heart transplantation for cardiomyopathy caused by Trypanosoma cruzi. First Guidelines Group for Heart Transplantation of the Brazilian Society of Cardiology. Ann Thorac Surg. 2001;71(6):1833-8.
- Campos SV, Strabelli TM, Amato Neto V, Silva CP, Bacal F, Bocchi EA, et al. Risk factors for Chagas' disease reactivation after heart transplantation. J Heart Lung Transplant. 2008;27(6):597-602.
- 160. Bacal F, Silva CP, Bocchi EA, Pires PV, Moreira LF, Issa VS, et al. Mychophenolate mofetil increased chagas disease reactivation in heart transplanted patients: comparison between two different protocols. Am J Transplant. 2005;5(8):2017-21.
- Bocchi EA, Bellotti G, Mocelin AO, Uip D, Bacal F, Higuchi ML, et al. Heart transplantation for chronic Chagas' heart disease. Ann Thorac Surg. 1996;61(6):1727-33.
- Lieberman EB, Hutchins GM, Herskowitz A, Rose NR, Baughman KL. Clinico pathologic description of myocarditis. J Am Coll Cardiol. 1991;18(7):1617-26.
- Hare JM, Baughman KL. Fulminant and acute lymphocytic myocarditis: the prognostic value of clinicopathological classification. Eur Heart J. 2001;22(4):269-70.
- 164. Calabrese F, Rigo E, Milanesi O, Boffa GM, Angelini A, Valente M, et al. Molecular diagnosis of myocarditis and dilated cardiomyopathy in children: clinicopathologic features and prognostic implications. Diagn Mol Pathol. 2002;11(4):212-21.
- 165. Meneghini A, Breda JR, Ferreira C. Pericardite aguda. In Serrano Jr CV, Timerman A, Stefanini E. Tratado de cardiologia SOCESP. 2ª ed. Barueri: Editora Manole; 2009. p. 1961-78.
- Brady WJ, Perron AD, Martin ML, Beagle C, Aufderheide TP. Cause of ST segment abnormality in ED chest pain patients. Am J Emerg Med. 2001;19(1):25-8.
- 167. Trouthton RW, Asher CR, Klein AL. Pericarditis. Lancet. 2004;363(9410):717-27.
- 168. Maisch B, Seferović PM, Ristić AD, Erbel R, Rienmüller R, Adler Y, et al; Task Force on the Diagnosis and Management of Pericardial Diseases of the European Society of Cardiology. Guidelines on the diagnosis and management of pericardial diseases executive summary: The Task force on the diagnosis and management of pericardial diseases of the European Society of Cardiology. Eur Heart J. 2004;25(7):587-610.
- 169. Goyle KK, Walling AD. Diagnosing pericarditis. Am Fam Physician. 2002;66(9):1695-702.
- 170. Libby P, Zipes D, Bonow R. Braunwald's heart disease: a textbook of cardiovascular disease. 8<sup>th</sup> ed. Philadelphia; Elsevier; 2007.
- 171. Trautner BW, Darouiche RO. Tuberculous pericarditis: optimal diagnosis and management. Clin Infect Dis. 2001;33(7):954-61.

- 172. Soler-Soler J, Sagristà-Sauleda J, Permanyer-Miralda G. Relapsing pericarditis. Heart. 2004;90(11):1364-8.
- Permanyer-Miralda G, Sagristà-Sauleda J, Soler-Soler J. Primary acute pericardial disease: a prospective series of 231 consecutive patients. Am J Cardiol. 1985;56(10):623-30.
- 174. Zayas R, Anguita M, Torres F, Gimenez D, Bergillos F, Ruiz M, et al. Incidence of specific etiology and role of methods for specific etiologic diagnosis of primary acute pericarditis. Am J Cardiol. 1995;75(5):378-82.
- 175. Sagristà-Sauleda J, Angel J, Sambola A, Alguersuari J, Permanyer-Miralda G, Soler-Soler J. Low-pressure cardiac tamponade: clinical and hemodynamic profile. Circulation. 2006;114(9):945-52.
- Bonnefoy E, Godon G, Kirkorian G, Fatemi M, Chevalier P, Touboul P. Serum cardiac troponin I and ST-segment elevation in patients with acute pericarditis. Eur Heart J. 2000;21(10):832-6.
- 177. Brandt RR, Filzmaier K, Hanrath P. Circulating cardiac troponin I in acute pericarditis. Am J Cardiol. 2001;87(11):1326-8.
- 178. Cohen R, Cohen-Aubart F, Steg PG. [Acute pericarditis in the modern era: a diagnostic challenge]. Ann Cardiol Angeiol (Paris). 2008;57(1):10-5.
- 179. Imazio M, Brucato A, Maestroni S, Cumetti D, Dominelli A, Natae G, et al. Prevalence of C-reactive protein elevation and time course of normalization in acute pericarditis: implications for the diagnosis, therapy, and prognosis of pericardits. Circulation. 2011;123(10):1092-7.
- Mady C, Fernandes F, Arteaga E, Ramires FJ, Buck Pde C, Salemi VM, et al. Serum NT pro-BNP: relation to systolic and diastolic function in cardiomyopathies and pericardiopathies. Arg Bras Cardiol. 2008;91(1):46-54.
- 181. Fernandes F, Almeida IJ, Ramires FJ, Buck PC, Salemi VM, Ianni BM, et al. [NT pro-BNP levels in pericardial diseases and how they are used as complementary evaluation method of diastolic restriction. Initial experience: 25 cases]. Arq Bras Cardiol. 2006;86(3):175-80.
- 182. Levy PY, Fournier PE, Charrel R, Metras D, Habib G, Raoult D. Molecular analysis of pericardial fluid: a 7-year experience. Eur Heart J. 2006;27(16):1942-6.
- Imazio M, Brucato A, Doria A, Brambilla G, Ghirardello A, Romito A, et al. Antinuclear antibodies in recurrent idiopathic pericarditis: prevalence and clinical significance. Int J Cardiol. 2009;136(3):289-93.
- Surawicz B, Lasseter KC. Electrocardiogram in pericarditis. Am J Cardiol. 1970;26(5):471-4.
- Spodick DH. Diagnostic electrocardiographic sequences in acute pericarditis. Significance of PR segment and PR vector changes. Circulation. 1973;48(3):575-80.
- Baljepally R, Spodick DH. PR-segment deviation as the initial electrocardiographic response in acute pericarditis. Am J Cardiol. 1998;81(12):1505-6.
- Bruce MA, Spodick DH. Atypical electrocardiogram in acute pericarditis: characteristics and prevalence. J Electrocardiol. 1980;13(1):61-6.
- Spodick DH. Arrhythmias during acute pericarditis: a prospective study of 100 consecutive cases. JAMA. 1976;235(1):39-41.
- 189. Jung HO, Seung KB, Madias JE. Electrocardiographic changes resulting from pericardial effusion drainage. Am J Cardiol. 2010;106(3):437-41.
- 190. Bruch C, Schmermund A, Dagres N, Bartel T, Caspari G, Sack S, et al. Changes in QRS voltage in cardiac tamponade and pericardial effusion: reversibility after pericardiocentesis and after anti-inflammatory drug treatment. J Am Coll Cardiol. 2001;38(1):219-26.
- 191. Bashour FA, Cochran PW. The association of electrical alternans with pericardial effusion. Dis Chest. 1963;44:146-53.
- 192. Lange RA, Hillis LD. Clinical practice: acute pericarditis. N Engl J Med. 2004;351(21):2195-202.

- Ginzton LE, Laks MM. The differential diagnosis of acute pericarditis from the normal variant: new electrocardiographic criteria. Circulation. 1982;65(5):1004-9.
- 194. Dalton JC, Pearson RJ Jr, White PD. Constrictive pericarditis: a review and long-term follow-up of 78 cases. Ann Intern Med. 1956;45(3):445-58.
- Khandaker MH, Espinosa RE, Nishimura RA, Sinak LJ, Hayes SN, Melduni RM, et al. Pericardial disease: diagnosis and management. Mayo Clin Proc. 2010;85(6):572-93.
- Eisenberg MJ, Dunn MM, Kanth N, Gamsu G, Schiller NB. Diagnostic value of chest radiography for pericardial effusion. J Am Coll Cardiol. 1993;22(2):588-93.
- Ling LH, Oh JK, Breen JF, Schaff HV, Danielson GK, Mahoney DW, et al. Calcific constrictive pericarditis: is it still with us? Ann Intern Med. 2000;132(6):444-50.
- 198. Little WC, Freeman GL. Pericardial disease. Circulation. 2006;113(12):1622-32.
- Nagueh SF, Appleton CP, Gillebert TC, Marino PN, Oh JK, Smiseth OA, et al. Recommendations for the evaluation of left ventricular diastolic function by echocardiography. J Am Soc Echocardiogr. 2009;22(2):107-33.
- Wang ZJ, Reddy GP, Gotway MB, Yeh BM, Hetts SW, Higgins CB. CT and MR imaging of pericardial disease. Radiographics. 2003;23 Spec No:S167-80.
- 201. Goldstein JA. Cardiac tamponade, constrictive pericarditis, and restrictive cardiomyopathy. Curr Probl Cardiol. 2004;29(9):503-67.
- 202. Talreja DR, Edwards WD, Danielson GK, Schaff HV, Tajik AJ, Tazelaar HD, et al. Constrictive pericarditis in 26 patients with histologically normal pericardial thickness. Circulation. 2003;108(15):1852-7.
- Oh KY, Shimizu M, Edwards WD, Tazelaar HD, Danielson GK. Surgical pathology of the parietal pericardium: a study of 344 cases (1993-1999). Cardiovasc Pathol. 2001;10(4):157-68.
- 204. Dakik HA, Hourani M, Bazarbachi A. Scintigraphic imaging of pericarditis. Clin Cardiol. 2009;32(11):E89.
- James OG, Christensen JD, Wong TZ, Borges-Neto S, Koweek LM. Utility of FDG PET/CT in inflammatory cardiovascular disease. Radiographics. 2011;31(5):1271-86.
- Khandaker MH, Espinosa RE, Nishimura RA, Sinak LJ, Hayes SN, Melduni RM, et al. Pericardial disease: diagnosis and management. Mayo Clin Proc. 2010;85(6):572-93.
- Spodick DH. Pericardial diseases. In: Braunwald E, Zippes DP, Libby P. (editors). Heart disease. 6<sup>th</sup> ed. Philadelphia, London, Toronto, Montreal Sydney, Tokyo: W.B. Saunders; 2001. p. 1823-76.
- Sagristà-Sauleda J, Angel J, Permanyer-Miralda G, Soler-Soler J. Longterm follow-up of idiopathic chronic pericardial effusion. N Engl J Med. 1999;341(27):2054-9.
- Fernandes F, Ianni BM, Arteaga E, Benvenutti L, Mady C. [Value of pericardial biopsy in the etiologic diagnosis of pericardial diseases]. Arq Bras Cardiol. 1998;70(6):393-5.
- 210. Labovitz AJ, Noble VE, Bierig M, Goldstein SA, Jones R, Kort S, et al. Focused cardiac ultrasound in the emergent setting: a consensus statement of the American Society of Echocardiography and American College of Emergency Physicians. J Am Soc Echocardiogr. 2010;23(12):1225-30.
- Sagristà-Sauleda J, Angel J, Sánchez A, Permanyer-Miralda G, Soler-Soler J. Effusive-constrictive pericarditis. N Engl J Med. 2004;350(5):469-75.
- 212. Pêgo-Fernandes PM, Mariani AW, Fernandes F, Ianni BM, Stolf NG, Jatene FB. The role of videopericardioscopy in evaluating indeterminate pericardial effusions. Heart Surg Forum. 2008;11(1):E62-5.
- Maisch B, Ristic AD, Rupp H, Spodick DH. Pericardial access using the PerDUCER and flexible percutaneous pericardioscopy. Am J Cardiol. 2001;88(11):1323-6.

- Seferovic PM, Ristic AD, Maksimovic R, Tatic V, Ostojic M, Kanjuh V. Diagnostic value of pericardial biopsy: improvement with extensive sampling enabled by pericardioscopy. Circulation. 2003;107(7):978-83.
- 215. Maisch B, Pankuweit S, Brilla C, Funck RC, Simon BC, Grimm W, et al. Intrapericardial treatment of inflammatory and neoplastic pericarditis guided by pericardioscopy and epicardial biopsy – results from a pilot study. Clin Cardiol.1999;22(1 Suppl 1):117-22.
- 216. Maisch B, Ristic AD, Pankuweit S, Neubauer A, Moll R. Neoplastic pericardial effusion: efficacy and safety of intrapericardial treatment with cisplatin. Eur Heart J. 2002;23(20):1625-31.
- 217. Levy R, Najioullah F, Thouvenot D, Bosshard S, Aymard M, Lina B. Evaluation and comparison of PCR and hybridization methods for rapid detection of cytomegalovirus in clinical samples. J Virol Methods. 1996;62(2):103-11.
- 218. Satoh T, Kojima M, Ohshima K. Demonstration of the Epstein-Barr genome by the polymerase chain reaction and in situ hybridisation in a patient with viral pericarditis. Br Heart J. 1993;69(6):563-4.
- 219. Andreoletti L, Hober D, Belaich S, Lobert PE, Dewilde A, Wattre P. Rapid detection of enterovirus in clinical specimens using PCR and microwell capture hybridization assay. J Virol Methods. 1996;62(1):1-10.
- Maisch B, Bethge C, Drude L, Hufnagel G, Herzum M, Schonian U. Pericardioscopy and epicardial biopsy: new diagnostic tools in pericardial and perimyocardial diseases. Eur Heart J. 1994;15 Suppl C:68-73.
- 221. Maisch B, Ristic AD, Pankuweit S. Intrapericardial treatment of autoreactive pericardial effusion with triamcinolone: the way to avoid side effects of systemic corticosteroid therapy. Eur Heart J. 2002;23(19):1503-8.
- 222. Adler Y, Finkelstein Y, Guindo J, Rodriguez de la Serna A, Shoenfeld Y, Bayes-Genis A, et al. Colchicine treatment for recurrent pericarditis: a decade of experience. Circulation. 1998;97(21):2183-5.
- 223. Imazio M, Demichelis B, Parrini I, Giuggia M, Cecchi E, Gaschino G, et al. Day-hospital treatment of acute pericarditis: a management program for outpatient therapy. J Am Coll Cardiol. 2004;43(6):1042-6.
- 224. Spodick DH. Acute pericarditis: current concepts and practice. JAMA. 2003;289(9):1150-3.
- 225. Schifferdecker B, Spodick DH. Nonsteroidal anti-inflammatory drugs in the treatment of pericarditis. Cardiol Rev. 2003;11(4):211-7.
- Jugdutt BI, Basualdo CA. Myocardial infarct expansion during indomethacin or ibuprofen therapy for symptomatic post infarction pericarditis: influence of other pharmacologic agents during early remodelling. Can J Cardiol. 1989;5(4):211-21.
- 227. Shabetai R. Recurrent pericarditis: recent advances and remaining questions. Circulation. 2005;112(13):1921-3.
- 228. Adler Y, Zandman-Goddard G, Ravid M, Avidan B, Zemer D, Ehrenfeld M, et al. Usefulness of colchicine in preventing recurrences of pericarditis. Am J Cardiol. 1994;73(12):916-7.
- 229. Imazio M, Bobbio M, Cecchi E, Demarie D, Demichelis B, Pomari F, et al. Colchicine in addition to conventional therapy for acute pericarditis: results of the COlchicine for acute PEricarditis (COPE) trial. Circulation. 2005;112(13):2012-6.
- Imazio M, Bobbio M, Cecchi E, Demarie D, Pomari F, Moratti M, et al. Colchicine as first choice therapy for recurrent pericarditis: results of the CORE (COlchicine for REcurrent pericarditis) trial. Arch Intern Med. 2005;165(17):1987-91.
- Brucato A, Brambilla, Adler Y, Spodick DH, Canesi B. Therapy for recurrent acute pericarditis: a rheumatological solution? Clin Exp Rheumatol. 2006;24(1):45-50.
- Imazio M, Brucato A, Adler Y, Brambilla G, Artom G, Cecchi E, et al. Prognosis of idiopathic recurrent pericarditis as determined from previously published reports. Am J Cardiol. 2007;100(6):1026-8.

- 233. Lange U, Schumann C, Schmidt KL. Current aspects of colchicine therapy- classical indications and new therapeutic uses. Eur J Med Res. 2001;6(4):150-60.
- 234. Wilbur K, Makowsky M. Colchicine myotoxicity: case reports and literature review. Pharmacotherapy. 2004;24(12):1784-92.
- 235. Terkeltaub RA. Colchicine update: 2008. Semin Arthritis Rheum. 2009;38(6):411-9.
- 236. Artom G, Koren-Morag N, Spodick DH, Brucato A, Guindo J, Bayes-de-Luna A, et al. Pretreatment with corticosteroids attenuates the efficacy of colchicine in preventing recurrent pericarditis: a multicentre all-case analysis. Eur Heart J. 2005;26(7):723-7.
- 237. Spodick DH. Intrapericardial treatment of persistent autoreactive pericarditis/myopericarditis and pericardial effusion. Eur Heart J. 2002;23(19):1481-2.
- 238. Asplen CH, Levine HD. Azathioprine therapy of steroidresponsive pericarditis. Am Heart J. 1970;80(1):109-11.
- 239. Imazio M, Brucato A, Cumetti D, Brambilla G, Demichelis B, Ferro S, et al. Corticosteroids for recurrent pericarditis high versus low doses: a nonrandomized observation. Circulation. 2008;118(6):667-71.
- 240. Peterlana D, Puccetti A, Simeoni S, Tinazzi E, Corrocher R, Lunardi C. Efficacy of intravenous immunoglobulin in chronic idiopathic pericarditis: report of four cases. Clin Rheumatol. 2005;24(1):18-21.
- 241. Maisch B, Ristic AD, Seferovic PM. New directions in diagnosis and treatment of pericardial disease: a project of the Taskforce on Pericardial Disease of the World Heart Federation. Herz. 2000;25(8):769-80.
- 242. Uramoto H, Hanagiri T. Video-assisted thoracoscopic pericardiectomy for malignant pericardial effusion. Anticancer Res. 2010;30(11):4691-4.
- 243. Traylor JJ, Chan K, Wong I, Roxas JN, Chandraratna PA. Large pleural effusions producing signs of cardiac tamponade resolved by thoracentesis. Am J Cardiol. 2002;89(1):106-8.
- 244. Tirilomis T, Univerdoben S, von der Emde J. Pericardiectomy for chronic constrictive pericarditis: risks and outcome. Eur J Cardiothorac Surg. 1994;8(9):487-92.
- 245. Kuroda H, Sakaguchi M, Takano T, Tsunemoto H, Shinohara M, Fukaya Y, et al. Intraoperative monitoring of pressure-volume loops of the left ventricle in pericardiectomy for constrictive pericarditis. J Thorac Cardiovasc Surg. 1996;112(1):198-9.
- 246. McCaughan BC, Schaff HV, Piehler JM, Danielson GK, Orszulak TA, Puga FJ, et al. Early and late results of pericardiectomy for constrictive pericarditis. J Thorac Cardiovasc Surg. 1985;89(3):340-50.
- 247. Seifert FC, Miller DC, Oesterle SN, Oyer PE, Stinson EB, Shumway NE. Surgical treatment of constrictive pericarditis: analysis of outcome and diagnostic error. Circulation. 1985;72(3 Pt 2):II264-73.
- 248. Ni Y, von Segesser LK, Turina M. Futility of pericardiectomy for postirradiation constrictive pericarditis? Ann Thorac Surg. 1990;149(3):445-8.
- 249. Bertog SC, Thambidorai SK, Parakh K, Schoenhagen P, Ozduran V, Houghtaling PL, et al. Constrictive pericarditis: etiology and cause-specific survival after pericardiectomy. J Am Coll Cardiol. 2004;43(8):1445-52.
- 250. Sagristà-Sauleda J, Mercé AS, Soler-Soler J. Diagnosis and management of pericardial effusion. World J Cardiol. 2011;3(5):135-43.
- 251. Rostand SG, Brunzell JD, Cannon RO 3<sup>rd</sup>, Victor RG. Cardiovascular complications in renal failure. J Am Soc Nephrol. 1991;2(6):1053-62.
- 252. Jiamsripong P, Mookadam F, Oh JK, Khandheria BK. Spectrum of pericardial disease: part II. Expert Rev Cardiovasc Ther. 2009;7(9):1159-69.
- 253. Alpert MA, Ravenscraft MD. Pericardial involvement in end-stage renal disease. Am J Med Sci. 2003;325(4):228-36.

- Kleynberg RL, Kleynberg VM, Kleynberg LM, Farahmandian D. Chronic constrictive pericarditis in association with end-stage renal disease. Int J Nephrol. 2011;2011:469602.
- Connors JP, Kleiger RE, Shaw RC, Voiles JD, Clark RE, Harter H, et al. The indications for pericardiectomy in the uremic pericardial effusion. Surgery. 1976;80(6):689-94.
- Markel G, Imazio M, Brucato A, Adler Y. Colchicine for the prevention of recurrent pericarditis. Isr Med Assoc J. 2008;10(1):69-72.
- Lindsay J Jr, Crawley IS, Calloway GM Jr. Chronic constrictive pericarditis following uremic hemopericardium . Am Heart J. 1970;79(3):390-5.
- Banerjee A, Davenport A. Changing patterns of pericardial disease in patients with end-stage renal disease. Hemodial Int. 2006;10(3):249-55.
- 259. Prince SE, Cunha BA. Postpericardiotomy syndrome. Heart Lung. 1997;26(2):165-8.
- 260. Khan AH. The postcardiac injury syndromes. Clin Cardiol. 1992;15(2):67-72.
- Imazio M, Brucato A, Markel G, Cemin R, Trinchero R, Spodick DH, et al. Meta-analysis of randomized trials focusing on prevention of the postpericardiotomy syndrome. Am J Cardiol. 2011;108(4):575-9.
- 262. Ashikhmina EA, Schaff HV, Sinak LJ, Li Z, Dearani JA, Suri RM, et al. Pericardial effusion after cardiac surgery: risk factors, patient profiles, and contemporary management. Ann Thorac Surg. 2010;89(1):112-8.
- 263. Imazio M, Trinchero R, Brucato A, Rovere ME, Gandino A, Cemin R, et al. COlchicine for the Prevention of the Post-pericardiotomy Syndrome (COPPS): a multicentre, randomized, double-blind, placebo-controlled trial. Eur Heart J. 2010;31(22):2749-54.
- 264. Cocco G, Chu DC, Pandolfi S. Colchicine in clinical medicine: a guide for internists. Eur J Intern Med. 2010;21(6):503-8.
- Maisch B, Ristic A, Pankuweit S. Evaluation and management of pericardial effusion in patients with neoplastic disease. Prog Cardiovasc Dis. 2010;53(2):157-63.
- Balghith M, Taylor DA, Jugdutt BI. Cardiac tamponade as the first clinical manifestation of metastatic adenocarcinoma of the lung. Can J Cardiol. 2000;16(7):925-7.
- 267. Lestuzzi C. Neoplastic pericardial disease: old and current strategies for diagnosis and management. World J Cardiol. 2010;2(9):270-9.
- 268. Kunitoh H, Tamura T, Shibata T, Imai M, Nishiwaki Y, Nishio M, et al; JCOG Lung Cancer Study Group, Tokyo, Japan. A randomised trial of intrapericardial bleomycin for malignant pericardial effusion with lung cancer (JCOG9811). Br J Cancer. 2009;100(3):464-9.
- 269. Kim SH, Kwak MH, Park S, Kim HJ, Lee HS, Kim MS, et al. Clinical characteristics of malignant pericardial effusion associated with recurrence and survival. Cancer Res Treat. 2010;42(4):210-6.
- 270. Ewer MS, Ewer SM. Cardiotoxicity of anticancer treatments: what the cardiologist needs to know. Nat Rev Cardiol. 2010;7(10):564-75.
- 271. Fowler NO. Tuberculous pericarditis. JAMA. 1991;266(1):99-103.
- 272. Sagristà-Sauleda J, Permanyer-Miralda G, Soler-Soler J. Tuberculous pericarditis: ten year experience with a prospective protocol for diagnosis and treatment. J Am Coll Cardiol. 1988;11(4):724-8.
- 273. Ortbals DW, Avioli LV. Tuberculous pericarditis. Arch Intern Med. 1979;139(2):231-4.
- Long R, Younes M, Patton N, Hershfield E. Tuberculous pericarditis: longterm outcome in patients who received medical therapy alone. Am Heart J. 1989;117(5):1133-9.
- 275. Fowler NO, Manitsas GT. Infectious pericarditis. Prog Cardiovasc Dis. 1973;16(3):323-36.

- Porte HL, Janecki-Delebecq TJ, Finzi L, Métois DG, Millaire A, Wurtz AJ. Pericardioscopy for primary management of pericardial effusion in cancer patients. Eur J Cardiothorac Surg. 1999;16(3):287-91.
- 277. Ewer K, Deeks J, Alvarez L, Bryant G, Waller S, Andersen P, et al. Comparison of T-cell-based assay with tuberculin skin test for diagnosis of Mycobacterium tuberculosis infection in a school tuberculosis outbreak. Lancet. 2003;361(9364):1168-73.
- 278. Reuter H, Burgess L, van Vuuren W, Doubell A. Diagnosing tuberculous pericarditis. QJM. 2006;99(12):827-39.
- 279. Lee JH, Lee CW, Lee SG, Yang HS, Hong MK, Kim JJ, et al. Comparison of polymerase chain reaction with adenosine deaminase activity in pericardial fluid for the diagnosis of tuberculous pericarditis. Am J Med. 2002;113(6):519-21.
- Piersimoni C, Scarparo C. Relevance of commercial amplification methods for direct detection of Mycobacterium tuberculosis complex in clinical samples. J Clin Microbiol. 2003;41(12):5355-65.
- Nugue O, Millaire A, Porte H, de Groote P, Guimier P, Wurtz A, et al. Pericardioscopy in the etiologic diagnosis of pericardial effusion in 141 consecutive patients. Circulation. 1996;94(7):1635-41.
- 282. Koh KK, Kim EJ, Cho CH, Choi MJ, Cho SK, Kim SS, et al. Adenosine deaminase and carcinoembryonic antigen in pericardial effusion diagnosis, especially in suspected tuberculous pericarditis. Circulation. 1994;89(6):2728-35.
- Strang JI, Kakaza HH, Gibson DG, Allen BW, Mitchison DA, Evans DJ, et al. Controlled clinical trial of complete open surgical drainage and of prednisolone in treatment of tuberculous pericardial effusion in Transkei. Lancet. 1988;2(8614):759-64.
- Dwivedi SK, Rastogi P, Saran RK, Narain VS, Puri VK, Hasan M. Antitubercular treatment does not prevent constriction in chronic pericardial effusion of undetermined etiology: a randomized trial. Indian Heart J. 1997;49(4):411-4.
- Alzeer AH, FitzGerald JM. Corticosteroids and tuberculosis: risks and use as adjunct therapy. Tuber Lung Dis. 1993;74(1):6-11.
- Mayosi BM, Ntsekhe M, Volmink JA, Commerford PJ. Interventions for treating tuberculous pericarditis. Cochrane Database Syst Rev. 2002;(4):CD000526.
- 287. Strang JI. Rapid resolution of tuberculous pericardial effusions with high dose prednisone and anti-tuberculous drugs. J Infect. 1994;28(3):251-4.
- 288. Blumberg HM, Burman WJ, Chaisson RE, Daley CL, Etkind SC, Friedman LN, et al. American Thoracic Society, Centers for Disease Control and Prevention and the Infectious Diseases Society. American Thoracic Society/Centers for Disease Control and Prevention/Infectious Diseases Society of America: treatment of tuberculosis. Am J Respir Crit Care Med. 2003;167(4):603-62.
- Parikh SV, Memon N, Echols M, Shah J, McGuire DK, Keeley EC. Purulent pericarditis: report of 2 cases and review of the literature. Medicine (Baltimore). 2009;88(1):52-65.
- Skiest DJ, Steiner D, Werner M, Garner JG. Anaerobic pericarditis: case report and review. Clin Infect Dis. 1994;19(3):435-40.
- Majid AA, Omar A. Diagnosis and management of purulent pericarditis: experience with pericardiectomy. J Thorac Cardiovasc Surg. 1991;102(3):413-7.
- Imazio M, Mayosi BM, Brucato A, Markel G, Trinchero R, Spodick DH, et al. Triage and management of pericardial effusion. J Cardiovasc Med (Hagerstown). 2010;11(12):928-35.
- Imazio M, Brucato A, Mayosi BM, Derosa FG, Lestuzzi C, Macor A, et al. Medical therapy of pericardial diseases: part I: idiopathic and infectious pericarditis. J Cardiovasc Med (Hagerstown). 2010;11(10):712-22.

- 294. Tomkowski WZ, Gralec R, Kuca P, Burakowski J, Orłowski T, Kurzyna M. Effectiveness of intrapericardial administration of streptokinase in purulent pericarditis. Herz. 2004;29(8):802-5.
- 295. Augustin P, Desmard M, Mordant P, Lasocki S, Maury JM, Heming N, et al. Clinical review: intrapericardial fibrinolysis in management of purulent pericarditis. Crit Care. 2011;15(2):220.
- 296. Rose NR. Recurrent pericarditis: an autoimmune disease? Heart. 2010;96(10):734-5.
- 297. Haley JH, Tajik AJ, Danielson GK, Schaff HV, Mulvagh SL, Oh JK. Transient constrictive pericarditis: causes and natural history. J Am Coll Cardiol. 2004;43(2):271-5.
- 298. Caforio AL, Brucato A, Doria A, Brambilla G, Angelini A, Ghirardello A, et al. Anti-heart and anti-intercalated disk autoantibodies: evidence for autoimmunity in idiopathic recurrent acute pericarditis. Heart. 2010;96(10):779-84.
- Maisch B, Ristic AD, Seferovic PM, Spodick DH. Intrapericardial treatment of autoreactive myocarditis with triamcinolon: successful administration in patients with minimal pericardial effusion. Herz. 2000;25(8):781-6.
- Frank H, Clobits S. Magnetic resonance imaging evaluation of myocardial and pericardial disease. J Magn Reson Imaging. 1999;10(5):617-26.
- 301. Weyne A, Lampaert A, Clement D. Chyle: a masquerading etiology of pericardial effusion. Int J Cardiol. 1987;14(1):106-9.
- Gabriel Martínez J, Marco E, Marín F, Ibáñez A, Quiles JA, Cabezas A, et al. [Chylopericardium after acute pericarditis]. Rev Esp Cardiol. 1996;49(3):226-8.
- 303. Scholten C, Staudacher M, Girsch W, Wolf G, Grimm M, Binder T, et al. A novel therapeutic strategy for the management of idiopathic chylopericardium and chylothorax. Surgery. 1998;123(3):369-70.
- Kabadi UM, Kumar SP. Pericardial effusion in primary hypothyroidism. Am Heart J. 1990;120(6 Pt 1):1393-5.
- Lee KO, Choo MH. Low voltage electrocardiogram with tachycardia in hypothyroidism--a warning sign of cardiac tamponade. Ann Acad Med Singapore. 1993;22(6):945-7.
- Gregoratos G. Pericardial involvement in acute myocardial infarction. Cardiol Clin. 1990;8(4):601-8.
- 307. Shahar A, Hod H, Barabash GM, Kaplinsky E, Motro M. Disappearance of a syndrome: Dressler's syndrome in the era of thrombolysis. Cardiology. 1994;85(3-4):255-8.
- Indik JH, Alpert JS. Post-myocardial infarction pericarditis. Curr Treat Options Cardiovasc Med. 2000;2(4):351-6.
- Berman J, Haffajee CI, Alpert JS. Therapy of symptomatic pericarditis after myocardial infarction: retrospective and prospective studies of aspirin, indomethacin, prednisone, and spontaneous resolution. Am Heart J. 1981;101(6):750-3.
- Imazio M, Brucato A, Trinchero R, Spodick D, Adler Y. Individualized therapy for pericarditis. Expert Rev Cardiovasc Ther. 2009;7(8):965-75.
- Boden WE, Sadaniantz A. Ventricular septal rupture during ibuprofen therapy for pericarditis after acute myocardial infarction. Am J Cardiol. 1988;55(13 Pt 1):1631-2.
- 312. Eppert A. Towards evidence-based emergency medicine: best BETs from the Manchester Royal Infirmary. BET 3: colchicine as an adjunct to nonsteroidal anti-inflammatory drugs for the treatment of acute pericarditis. Emerg Med J. 2011;28(3):244-5.
- 313. Lotrionte M, Biondi-Zoccai G, Imazio M, Castagno D, Moretti C, Abbate A, et al. International collaborative systematic review of controlled clinical trials on pharmacologic treatments for acute pericarditis and its recurrences. Am Heart J. 2010;160(4):662-70.

- Corallo S, Mutinelli MR, Moroni M, Lazzarin A, Celano V, Repossini A, et al. Echocardiography detects myocardial damage in AIDS: prospective study in 102 patients. Eur Heart J. 1988;9(8):887-92.
- 315. Himelman RB, Chung WS, Chernoff DN, Schiller NB, Hollander H. Cardiac manifestations of human immunodeficiency virus infection: a two-dimensional echocardiographic study. J Am Coll Cardiol. 1989;13(5):1030-6.
- 316. De Castro S, Migliau G, Silvestri A, D'Amati G, Giannantoni P, Cartoni D, et al. Heart involvement in AIDS: a prospective study during various stages of the disease. Eur Heart J. 1992;13(11):1452-9.
- Heidenreich PA, Eisenberg MJ, Kee LL, Somelofski CA, Hollander H, Schiller NB, et al. Pericardial effusion in AIDS: incidence and survival. Circulation. 1995;92(11):3229-34.
- 318. Estok L, Wallach F. Cardiac tamponade in a patient with AIDS: a review of pericardial disease in patients with HIV infection. Mt Sinai J Med. 1998;65(1):33-9.
- Maher D, Harries AD. Tuberculous pericardial effusion: a prospective clinical study in a low-resource setting--Blantyre, Malawi. Int J Tuberc Lung Dis. 1997;1(4):358-64.
- 320. Dronda F, Suzacq C. [Pericardial tuberculosis complicated with heart tamponade as presentation form of acquired immunodeficiency syndrome]. Rev Clin Esp. 1997;197(7):502-6.
- Nogueira G, Macedo AJ, Paixão A, Nunes MA, Ferreira M, Bernardino L, et al. [Cardiovascular morbidity in children with human immunodeficiency virus infection]. Acta Med Port. 1998;11(12):1051-7.
- 322. Sá I, Môço R, Cabral S, Reis AH, Pereira LS, Torres S, et al. Constrictive pericarditis of tuberculous etiology in the HIV-positive patient: case report and review of the literature. Rev Port Cardiol. 2006;25(11):1029-38.
- Sudano I, Spieker LE, Noll G, Corti R, Weber R, Lüscher TF. Cardiovascular disease in HIV infection. Am Heart J. 2006;151(6):1147-55.
- 324. Ntsekhe M, Mayosi BM. Cardiac manifestations of HIV infection: an African perspective. Nat Clin Pract Cardiovasc Med. 2009;6(2):120-7.

- 325. Campbell PT, Li JS, Wall TC, O'Connor CM, Van Trigt P, Kenney RT, et al. Cytomegalovirus pericarditis: a case series and review of the literature. Am J Med Sci. 1995;309(4):229-34.
- 326. Acierno LJ. Cardiac complications in acquired immunodeficiency syndrome (AIDS): a review. J Am Coll Cardiol. 1989;13(5):1144-54.
- 327. Small PM, Schecter GF, Goodman PC, Sande MA, Chaisson RE, Hopewell PC. Treatment of tuberculosis in patients with advanced human immunodeficiency virus infection. N Engl J Med. 1991;324(5):289-94.
- 328. Sunderam G, McDonald RJ, Maniatis T, Oleske J, Kapila R, Reichman LB. Tuberculosis as a manifestation of the acquired immunodeficiency syndrome (AIDS). JAMA. 1986;256(3):362-6.
- 329. Syed FF, Mayosi BM. A modern approach to tuberculous pericarditis. Prog Cardiovasc Dis. 2007;50(3):218-36.
- Nienaber CA, von Kodolitsch Y, Nicolas V, Siglow V, Piepho A, Brockhoff C, et al. The diagnosis of thoracic aortic dissection by noninvasive imaging procedures. N Engl J Med. 1993;328(1):1-9.
- Erbel R, Alfonso F, Boileau C, Dirsch O, Eber B, Haverich A, et al. Diagnosis and management of aortic dissection. Eur Heart J. 2001;22(18):1642-81.
- Mellwig KP, Vogt J, Schmidt HK, Gleichmann U, Minami K, Körfer R. [Acute aortic dissection (Stanford A) with pericardial tamponade – extension of the dissection after emergency pericardial puncture]. Z Kardiol. 1998;87(6):482-6.
- 333. Imazio M, Brucato A, Cemin R, Ferrua S, Belli R, Maestroni S, et al; CORP (COlchicine for Recurrent Pericarditis) Investigators. Colchicine for recurrent pericarditis (CORP): a randomized trial. Ann Intern Med. 2011;155(7):409-14.
- Miller JI, Mansour KA, Hatcher CR Jr. Pericardiectomy: current indications, concepts, and results in a university center. Ann Thorac Surg. 1982;34(1):40-5.
- Hatcher CR Jr, Logue RB, Logan WD Jr, Symbas PN, Mansour KA, Abbott OA. Pericardiectomy for recurrent pericarditis. J Thorac Cardiovasc Surg. 1971;62(3):371-8.