

# **Coronary Artery Fistula: Association between Pathway Patterns, Clinical Features and Congenital Heart Disease**

Daniel L. Cobo,<sup>1</sup> Fernando Batigalia,<sup>1</sup> Ulisses A. Croti,<sup>1</sup> Adilia M.P. Sciarra,<sup>1</sup> Marcos H.D. Foss,<sup>1</sup> Rafaela G.F. Cobo<sup>2</sup> Faculdade de Medicina de São Jose do Rio Preto,<sup>1</sup> São José do Rio Preto, SP - Brazil Hospital da Criança e Maternidade de São José do Rio Preto,<sup>2</sup> São José do Rio Preto, SP - Brazil

# Abstract

**Background:** Coronary artery fistula (CAF) is a direct connection of one or more coronary arteries to cardiac chambers or a large vessel; it may be associated with congenital heart disease.

**Objective:** To establish CAF pathway patterns from echocardiographic data and to correlate them with clinical aspects and congenital heart disease.

Methods: A total of 7.183 medical records of children under the age of five years with cardiac disease submitted to color Doppler echocardiography and Spearman's Correlation test were used to associate signs and symptoms and cardiopathy to CAF with a significance level of 5%.

**Results:** Twenty six children (0.0036%) presented CAF: from the right coronary artery (RCA) to the right ventricle (RV) 26.92%, from the left coronary artery (LCA) to the RV 23.08%, from the anterior interventricular branch (AIVB) to RV 23.08%, RCA to right atrium (RA) 11.54%, LCA for pulmonary trunk (PT) 7.69% or AIVB for PT 7.69%. In 57.69% of the patients, there was a positively correlated symptomatology to CAF with p=0.445 related to dyspnea or cyanosis (53.84%); in 96.15%, congenital heart disease associated with CAF, mainly interventricular communication (IVC) or interatrial communication (IAC) in 34.62% positively correlated to CAF with p=0.295. CAF pathway was represented in three dimensions by software modeling, texturing and animation Cinema 4D R19.

**Conclusion:** CAF is an uncommon anatomical entity that presents a clinical picture compatible with dyspnea and cyanosis, and this is associated with congenital heart disease, mainly with IVC or IAC. According to echocardiographic analyzes, fistulas in RCA, LCA, or AIVB represent about one-third of the patients, with a priority pathway for right heart chambers.

Keywords: Coronary Artery Disease; Arterio-Arterial Fistula, Congenital Heart Diseases; Anatomy; Dyspnea; Cyanosis; Echocardiography/methods; Imaging Three-Dimensional/methods.

## Introduction

Coronary artery fistula (CAF) is a direct connection of one or more coronary arteries to cardiac chambers or a large vessel. It is one of the most common coronary artery (CA) anomalies, although, it is considered rare in general population.<sup>1,2</sup> It is present in 0.002% of the population, and it represents 0.4% of all cardiac malformations.<sup>3,4</sup>

Doppler echocardiogram has been indicated for the evaluation of congenital heart defects due to its diagnostic versatility, availability, cost-effectiveness and the amount of morphofunctional information of the heart.<sup>5</sup>

Faculdade de Medicina de São José do Rio Preto - Av. Brigadeiro Faria Lima, 5416. Postal Code 15090-000, Vila São Pedro, São José do Rio Preto, SP – Brazil E-mail: daniellcobo@gmail.com

Manuscrip received August 27, 2019, revised manuscript June 08, 2020, accepted August 05, 2020

DOI: https://doi.org/10.36660/abc.20190578

Due to the rarity of CAF and the potential contribution of its topographic characterization, the present study aims at determining CAF pathway patterns from echocardiographic data as well as to correlate them with clinical aspects and congenital heart disease.<sup>6,7</sup>

## Method

After ethical approval, 7,183 electronic medical records of pediatric patients with or without congenital heart disease from the Cardiology and Pediatric Cardiovascular Surgery Service of Hospital de Base (HB) and the Children Hospital and Maternity Hospital (CHMH) of São José do Rio Preto – SP – Brazil were considered. Two-dimensional color echocardiographic examinations (Philips Healthcare® HD 11 and HD 15 model) were performed according to the guidelines of the American Society of Echocardiography.<sup>8</sup> Children with congenital heart defects without CAF, and children over five years of age due to congenital heart defect under care during initial months up to the first years of life were excluded from the study. The sample size used in the study was defined by convenience.

Mailing Address: Daniel L. Cobo •

#### **Statistical Analysis**

The statistical analyzes were obtained using the SPSS Statistics software version 23.09 and the Excel tool (version 2.016). Variables considered in the study are categorical and comprised signs and symptoms such as: asymptomatic, low O<sub>2</sub> saturation, cyanosis of the extremities, labial or generalized, hyperthermia and dyspnea; cardiopathy associated with: Pulmonary Atresia, Coarctation of the Aorta, IAC or IVC, Atrioventricular Septal Defect, Pulmonary Valve Stenosis, Persistence Ductus Arteriosus, Tetralogy of Fallot or no associated heart disease, and CAF topography from the description of echocardiographic reports for three-dimensional reconstruction by modeling, texturing and animation software Cinema 4D R19.10 The normality of the data was verified using the Shapiro-Wilk test, which showed nonparametric data. Afterwards, the Spearman's Correlation test was applied to associate congenital heart disease and signs and symptoms to the CAF, which observed p value < 0.05.9

## Results

In the present study, a descriptive analysis was presented (Table 1), and for categorical variables, inferential crossover was analyzed (Tables 2 and 3). Spearman's correlation test was used, and for each crossing a single p value was presented. From the 7,183 medical records considered, CAF was detected in 26 cases (0.0036%). Table 1 shows categorical variables of pathways for CAF detected according to the echocardiogram, and shows that fistulas in the right coronary artery (RCA), left coronary artery (LCA) or in the anterior interventricular branch (AIVB) represent about one third of the patients, with priority pathway for the right heart chambers.

Table 2 correlated categorical variables, signs and symptoms (asymptomatic, low  $O_2$  saturation, cyanosis of the extremities, labial or generalized, hyperthermia and dyspnea) with types of CAF (RCA, RV, RA, LCA, PT and AIVB) and shows that in patients with CAF asymptomatology is present in 26.92% of the patients and symptomatology in 57.69%, expressed by dyspnea (26.92%), cyanosis (26.92%) and hyperthermia (3.86%). Low oxygen saturation detected by pulse oximeter; in 15.38% of the patients. From these data, the Spearman Correlation Test was performed, which observed p value = 0.445 and it is understood that there is no statistical evidence of dependence between the variables analyzed.

Table 3 shows that CAF and associated congenital heart disease in 96.15% of the cases; mainly with interventricular communication (IVC) or interatrial communication (IAC) in 34.62% of the cases, tetralogy of Fallot (23.08%) and coarctation of aorta (11.53%). The categorical variables Associated Heart Disease (Pulmonary Atresia, Coarctation of the Aorta, IAC or IVC, Atrioventricular Septal Defect, Pulmonary Valve Stenosis, no associated heart disease, Persistence Ductus Arteriosus, Tetralogy of Fallot) were correlated with the types of CAF (RCA, RV, RA, LCA, PT and AIVB) and from these data, the Spearman Correlation Test was performed, which observed p value = 0.295 and it is understood that there is no statistical evidence of dependence between the variables analyzed.

The Figure 1 shows the pathway patterns found for CAF and their respective percentages.<sup>10</sup>

#### Discussion

In this study, CAF prevalence was observed in 0.0036% of the cases. Although the real frequency of coronary artery anomalies in the general population could be unknown or extremely rare.<sup>11</sup> Estimated prevalence ranges from 0.002%<sup>12</sup> to 0.1% to 1 or from 1% to 2%<sup>13,14</sup> and represents 14% of all coronary artery anomalies.<sup>15</sup>

Asymptomatology was present in almost a third of the patients; signs and symptoms were represented by dyspnea, cyanosis and hyperthermia in 57.69% of the patients (Table 2). Although the lack of symptoms could be even more prevalent, angina due to the phenomenon of "coronary steal" (decreased cardiac output), endocarditis, acute myocardial infarction or heart failure could be present.<sup>14,16</sup> Children with CAF are often asymptomatic, therefore, it is estimated that about 80% of patients under 20 years of age are asymptomatic.<sup>17</sup>

Most of the children (96.15%) of the study had another congenital heart disease associated with CAF, mainly IVC or IAC in one third of the patients (Table 3). However, CAF as an isolated manifestation could be present in 55% to 80% of the cases, and it was associated with congenital heart disease (Tetralogy of Fallot, persistence of the ductus arterious, IVC or IAC) in 20% to 45%,<sup>17</sup> or coronary artery disease in up to 35% of the occurrences.<sup>18</sup> In addition, CAF has frequently congenital etiology, but could be secondary to injury, infection, iatrogenic or Kawasaki disease.<sup>12</sup>

According to echocardiographic analyzes, the results have stood out that fistulas in RCA, LCA or AIVB represent about one third of the patients, with priority pathway for right cardiac chambers (Table 1). Manoly et al. reported that CAF is more prevalent in RCA (52% of the cases evaluated), with drainage to the right side of the heart in more than 90% of the cases, which has been corroborated by other authors.<sup>16</sup>

Two-dimensional color Echocardiography has been recommended to evaluate CAF, although angiography,<sup>1,16</sup>

Table 1 – Categorical variables of coronary artery fistula
pathways detected by echocardiogram

Type of fistula	N	%
RCA for RV	7	26.92
RCA for RA	3	11.54
LCA for PT	2	7.69
LCA for RV	6	23.08
AIVB for PT	2	7.69
AIVB for RV	6	23.08
Total	26	100

AIVB: anterior interventricular branch, LCA: left coronary artery, N: absolute value, PT: pulmonary trunk, RA: right atrium, RCA: right coronary artery, RV: right ventricle.

# **Original Article**

		Types of coronary artery fistula															
Signs and symptoms	RCA/RV		RCA/RA		LCA/PT		LCA/RV		AIVB/PT		AIVB/RV		– TOTAL				
	N	%	Ν	%	Ν	%	Ν	%	Ν	%	Ν	%	N	%			
Asymptomatic	0	0	2	66.67	1	50	2	33.33	0	0	2	33.33	7	26.92			
Low O <sub>2</sub> saturation	2	28.57	0	0	0	0	2	33.33	0	0	0	0	4	15.38			
Extremities, labial, or generalized cyanosis	3	42.86	0	0	0	0	0	0	1	50	3	50	7	26.92			
Hyperthermia	0	0	0	0	0	0	0	0	0	0	1	16.67	1	3.86			
Dyspnea	2	28.57	1	33.33	1	50	2	33.33	1	50	0	0	7	26.92			
Total	7	100	3	100	2	100	6	100	2	100	6	100	26	100			
Value (p)													0.445				

#### . . . ...... • ~ . .. . .. . . C. A. I

AIVB: anterior interventricular branch, LCA: left coronary artery, N: absolute value, PT: pulmonary trunk, RA: right atrium, RCA: right coronary artery, RV: right ventricle.

#### Table 3 - Correlation of categorical variables of associated heart disease with types of CAF

					Туре	s of coron	ary art	ery fistula					-	
Associated heart disease	RCA/RV RCA/F		RCA/RA	LCA/PT		LCA/RV		AIVB/PT		AIVB/RV		– TOTAL		
	N	%	Ν	%	Ν	%	Ν	%	Ν	%	Ν	%	N	%
Pulmonary atresia	1	14.29	0	0	0	0	0	0	0	0	0	0	1	3.85
Coarctation of the aorta	0	0	0	0	1	50	0	0	1	50	1	16.67	3	11.53
IAC or IVC	2	28.57	2	66.67	0	0	2	33.33	0	0	3	50	9	34.62
Atrioventricular septal defect	0	0	0	0	0	0	0	0	0	0	1	16.67	1	3.85
Pulmonary valve stenosis	1	14.29	0	0	0	0	0	0	0	0	1	16.67	2	7.69
No associated heart disease	0	0	1	33.33	1	50	1	16.67	0	0	0	0	3	11.53
Persistent ductus arteriosus	0	0	0	0	0	0	0	0	1	50	0	0	1	3.85
Tetralogy of Fallot	3	42.86	0	0	0	0	3	50	0	0	0	0	6	23.08
Total	7	100	3	100	2	100	6	100	2	100	6	100	26	100
Value (p)														).295

AIVB: anterior interventricular branch; IAC: interatrial communication; IVC: interventricular communication; LCA: left coronary artery; N: absolute value; PT: pulmonary trunk; RA: right atrium; RCA: right coronary artery; RV: right ventricle.

transthoracic echocardiogram or computerized angiotomography present effective results.<sup>2,19</sup> A possible limitation of this study refers to a further higher CAF prevalence of RCA to RA, resulting from iatrogenic form after a surgical procedure to correct Tetralogy of Fallot.20,21

Because of the low prevalence of CAF, reduced amount of related scientific publications on the subject are available. The contribution of the present study points out to the relatively high sample size (26 records) for a rare cardiac anomaly.<sup>1,4</sup> Even though echocardiographic analyzes on electronic records present two-dimensional representation; the three-dimensional analysis performed in this study could be more effective.<sup>22</sup> Efforts to improve CAF imaging, preferably in three dimensions, can improve clinical treatment, surgical planning or intraoperative intervention.<sup>23</sup>

# **Conclusions**

CAF is an unusual anatomical entity that presents a clinical picture compatible with dyspnea and cyanosis, and it is associated with congenital heart disease, mainly with IVC or IAC. According to echocardiographic analyzes, fistulas in RCA, LCA, or AIVB are present in about one-third of the patients, with a priority pathway to right heart chambers.

## Acknowledgements

I thank my advisor Fernando Batigália for the excellent conduct of this work. Thanks also to Ulisses A. Croti for authorizing the study in the Pediatric Cardiovascular Surgery sector of the Children and Maternity Hospital and Adília M. P.

# **Original Article**

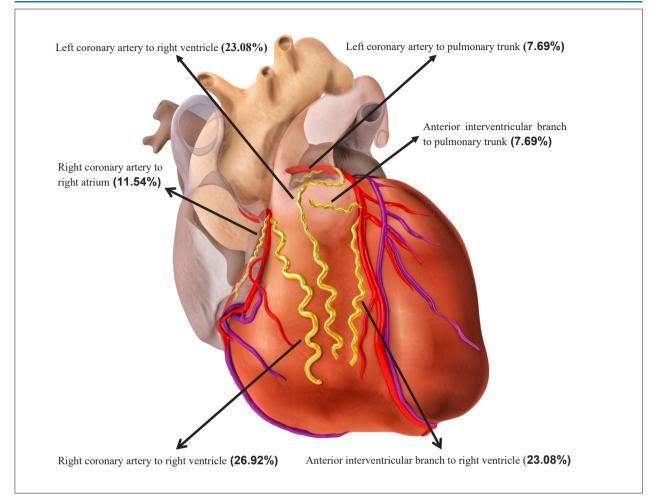

Figure 1 – Topographic representation of coronary artery fistula pathways and their respective percentages.

Sciarra, Marcos H.D. Foss and Rafaela G.F. Cobo for assistance in the correction and translation of the manuscript.

# **Author Contributions**

Conception and design of the research and Analysis and interpretation of the data: Cobo DL, Batigalia F, Croti UA; Acquisition of data: Cobo DL, Batigalia F, Croti UA, Cobo RGF; Statistical analysis: Cobo DL, Batigalia F; Obtaining financing: Cobo DL; Writing of the manuscript and Critical revision of the manuscript for intellectual content: Cobo DL, Batigalia F, Croti UA, Sciarra AMP, Foss MHD, Cobo RGF.

### Potential Conflict of Interest

No potential conflict of interest relevant to this article was reported.

#### Sources of Funding

There were no external funding sources for this study.

#### **Study Association**

This study is not associated with any thesis or dissertation work.

This article is part of the thesis of master submitted by Daniel L. Cobo, from Faculdade de Medicina de São José do Rio Preto-FAMERP-SP.

#### Ethics approval and consent to participate

This study was approved by the Ethics Committee of the Faculdade de Medicina de São José do Rio Preto-FAMERP-SP under the protocol number 81217417.7.0000.54. All the procedures in this study were in accordance with the 1975 Helsinki Declaration, updated in 2013.

# **Original Article**

# References

- Challoumas D, Pericleous A, Dimitrakaki IA, Danelatos C, Dimitrakakis G. Coronary Arteriovenous Fistulae: A Review. Int J Angiol. 2014 Mar;23(1):1-10.
- Lee DY, Park SH, Bae MH, Lee JH, Yang DG, Park HS, et al. Multiple Fistula Emptying into the Left Ventricle Through the Entire Left Ventricular Wall. J Cardiovasc Ultrasound. 2012 Jun;20(2):108-11.
- Loukas M, Germain AS, Gabriel A, John A, Tubbs RS, Spicer D. Coronary Artery Fistula: A Review. Cardiovasc Pathol. May-Jun 2015;24(3):141-8.
- Xie M, Li L, Cheng TO, Sun Z, Wang X, Lv Q. et al. Coronary Artery Fistula: Comparison of Diagnostic Accuracy by Echocardiography versus Coronary Arteriography and Surgery in 63 Patients Studied between 2002 and 2012 in a Single Medical Center in China. Int J Cardiol. 2014 Sep 20;176(2):470-7.
- Almeida I, Caetano F, Trigo J, Mota P, Marques AL. Transthoracic Echocardiography in the Diagnosis of Coronary Fistula. Rev Port Cardiol. 2014 Oct;33(10):655-6.
- 6. Delgado A, Moreira D, Rodrigues B, Correia E, Gama P, Cabral C. et al. Hypertrophic cardiomyopathy associated with left ventricular noncompaction cardiomyopathy and coronary fistulae: A case report. One genotype, three phenotypes?. Rev Port Cardiol. 2013 Nov;32(11):919-24.
- Manoly I, Mahadevan VS, Hoschtitzky JA. Hybrid Approach to Closure of an Acquired Coronary-Cameral Fistula. Ann Thorac Surg. 2014 Sep;98(3):e59-61.
- Lang RM, Badano LP, Mor-avi V, Afilalo J, Armstrong A, Ernande L, et al. Recommendations for Cardiac Chamber Quantification by Echocardiography in Adults: An Update from the American Society of Echocardiography and the European Association of Cardiovascular Imaging. Guidelines and Standards. J Am Soc Echocardiogr. 2015 Jan;28(1):1-39.e14.
- 9. Marôco J. Análise Estatística com o SPSS Statistics. 7 ed. Portugal: Pêro Pinheiro – Portugal: Gráfica Manoel Barbosa & Filhos; 2018. p. 657-780.
- Maxon a Nemetschek Company. Cinema 4D R19, versão 2018. [Cited in 2018 Jul 28]. Available from: <a href="https://www.maxon.net/en-gb/products/cinema-4d/">https://www.maxon.net/en-gb/products/cinema-4d/</a> overview>
- Haddad J, Novaes G, Schimidt A, Oliveira M, Figueiredo G, Marin Neto JA. Rare form of coronary fistula draining into the right ventricular apex. Rev Bras Cardiol. 2016; 24(1-4): 44-6.
- Valera FJ, Doñate L, Hernández CE, Schuler M, Bel A, Montero JA. Surgical treatment of circumflex artery aneurysm with fistula to the coronary sinus and aortic regurgitation. Cir Cardiov. 2014; 21(1):60-2.

- Domínguez-Massa C, Bel-Mínguez AM, Pérez-Guillén M, Valera-Martínez FJ, Hornero-Sos F. Coronary fistula from circumflex artery to superior caval vein. Cir. Cardiov. 2018; 25(3):170-2.
- Ospina-Galeano AM, Navas-Gutiérrez SE, Ospina-Galeano DC, Bautista H, Velandia-Carrillo C. Anomalous Origin of the Right Coronary Artery With an Interarterial Course. Rev Colomb. Cardiol. 2017; 24(2):128.
- Buccheri D, Chirco PR, Geraci S, Caramanno G, Cortese B. Coronary Artery Fistulae: Anatomy, Diagnosis and Management Strategies. Heart Lung Circ. 2018; 27(8):940-51.
- Van Caenegem M, Vandekerckhove H. Coronary pulmonary fistula: A case series. Int J Case Rep Imag. 2016; 7(5):292-5.
- Buccheri D, Luparelli M, Chirco PR, Piraino D, Andolina G, Assennato P. A call to action for an underestimated entity: Our algorithm for diagnosis and management of coronary artery fistula. Int J Cardiol. 2016 Oct 15; 221:1081-3.
- Contreras-Gutiérrez VH, Téllez-Ramírez RA. Coronary arterio-venous fistula associated acute coronary syndrome: A case-report and review of literature. Rev Med Hosp Gen Méx. 2017;80(1):51-5.
- Kline AD, Gupta D, Mastin ST, Chadran A. Coronary Cardiac Fistula: Evaluation by Cardiac CTA for Management. World J Pediatr Congenit Heart Surg. 2015 Jul;6(3):484-5.
- Leardini P, Piotto VR, Silva MS, Tjeng R. Coronary Fistula. Perspectivas Médicas: Red. de Revistas Científicas de América Latina y el Caribe, España y Portugal. 2006; 17:26-8.
- Mulinari LA, Navarro, FB, Pimentel GK, Miyazaki SM, Binotto CN, Pelissari EC. et al. The use and midium-term evaluation of decellularized allograft cusp in the surgical treatment of the tetralogy of Fallot. Rev Bras Cir Cardiovas. 2008; 23(2):197-203.
- Joshi JK, Beache GM, Slaughter MS, Sobieski MA, Schneider W, Stoddard MF. Coronary Artery Fistula: 64-Slice Computed Tomographic Delineation and Correlation with Multiplane Transesophageal Echocardiography and Surgical Findings. Echocardiography. 2012; 29(3):69-71.
- 23. Attili A, Hensley AK, Jones FD, Grabham J, Dissesa TG. Echocardiography and Coronary CT Angiography Imaging of Variations in Coronary Anatomy and Coronary Abnormalities in Athletic Children: Detection of Coronary Abnormalities that Create a Risk for Sudden Death. Echocardiography. 2013; 30(2): 225-33.